



## Table of Contents

Policy Title	Policy Number	Last Reviewed
<a href="#">Breast Thermography</a>	<a href="#">451</a>	06/20/24
<a href="#">Breast Tomosynthesis</a>	<a href="#">415</a>	06/20/24
<a href="#">Functional Magnetic Resonance Imaging</a>	<a href="#">628</a>	10/17/24
<a href="#">Magnetic Encephalography (MEG)/Magnetic Source Imaging (MSI)</a>	<a href="#">279</a>	04/19/24
<a href="#">Magnetic Resonance-Guided Focused Ultrasound for Essential Tremor</a>	<a href="#">560</a>	12/13/24
<a href="#">Magnetic Resonance (MR) Neurography</a>	<a href="#">491</a>	06/20/24
<a href="#">MRI of the Breast for Screening and Diagnostic Purposes</a>	<a href="#">267</a>	06/20/24
<a href="#">MR Guided Focused Ultrasound (MRgFUS) Ablation of Uterine Fibroids</a>	<a href="#">280</a>	08/19/24
<a href="#">PET Scans in the Evaluation of Alzheimer's Disease and Other Dementias</a>	<a href="#">264</a>	04/07/25
<a href="#">Total Body MRI for Li-Fraumeni Syndrome</a>	<a href="#">563</a>	10/17/24
<a href="#">Total Body MRI for the Staging and Diagnosis of Multiple Myeloma</a>	<a href="#">427</a>	04/03/24
<a href="#">Transcranial Doppler Ultrasound</a>	<a href="#">181</a>	06/06/24
<a href="#">Upright/Weight-Bearing, Dynamic Kinetic MRI</a>	<a href="#">312</a>	04/03/24



## BREAST THERMOGRAPHY

Policy # 451

Implementation Date: 8/9/10

Review Dates: 9/15/11, 7/18/13, 8/28/14, 8/20/15, 8/25/16, 8/17/17, 7/20/18, 6/10/19, 6/18/20, 6/17/21, 5/19/22, 6/1/23, 6/20/24

Revision Dates:

**Disclaimer:**

1. Policies are subject to change without notice.
2. Policies outline coverage determinations for Select Health Commercial, Select Health Advantage (Medicare/CMS), and Select Health Community Care (Medicaid/CHIP) plans. Refer to the "Policy" section for more information.

### Description

After skin cancer, breast cancer is the most common cancer diagnosed in women in the United States. Though breast cancer rates have fallen in recent years, for many women, breast cancer is a feared disease. Public support for breast cancer awareness and research funding has helped improve the diagnosis and treatment of breast cancer. It is thought this has led to improved breast cancer survival rates and a decline in the number of deaths due to earlier identification of less advanced disease.

In an effort to detect cancer early, prior to clinical presentation at a time when a cure of the disease is most likely, a variety of imaging modalities are currently employed. These include analog or digital mammography, breast ultrasound, breast MRI, and nuclear medicine. Mammography remains the mainstay of screening for breast cancer. Mammography may detect cancer one-and-a-half to four years before a cancer becomes clinically evident. Ultrasonography is commonly used for diagnostic follow-up of an abnormality seen on screening digital mammography, to clarify features of a potential lesion. Causes for an incomplete evaluation include technical factors such as suboptimal images due to either improper positioning or motion; or a questionable lesion not fully evaluated on the standard screening views; or unavailability of prior mammograms to confirm stability of a possible focal or diffuse abnormality. The role of magnetic resonance imaging (MRI) for breast cancer screening is emerging; currently MRI screening in combination with mammography is targeted to high-risk patients.

Thermography is an alternative diagnostic modality proposed by some as an alternative to mammography due to the lack of x-ray exposure and need for breast compression. It measures and maps the heat on the surface of the breast using a special heat-sensing camera. It is based on the idea that the temperature rises in areas with increased blood flow and metabolism, which could be a sign of a tumor.

Infrared rays are found in the electromagnetic spectrum within the wavelengths of 0.75  $\mu\text{m}$ –1 mm. Human skin emits infrared radiation mainly, in the 2–20  $\mu\text{m}$  wavelength range. As precancerous and malignant tissue types recruit existing and create new blood vessels to supply the tumor with nutrition, the temperature in that area increases. Digital infrared thermal imaging (DITI) is a means to detect the increased emission of heat from breast cancer cells.

### COMMERCIAL PLAN POLICY AND CHIP (CHILDREN'S HEALTH INSURANCE PROGRAM)

**Select Health does NOT cover breast thermography** as current evidence fails to demonstrate adequate sensitivity of breast thermography when used as a screening modality. Use of breast thermography meets the plan's definition of experimental/investigational.

### Breast Thermography, continued

#### SELECT HEALTH MEDICARE

Coverage is determined by the Centers for Medicare and Medicaid Services (CMS); if a coverage determination has not been adopted by CMS, and InterQual criteria are not available, the Select Health Commercial policy applies. For the most up-to-date Medicare policies and coverage, please visit their search website <http://www.cms.gov/medicare-coverage-database/overview-and-quick-search.aspx?from2=search1.asp&> or [the manual website](#)

#### SELECT HEALTH COMMUNITY CARE (MEDICAID)

Coverage is determined by the State of Utah Medicaid program; if Utah State Medicaid has no published coverage position and InterQual criteria are not available, the Select Health Commercial criteria will apply. For the most up-to-date Medicaid policies and coverage, please visit their website <http://health.utah.gov/medicaid/manuals/directory.php> or the [Utah Medicaid code Look-Up tool](#)

#### Summary of Medical Information

A technology assessment performed in May 2010 identified the issue of breast thermography vs. mammography as a screening tool for breast cancer as not being new. The issue was explored and seemingly answered in the 1970s and 1980s with a determination that mammography was the superior methodology. This is seemingly supported by the volume of studies related to each modality. Numerous papers on the use of mammography have been published in the last 5 years while only 3 peer-reviewed papers were found for DITI of breast cancer fitting our search criteria. Proponents of the technology advocate DITIs use for its lack of ionizing radiation, compression, and future risk of radiation-induced breast cancer. Arora et al. found DITI to have 97% sensitivity, 44% specificity, and 82% negative predictive value. This contrasts with Ng et al., who found an accuracy of 81%, 100% sensitivity, and 71% specificity in identifying breast cancer but is congruent with Li et al. who indicated 96% sensitivity and 52% specificity. One concern in the Ng paper is the extensive use of statistical modeling (i.e., artificial neural networks, regression and receiver operating characteristics, linear regression, and radial basis function network) to achieve data outcomes. The paper concludes that even with statistically significant outcomes, thermography should be adjunctive to mammography. In neither the 3 papers cited, nor the Adelaide Health Technology Assessment, is DITI advised as a replacement for mammography but only to be used in conjunction with ultrasound and mammography.

In summary, updated evidence does not support thermography as the preferred screening tool for breast cancer. Despite DITI's comparable sensitivity to mammography, this technology seems to lack specificity (10%–40% lower than mammography) particularly in detecting early breast cancer to warrant coverage, especially, given the alternative technologies available.

#### Billing/Coding Information

***Not covered: Investigational/Experimental/Unproven for this condition***

#### CPT CODES

**93740** Temperature gradient studies

#### HCPCS CODES

No specific codes identified

#### Key References

1. Adelaide Health Technology Assessment. (2009) New and emerging technologies for breast cancer detection: Australia and New Zealand Horizon Scanning Network.
2. Amalu, WC. (2002). A Review of Breast Thermography.
3. American Cancer Society. (2010). Mammograms and Other Breast Imaging Procedures. What is a mammogram? Date Accessed: May 3, 2010.
4. Arora, N, Martins, D, Ruggerio, D, et al. (2008). Effectiveness of a noninvasive digital infrared thermal imaging system in the detection of breast cancer. *Am J Surg*, 196.4: 523-6.

### Breast Thermography, continued

5. Beasley, JM, Coronado, GD, Livaudais, J, et al. (2010). Alcohol and risk of breast cancer in Mexican women. *Cancer Causes Control*.
6. Benzon Larsen, S, Vogel, U, Christensen, J, et al. (2010). Interaction between ADH1C Arg(272)Gln and alcohol intake in relation to breast cancer risk suggests that ethanol is the causal factor in alcohol related breast cancer. *Cancer Lett*.
7. Clinic, M. (2010). Breast Cancer. Definition.
8. Diakides, NAB, J.D. (2008). Medical infrared imaging. 2006. Taylor & Francis Group.
9. Ferrini, R, Mannino, E, Ramsdell, E, et al. (1996). Screening mammography for breast cancer: American College of Preventive Medicine practice policy statement. *Am J Prev Med*, 12.5: 340-1.
10. Nasui, B, Popa, M, Curseu, D, et al. (2009). [Alcohol intake in relationship with the breast cancer]. *Rev Med Chir Soc Med Nat Iasi*, 113.3: 858-63.
11. National Cancer Institute. (2010). Breast Cancer. April 30, 2010.
12. National Cancer Institute. (2010). SEER Cancer Statistics Review 1975-2007. SEER. April 30, 2010.
13. Ng, EY, Kee, EC. (2008). Advanced integrated technique in breast cancer thermography. *J Med Eng Technol*, 32.2: 103-14.
14. Rosenberg, RD, Hunt, WC, Williamson, MR, et al. (1998). Effects of age, breast density, ethnicity, and estrogen replacement therapy on screening mammographic sensitivity and cancer stage at diagnosis: review of 183,134 screening mammograms in Albuquerque, New Mexico. *Radiology*, 209.2: 511-8.
15. Saslow, D, Boetes, C, Burke, W, et al. (2007). American Cancer Society guidelines for breast screening with MRI as an adjunct to mammography. *CA Cancer J Clin*, 57.2: 75-89.
16. Stevens, VL, McCullough, ML, Sun, J, et al. (2010). Folate and other one-carbon metabolism-related nutrients and risk of postmenopausal breast cancer in the Cancer Prevention Study II Nutrition Cohort. *Am J Clin Nutr*.
17. Tan, JM, Ng, EY, Acharya, RU, et al. (2009). Comparative study on the use of analytical software to identify the different stages of breast cancer using discrete temperature data. *J Med Syst*, 33.2: 141-53.
18. USDoHH Services. (2009). Mammograms.
19. Venkataraman, S. (2010). Breast imaging: Mammography and ultrasonography. May 3, 2010.
20. Wald, NJ, Murphy, P, Major, P, et al. (1995). UKCCCR multicentre randomised controlled trial of one and two view mammography in breast cancer screening. *BMJ* 311.7014: 1189-93.
21. Yankaskas, BC, Haneuse, S, Kapp, JM, et al. (2010). Performance of first mammography examination in women younger than 40 years. *J Natl Cancer Inst*, 102.10: 692-701.

#### Disclaimer

This document is for informational purposes only and should not be relied on in the diagnosis and care of individual patients. Medical and Coding/Reimbursement policies do not constitute medical advice, plan preauthorization, certification, an explanation of benefits, or a contract. Members should consult with appropriate healthcare providers to obtain needed medical advice, care, and treatment. Benefits and eligibility are determined before medical guidelines and payment guidelines are applied. Benefits are determined by the member's individual benefit plan that is in effect at the time services are rendered.

The codes for treatments and procedures applicable to this policy are included for informational purposes. Inclusion or exclusion of a procedure, diagnosis or device code(s) does not constitute or imply member coverage or provider reimbursement policy. Please refer to the member's contract benefits in effect at the time of service to determine coverage or non-coverage of these services as it applies to an individual member.

Select Health® makes no representations and accepts no liability with respect to the content of any external information cited or relied upon in this policy. Select Health updates its Coverage Policies regularly, and reserves the right to amend these policies without notice to healthcare providers or Select Health members.

Members may contact Customer Service at the phone number listed on their member identification card to discuss their benefits more specifically. Providers with questions about this Coverage Policy may call Select Health Provider Relations at (801) 442-3692.

No part of this publication may be reproduced, stored in a retrieval system or transmitted, in any form or by any means, electronic, mechanical, photocopying, or otherwise, without permission from Select Health.

"Intermountain Healthcare" and its accompanying logo, the marks of "Select Health" and its accompanying marks are protected and registered trademarks of the provider of this Service and or Intermountain Health Care, Inc., IHC Health Services, Inc., and Select Health, Inc. Also, the content of this Service is proprietary and is protected by copyright. You may access the copyrighted content of this Service only for purposes set forth in these Conditions of Use.

© CPT Only – American Medical Association



## BREAST TOMOSYNTHESIS

Policy # 415

Implementation Date: 5/11/09

Review Dates: 4/22/10, 4/12/12, 6/20/13, 6/16/16, 6/15/17, 7/20/18, 6/10/19, 6/18/20, 6/17/21, 5/19/22, 6/1/23

Revision Dates: 2/07/11, 1/28/14, 1/1/15, 1/9/15

**Disclaimer:**

1. Policies are subject to change without notice.
2. Policies outline coverage determinations for Select Health Commercial, Select Health Advantage (Medicare/CMS), and Select Health Community Care (Medicaid/CHIP) plans. Refer to the "Policy" section for more information.

### Description

Breast cancer is the most common noncutaneous cancer in women. The National Cancer Institute indicates that in 2009, the estimated new cases of deaths from breast cancer in the United States were 192,370 in women and 1,910 in men.

Standard approaches to screening and diagnosis of breast cancer are analog or digital mammography, breast ultrasound, and breast MRI. Mammography or full-field digital mammography (FFDM) remains the mainstay of screening for breast cancer. Mammography may detect cancer one-and-a-half to four years before a cancer becomes clinically evident.

Ultrasonography is commonly used for diagnostic follow-up of an abnormality seen on screening digital mammography, to clarify features of a potential lesion. Ultrasound is used to further evaluate masses or asymmetries and can differentiate a solid mass from a cyst. Ultrasonography is also used to provide guidance for biopsies and other interventions. It is the first line of imaging in a woman who is pregnant or less than thirty years old with focal breast symptoms or findings.

The role of magnetic resonance imaging (MRI) for breast cancer screening is emerging; currently MRI screening, in combination with mammography is targeted to high-risk patients. Screening MRI is recommended for women with an approximately 20%–25% or greater lifetime risk of breast cancer, including women with a strong family history of breast or ovarian cancer and women who were treated for Hodgkin's disease.

The combination of MRI and mammography is recommended by the American Cancer Society in women at high risk of breast cancer ( $\geq 20\%$  to 25% lifetime risk), as defined by risk prediction models based primarily on family history. The cancer mortality risk in this population is assumed to be high enough to justify the increased cost and numbers of follow-up procedures that would be generated because of low specificity.

Tomosynthesis is a tomographic application of digital mammography. The tomosynthesis acquisition mimics conventional mammography with regards to breast positioning and compression, but unlike conventional mammography, the x-ray tube takes multiple low-dose exposures as it moves through a limited (e.g., 30°) arc of motion. The individual images are then reconstructed into a series of thin high-resolution slices that can be displayed individually or in a dynamic ciné mode, with a total radiation dose similar to conventional mammography.

### COMMERCIAL PLAN POLICY/CHIP (CHILDREN'S HEALTH INSURANCE PROGRAM)

Select Health covers breast tomosynthesis as a screening and diagnostic modality in the assessment and management of breast cancer.

#### SELECT HEALTH ADVANTAGE (MEDICARE/CMS)

Coverage is determined by the Centers for Medicare and Medicaid Services (CMS); if a coverage determination has not been adopted by CMS, and InterQual criteria are not available, the Select Health Commercial policy applies. For the most up-to-date Medicare policies and coverage, please visit their search website <http://www.cms.gov/medicare-coverage-database/overview-and-quick-search.aspx?from2=search1.asp&> or the manual website

#### SELECT HEALTH COMMUNITY CARE (MEDIICAID)

Coverage is determined by the State of Utah Medicaid program; if Utah State Medicaid has no published coverage position and InterQual criteria are not available, the Select Health Commercial criteria will apply. For the most up-to-date Medicaid policies and coverage, please visit their website <http://health.utah.gov/medicaid/manuals/directory.php> or the [Utah Medicaid code Look-Up tool](#)

#### Summary of Medical Information

Previous reviews of breast tomosynthesis (BT) in 2008 and 2011 failed to identify sufficient evidence for this technology to be considered proven. Since the previous review of this technology in 2011, two systematic reviews and thirteen primary literature articles have been published which met inclusion criteria for this review. The studies evaluated the results of more than 59,000 patients who underwent mammography and/or BT. Most of the articles report taking into consideration inter-rater reliability, recall rates, cancer detection rate, and study design.

Since the previous review, most of the primary literature articles assess similar endpoints. Both the systematic reviews and 11 of 13 (85%) of the primary literature articles used BT specifically for screening. With regards to their findings, several key endpoints are assessed—inter-rater reliability, recall rates, cancer detection, and comparative outcomes to digital mammography. The following summarizes these findings on several of these areas:

- **Inter-rater Reliability:** Kappa statistics (a statistical measure of inter-rater reliability with values between 0 and 1 where 0 is no agreement at all and 1 is complete agreement) were reported by two authors. Both these papers compared FFDM to BT and compared the conclusions of five radiologists when viewing each type of image. The average kappa statistic was 0.90. Where kappa statistics were not reported but where there were multiple readers, decreases in recall rates and increases in area under the curve were still identified with use of BT.
- **Recall Rates:** Ten of the thirteen papers (77%) addressed the potential for a decrease in recall rates with the use of BT. With the exception of the Rafferty et al. paper, which reported a recall reduction rate of 6–67%, from which reasonable conclusions cannot be drawn, the average recall reduction rate with the use of BT was 27.5% (range = 17.2-37%).
- **Cancer Detection:** There was an inherent inclusion bias against tomosynthesis with respect to cancer detection in a screening population. Many cancers were acquired in patients scheduled for biopsy and had been detected on conventional mammograms as part of standard screening evaluations. It is likely that studies underestimate the potential gains in sensitivity that might occur in clinical practice. For example, the study by Gennaro et al., both CC and MLO images were acquired with FFDM, but this information was compared to BT, which only assessed MLO images. This in turn will decrease the sensitivity of BT as it compares to FFDM. All studies that addressed cancer detection noted an increase in detection with the use of BT. Studies varied, however, in their ability to increase cancer detection to a statistically significant degree.

Specific to comparative sensitivity and specificity to FFDM, all 13 papers illustrated noninferiority to 2D mammography when used as either a screening tool or in follow-up imaging studies. These studies showed sensitivities for breast tomosynthesis, ranging from 76.2% to 100%, compared with 64.1% to 97.5% for full field digital mammography. Similarly, specificity for BT ranged from 74.2 to 92% in these studies compared with a range of 51% to 83% for FFDM. In those studies which looked at recall rates,

### Breast Tomosynthesis, continued

studies identified a reduction in recall rates ranging from 17.2% to 37%.

There is a degree of heterogeneity that exists between the papers that make clear and concise inferences regarding how BT will be used in routine practice difficult. Some studies used a combined technique comparing BT + FFDM to FFDM alone; some were prospective where others were retrospective; some papers assessed BT as a triage tool after FFDM had been done; some used BT as a screening tool and others used it as a diagnostic test.

In conclusion, based upon the updated published evidence, breast tomosynthesis appears to be a tool that is non-inferior to FFDM, decreases recall rates, identifies a statistically significant and non-significant number of breast cancers unidentifiable in FFDM, and has a better area under the curve statistic than does FFDM (GRADE 1B).

#### Billing/Coding Information

##### CPT CODES

<b>77067</b>	Screening mammography, bilateral (2-view study of each breast), including computer-aided detection (CAD) when performed
<b>77061</b>	Digital breast tomosynthesis; unilateral
<b>77062</b>	Digital breast tomosynthesis; bilateral
<b>77063</b>	Screening Digital breast tomosynthesis, bilateral (List separately in addition to code for primary procedure)

##### HCPCS CODES

<b>G0202</b>	Screening mammography, producing direct digital image, bilateral, all views
<b>G0204</b>	Diagnostic mammography, producing direct 2-d digital image, bilateral, all views
<b>G0206</b>	Diagnostic mammography, producing direct 2-d digital image, unilateral, all views
<b>G0279</b>	Diagnostic digital breast tomosynthesis, unilateral or bilateral (list separately in addition to G0204 or G0206)
<b>D24.9</b>	Benign neoplasm of unspecified breast
<b>D48.60</b>	Neoplasm of uncertain behavior of unspecified breast
<b>D48.61</b>	Neoplasm of uncertain behavior of right breast
<b>D48.62</b>	Neoplasm of uncertain behavior of left breast
<b>D49.3</b>	Neoplasm of unspecified behavior of breast
<b>N63</b>	Unspecified lump in breast
<b>R92.0</b>	Mammographic microcalcification found on diagnostic imaging of breast
<b>R92.1</b>	Mammographic calcification found on diagnostic imaging of breast
<b>R92.8</b>	Other abnormal and inconclusive findings on diagnostic imaging of breast
<b>Z12.31</b>	Encounter for screening mammogram for malignant neoplasm of breast
<b>Z12.39</b>	Encounter for other screening for malignant neoplasm of breast

#### Key References

1. Administration, F.a.D. Selenia Dimensions 3D System - P080003. 2013 May 20, 2013 [cited 2013 August 19]; Available from: <http://www.fda.gov/MedicalDevices/ProductsandMedicalProcedures/DeviceApprovalsandClearances/Recently-ApprovedDevices/ucm246400.htm>.
2. Altekruse, S., C. Kosary, and M. Krapcho. SEER Cancer Statistics Review, 1975-2007. 2009 November 2009 [cited 2010 January 10]; Available from: [http://seer.cancer.gov/csr/1975\\_2007/browse\\_csr.php?section=4&page=sect\\_04\\_table.09.html](http://seer.cancer.gov/csr/1975_2007/browse_csr.php?section=4&page=sect_04_table.09.html).
3. American Society of Breast Disease. American Society of Breast Disease Statement on Digital Breast Tomosynthesis. 2013 [cited 2014 January 20].



### Breast Tomosynthesis, continued

4. Arora, N., et al., Effectiveness of a noninvasive digital infrared thermal imaging system in the detection of breast cancer. *Am J Surg*, 2008. 196(4): p. 523-6.
5. Baker, J.A. and J.Y. Lo, Breast tomosynthesis: state-of-the-art and review of the literature. *Acad Radiol*, 2011. 18(10): p. 1298-310.
6. Beasley, J.M., et al., Alcohol and risk of breast cancer in Mexican women. *Cancer Causes Control*, 2010.
7. Benzon Larsen, S., et al., Interaction between ADH1C Arg(272)Gln and alcohol intake in relation to breast cancer risk suggests that ethanol is the causal factor in alcohol related breast cancer. *Cancer Lett*, 2010.
8. Bernardi, D., et al., Prospective study of breast tomosynthesis as a triage to assessment in screening. *Breast Cancer Res Treat*, 2012. 133(1): p. 267-71.
9. BlueCross BlueShield Association. Special Report: Screening Asymptomatic Women with Dense Breasts and Normal Mammograms for Breast Cancer. 2012 [cited 2013 August 15]; Available from: <http://www.bcbs.com/bluereources/tec/vols/27/special-report-screening.html>.
10. Brandt, K.R., et al., Can digital breast tomosynthesis replace conventional diagnostic mammography views for screening recalls without calcifications? A comparison study in a simulated clinical setting. *AJR Am J Roentgenol*, 2013. 200(2): p. 291-8.
11. Carney, P.A., et al., Individual and combined effects of age, breast density, and hormone replacement therapy use on the accuracy of screening mammography. *Ann Intern Med*, 2003. 138(3): p. 168-75.
12. Chakrabarti, K., et al. FDA Executive Summary: Meeting of the Radiological Devices Advisory Panel; Selenia Dimensions 3D\* digital breast tomosynthesis (DBT) system (P080003). 2010 September 24, 2010 [cited 2010 December 28]; Available from: <http://www.fda.gov/downloads/AdvisoryCommittees/CommitteesMeetingMaterials/MedicalDevices/MedicalDevicesAdvisoryCommittee/RadiologicalDevicesPanel/UCM226661.pdf>.
13. Ciatto, S., et al., Integration of 3D digital mammography with tomosynthesis for population breast-cancer screening (STORM): a prospective comparison study. *Lancet Oncol*, 2013. 14(7): p. 583-9.
14. Ferini, R., et al., Screening mammography for breast cancer: American College of Preventive Medicine practice policy statement. *Am J Prev Med*, 1996. 12(5): p. 340-1.
15. Fletcher, S.W., et al., Report of the International Workshop on Screening for Breast Cancer. *J Natl Cancer Inst*, 1993. 85(20): p. 1644-56.
16. Fletcher, S.W. Screening for breast cancer: Strategies and recommendations. 2013 June 11, 2013 [cited 2013 August 15]; Available from: [http://www.uptodate.com/contents/screening-for-breast-cancer-strategies-and-recommendations?detectedLanguage=en&source=search\\_result&search=breast+mri&selectedTitle=2~46&provider=noProvider#H14](http://www.uptodate.com/contents/screening-for-breast-cancer-strategies-and-recommendations?detectedLanguage=en&source=search_result&search=breast+mri&selectedTitle=2~46&provider=noProvider#H14).
17. Gennaro, G., et al., Performance comparison of single-view digital breast tomosynthesis plus single-view digital mammography with two-view digital mammography. *Eur Radiol*, 2013. 23(3): p. 664-72.
18. Haas, B.M., et al., Comparison of Tomosynthesis Plus Digital Mammography and Digital Mammography Alone for Breast Cancer Screening. *Radiology*, 2013.
19. Hayes Prognosis Notes. Selenia Dimensions Digital Tomosynthesis System. 2010 November 30, 2010 [cited 2010 November 30].
20. Institute, N.C. SEER Stat Fact Sheets: Breast. 2013 [cited 2013 August 13]; Available from: <http://seer.cancer.gov/statfacts/html/breast.html#incidence-mortality>.
21. Kolb, G.R., Economic Implications of Breast Density and the Early Detection of Breast Cancer, 2011.
22. Kopans, D., et al., Calcifications in the breast and digital breast tomosynthesis. *Breast J*, 2011. 17(6): p. 638-44.
23. Mathis, K.L., et al., Palpable presentation of breast cancer persists in the era of screening mammography. *J Am Coll Surg*, 2010. 210(3): p. 314-8.
24. Mayo Clinic Staff. Breast Cancer Definition. 2009 November 19, 2009 [cited 2010 December 20]; Available from: <http://www.mayoclinic.com/health/breast-cancer/ds00328>.
25. Michell, M.J., et al., A comparison of the accuracy of film-screen mammography, full-field digital mammography, and digital breast tomosynthesis. *Clin Radiol*, 2012. 67(10): p. 976-81.
26. Mun, H.S., et al., Assessment of extent of breast cancer: Comparison between digital breast tomosynthesis and full-field digital mammography. *Clin Radiol*, 2013. 68(12): p. 1254-9.
27. Nasui, B., et al., [Alcohol intake in relationship with the breast cancer]. *Rev Med Chir Soc Med Nat Iasi*, 2009. 113(3): p. 858-63.
28. Radiology, A.C.o. Tomosynthesis Breast Cancer Screening Study. 2013 [cited 2013 August]; Available from: <http://www.acr.org/About-Us/Media-Center/Press-Releases/2013-Press-Releases/20130110ACR-SBI-Statement-on-Skaane-et-al>.
29. Rafferty, E.A., et al., Assessing radiologist performance using combined digital mammography and breast tomosynthesis compared with digital mammography alone: results of a multicenter, multireader trial. *Radiology*, 2013. 266(1): p. 104-13.
30. Rose, S.L., et al., Implementation of breast tomosynthesis in a routine screening practice: an observational study. *AJR Am J Roentgenol*, 2013. 200(6): p. 1401-8.
31. Saslow, D., et al., American Cancer Society guidelines for breast screening with MRI as an adjunct to mammography. *CA Cancer J Clin*, 2007. 57(2): p. 75-89.
32. Skaane, P., et al., Comparison of digital mammography alone and digital mammography plus tomosynthesis in a population-based screening program. *Radiology*, 2013. 267(1): p. 47-56.
33. Skaane, P., et al., Digital breast tomosynthesis (DBT): initial experience in a clinical setting. *Acta Radiol*, 2012. 53(5): p. 524-9.
34. Smith, A., Full-field breast tomosynthesis. *Radiol Manage*, 2005. 27(5): p. 25-31.
35. Society, A.C. What's new in breast cancer research and treatment. 2013 [cited 2013 August 16]; Available from: <http://www.cancer.org/cancer/breastcancer/detailedguide/breast-cancer-new-research>.
36. Stevens, V.L., et al., Folate and other one-carbon metabolism-related nutrients and risk of postmenopausal breast cancer in the Cancer Prevention Study II Nutrition Cohort. *Am J Clin Nutr*, 2010.
37. Thibault, F., et al., Digital breast tomosynthesis versus mammography and breast ultrasound: a multireader performance study. *Eur Radiol*, 2013. 23(9): p. 2441-9.
38. Wald, N.J., et al., UKCCCR multicentre randomised controlled trial of one and two view mammography in breast cancer screening. *BMJ*, 1995. 311(7014): p. 1189-93.
39. Yankaskas, B.C., et al., Performance of first mammography examination in women younger than 40 years. *J Natl Cancer Inst*, 2010. 102(10): p. 692-701.



### Breast Tomosynthesis, continued

40. Zuley, M.L., et al., Digital breast tomosynthesis versus supplemental diagnostic mammographic views for evaluation of noncalcified breast lesions. *Radiology*, 2013. 266(1): p. 89-95.

#### Disclaimer

This document is for informational purposes only and should not be relied on in the diagnosis and care of individual patients. Medical and Coding/Reimbursement policies do not constitute medical advice, plan preauthorization, certification, an explanation of benefits, or a contract. Members should consult with appropriate healthcare providers to obtain needed medical advice, care, and treatment. Benefits and eligibility are determined before medical guidelines and payment guidelines are applied. Benefits are determined by the member's individual benefit plan that is in effect at the time services are rendered.

The codes for treatments and procedures applicable to this policy are included for informational purposes. Inclusion or exclusion of a procedure, diagnosis or device code(s) does not constitute or imply member coverage or provider reimbursement policy. Please refer to the member's contract benefits in effect at the time of service to determine coverage or non-coverage of these services as it applies to an individual member.

Select Health® makes no representations and accepts no liability with respect to the content of any external information cited or relied upon in this policy. Select Health updates its Coverage Policies regularly, and reserves the right to amend these policies without notice to healthcare providers or Select Health members.

Members may contact Customer Service at the phone number listed on their member identification card to discuss their benefits more specifically. Providers with questions about this Coverage Policy may call Select Health Provider Relations at (801) 442-3692.

No part of this publication may be reproduced, stored in a retrieval system or transmitted, in any form or by any means, electronic, mechanical, photocopying, or otherwise, without permission from Select Health.

"Intermountain Healthcare" and its accompanying logo, the marks of "Select Health" and its accompanying marks are protected and registered trademarks of the provider of this Service and/or Intermountain Health Care, Inc., IHC Health Services, Inc., and Select Health, Inc. Also, the content of this Service is proprietary and is protected by copyright. You may access the copyrighted content of this Service only for purposes set forth in these Conditions of Use.

© CPT Only – American Medical Association



## MEDICAL POLICY

### FUNCTIONAL MAGNETIC RESONANCE IMAGING

Policy # 628

Implementation Date: 9/18/18

Review Dates: 10/15/19, 10/15/20, 11/18/21, 9/15/22, 10/24/23, 10/17/24

Revision Dates: 12/28/20

**Disclaimer:**

1. Policies are subject to change without notice.
2. Policies outline coverage determinations for Select Health Commercial, Select Health Advantage (Medicare/CMS), and Select Health Community Care (Medicaid/CHIP) plans. Refer to the "Policy" section for more information.

#### Description

Functional magnetic resonance imaging (fMRI) measures the small changes in blood flow that occur with brain activity. It may be used to examine the brain's functional anatomy (determine which parts of the brain are handling critical functions), evaluate the effects of stroke or other disease, or to guide brain treatment. fMRI may detect abnormalities within the brain that cannot be found with other imaging techniques.

#### COMMERCIAL PLAN POLICY AND CHIP (CHILDREN'S HEALTH INSURANCE PROGRAM)

Application of coverage criteria is dependent upon an individual's benefit coverage at the time of the request.

**Select Health considers fMRI medically necessary** to identify vulnerable cortex substrate in pre-surgical evaluation of individuals with any of the following chronic conditions:

- brain tumors
- epilepsy
- vascular malformations

**Select Health considers fMRI experimental and investigational** for the diagnosis, monitoring, prognosis, or surgical management of the following conditions/diseases (not an all-inclusive list), because its effectiveness for these indications has not been established:

- Alzheimer's disease
- Anoxic-ischemic brain injury
- Attention-deficit hyperactivity disorder
- Bipolar disorder
- Chronic pain (including fibromyalgia)
- Disorders of consciousness (e.g., locked-in syndrome, minimally conscious state (subacute/chronic; traumatic/non-traumatic), and coma/vegetative state)
- Multiple sclerosis
- Parkinson's disease
- Psychotic depression
- Schizophrenia
- Stroke/stroke rehabilitation
- Trauma (e.g., head injury)

### Functional Magnetic Resonance Imaging, continued

#### SELECT HEALTH MEDICARE

Coverage is determined by the Centers for Medicare and Medicaid Services (CMS); if a coverage determination has not been adopted by CMS, and InterQual criteria are not available, the Select Health Commercial policy applies. For the most up-to-date Medicare policies and coverage, please visit their search website <http://www.cms.gov/medicare-coverage-database/overview-and-quick-search.aspx?from2=search1.asp&> or [the manual website](#)

#### SELECT HEALTH COMMUNITY CARE (MEDICAID)

Coverage is determined by the State of Utah Medicaid program; if Utah State Medicaid has no published coverage position and InterQual criteria are not available, the Select Health Commercial criteria will apply. For the most up-to-date Medicaid policies and coverage, please visit their website <http://health.utah.gov/medicaid/manuals/directory.php> or the [Utah Medicaid code Look-Up tool](#)

#### Summary of Medical Information

The attractions of fMRI have made it a popular tool for imaging normal brain function, especially for psychologists. Over the last decade it has provided several new insights, including further research into language, pain, learning, and emotion, as well as the investigation of how memories are formed.

#### Billing/Coding Information

*Covered: For the conditions outlined above*

#### CPT CODES

- |              |   |
|--------------|---|
| <b>70554</b> | Magnetic resonance imaging, brain, functional MRI; including test selection and administration of repetitive body part movement and/or visual stimulation, not requiring physician or psychologist administration   |
| <b>70555</b> | Magnetic resonance imaging, brain, functional MRI; requiring physician or psychologist administration of entire neurofunctional testing   |
| <b>96020</b> | Neurofunctional testing selection and administration during noninvasive imaging functional brain mapping, with test administered entirely by a physician or other qualified health care professional (ie, psychologist), with review of test results and report |

#### Key References

1. *Magnetic Resonance, Functional (fMRI) – Brain*. (n.d.) Retrieved from <https://www.radiologyinfo.org/en/info.cfm?pg=fmribrain>
2. *What is Functional Magnetic Resonance Imaging (fMRI)?* Retrieved from <https://psychcentral.com/lib/what-is-functional-magnetic-resonance-imaging-fmri/>

#### Disclaimer

This document is for informational purposes only and should not be relied on in the diagnosis and care of individual patients. Medical and Coding/Reimbursement policies do not constitute medical advice, plan preauthorization, certification, an explanation of benefits, or a contract. Members should consult with appropriate healthcare providers to obtain needed medical advice, care, and treatment. Benefits and eligibility are determined before medical guidelines and payment guidelines are applied. Benefits are determined by the member's individual benefit plan that is in effect at the time services are rendered.

The codes for treatments and procedures applicable to this policy are included for informational purposes. Inclusion or exclusion of a procedure, diagnosis or device code(s) does not constitute or imply member coverage or provider reimbursement policy. Please refer to the member's contract benefits in effect at the time of service to determine coverage or non-coverage of these services as it applies to an individual member.

Select Health® makes no representations and accepts no liability with respect to the content of any external information cited or relied upon in this policy. Select Health updates its Coverage Policies regularly, and reserves the right to amend these policies without notice to healthcare providers or Select Health members.

Members may contact Customer Service at the phone number listed on their member identification card to discuss their benefits more specifically. Providers with questions about this Coverage Policy may call Select Health Provider Relations at (801) 442-3692.

### Functional Magnetic Resonance Imaging, continued

No part of this publication may be reproduced, stored in a retrieval system or transmitted, in any form or by any means, electronic, mechanical, photocopying, or otherwise, without permission from Select Health.

"Intermountain Healthcare" and its accompanying logo, the marks of "Select Health" and its accompanying marks are protected and registered trademarks of the provider of this Service and or Intermountain Health Care, Inc., IHC Health Services, Inc., and Select Health, Inc. Also, the content of this Service is proprietary and is protected by copyright. You may access the copyrighted content of this Service only for purposes set forth in these Conditions of Use.

© CPT Only – American Medical Association



## MAGNETIC ENCEPHALOGRAPHY (MEG)/ MAGNETIC SOURCE IMAGING (MSI)

Policy # 279

Implementation Date: 8/18/05

Review Dates: 8/21/06, 8/23/07, 8/21/08, 8/13/09, 8/19/10, 9/15/11, 11/29/12, 10/24/13, 10/23/14, 4/14/16, 4/27/17, 6/21/18, 4/12/19, 4/15/20, 4/15/21, 3/18/22, 4/20/23, 4/19/24

Revision Dates: 1/17/14

**Disclaimer:**

1. Policies are subject to change without notice.
2. Policies outline coverage determinations for Select Health Commercial, Select Health Advantage (Medicare/CMS), and Select Health Community Care (Medicaid/CHIP) plans. Refer to the "Policy" section for more information.

### Description

Magnetic source imaging (MSI) has been used to evaluate brain function in patients with epilepsy, tumors, arteriovenous malformations (AVMs), trauma, stroke, and other neurological and psychiatric conditions. However, now the most common clinical applications of MSI are evaluation of patients with medically refractory epilepsy and for assessment of patients with brain masses such as tumors or AVMs.

Magnetic source imaging (MSI) is a noninvasive imaging technique that combines functional data obtained via magnetic encephalography (MEG) with structural data obtained via magnetic resonance imaging (MRI) to provide a detailed picture of the mapping of brain function onto brain structure. The procedure makes use of the fact that current flow within brain cells generates a surrounding neuromagnetic field. Changes in the spatial pattern of the summated neuromagnetic field generated by parts of the brain are monitored and recorded using MEG. This information is integrated with structural MRI data to identify the brain structures responsible for the observed currents. In this manner, MSI provides a spatiotemporal picture of the workings of the brain on a scale of millimeters and milliseconds.

### COMMERCIAL PLAN POLICY AND CHIP (CHILDREN'S HEALTH INSURANCE PROGRAM)

Application of coverage criteria is dependent upon an individual's benefit coverage at the time of the request.

**Select Health covers magnetic encephalography (MEG)/magnetic source imaging (MSI) in limited circumstances:**

1. For preoperative surgical planning of individuals with intractable seizure disorders, which have failed to respond to multiple antiepileptic regimens, and in whom the seizure focus has not been adequately identified using traditional means.
2. For preoperative brain function mapping for individuals with intracranial tumors.
3. For preoperative brain function mapping for individuals undergoing surgery for AVMs.

**Select Health does NOT cover other indications such as functional neurological or psychological testing.** This meets the plan's definition of experimental/investigational.

### Magnetic Encephalography (MEG)/Magnetic Source Imaging (MSI), continued

#### SELECT HEALTH MEDICARE

Coverage is determined by the Centers for Medicare and Medicaid Services (CMS); if a coverage determination has not been adopted by CMS, and InterQual criteria are not available, the Select Health Commercial policy applies. For the most up-to-date Medicare policies and coverage, please visit their search website <http://www.cms.gov/medicare-coverage-database/overview-and-quick-search.aspx?from2=search1.asp&> or [the manual website](#)

#### SELECT HEALTH COMMUNITY CARE (MEDICAID)

Coverage is determined by the State of Utah Medicaid program; if Utah State Medicaid has no published coverage position and InterQual criteria are not available, the Select Health Commercial criteria will apply. For the most up-to-date Medicaid policies and coverage, please visit their website <http://health.utah.gov/medicaid/manuals/directory.php> or the [Utah Medicaid code Look-Up tool](#)

#### Summary of Medical Information

The recent Hayes review on MEG/MSI identifies the difficulties in sorting the evidence for a procedure such as this, which applied to only a small pool of potential patients. Sample sizes in the studies tend to be small, and thus, the studies are generally not powered to result in broad conclusions. However, the Hayes review identified multiple studies that were positive in their application of this technology when compared with standard testing methods. The issue of limited studies with small sample size is also the primary driver resulting in the negative conclusion of the Blue Cross TEC report. However, the body of the TEC review acknowledges that the limited studies still identify MEG/MSI testing may be as good, if not better in some instances, than standard EEG testing. It also recognizes MEG/MSI to be nearly equal to intracranial EEG testing.

The study by Bazil identifies the significant costs associated with uncontrolled epilepsy, while the study by Berg et al. identifies through retrospective analysis the limitations of current methods in adequately identifying appropriate surgical candidates. In their study published in the Journal of Clinical Neurophysiology, Barkley and Baumgartner identify the role MEG/MSI has in identifying patients who may otherwise not be deemed suitable for surgery. Pataria et al. further support this study's conclusion in their 2004 Neurology article, specifically looking at the role of MEG in epilepsy surgery; other small studies also support this conclusion. Though these studies are not powered to reach broad conclusions, they at least provide level II/III evidence of the benefit of MEG/MSI in selected patients with refractory seizure problems.

Similar studies by Bowyer et al. and Oishi have also identified the statistical reliability and clinical utility of MEG/MSI testing in patients with CNS tumors and cavernous hemangiomas, when compared to the current standard methods of testing.

The American Clinical MEG Society published a position statement in 2009 (Bagic et al.), in which it provided the following recommendation amongst several recommendations: The routine clinical use of MEG/MSI in obtaining noninvasive, nonredundant localizing information in presurgical evaluation of patients with medically intractable localization-related epilepsy.

A review from 2017 (Stefan et al.), noted problems with some of these studies (e.g., lack of long-term outcomes, small sample sizes, selection bias of non-lesional or unclear cases). The review notes that there are uses in presurgical planning, but larger prospective studies would be helpful.

#### Billing/Coding Information

##### CPT CODES

- |              |  |
|--------------|--|
| <b>95965</b> | Magnetoencephalography (MEG), recording and analysis; for spontaneous brain magnetic activity (e.g., epileptic cerebral cortex localization) |
| <b>95966</b> | ; for evoked magnetic fields, single modality (e.g., sensory, motor, language, or visual cortex localization)                                |



### Magnetic Encephalography (MEG)/Magnetic Source Imaging (MSI), continued

**95967** ; for evoked magnetic fields, each additional modality (e.g., sensory, motor, language, or visual cortex localization) (List separately in addition to code for primary procedure)

#### HCPCS CODES

**S8035** Magnetic source imaging

#### **Key References**

1. Areas of interictal spiking are associated with metabolic dysfunction in MRI-negative temporal lobe epilepsy. Shih JJ, Weisend MP, Lewine J, Sanders J, Dermon J, Lee R: *Epilepsia* 45(3): 2004;223-229.
2. A randomized, controlled trial of surgery for temporal-lobe epilepsy. Wiebe S; Girvin JP; Eliasziw M. *N Engl J Med* 2001 Aug 2;345(5):311-8.
3. Bagic, A., M. E. Funke, J. Ebersole and A. P. S. Committee (2009). "American Clinical MEG Society (ACMEGS) position statement: the value of magnetoencephalography (MEG)/magnetic source imaging (MSI) in noninvasive presurgical evaluation of patients with medically intractable localization-related epilepsy." *J Clin Neurophysiol* 26(4): 290-293.
4. Cavemous haemangiomas, epilepsy and treatment strategies. Stefan H, Hammen T: *Acta Neurol Scand* 110:393-397, 2004.
5. Combined MEG/EEG analysis of the interictal spike complex in mesial temporal lobe epilepsy. Pataraia E, Lindinger G, Deecke L, Mayer D, Baumgartner Ch: *NeuroImage* 2005;24: 607-614.
6. Comparison of magnetoencephalographic spikes with and without concurrent electroencephalographic spikes in extratemporal epilepsy. Park HM, Nakasato N, Iwasaki M, Shamoto H, Tominaga T, Yoshimoto T: *Tohoku J Exp Med*. 2004;203(3): 165-74.
7. Comprehensive care of the epilepsy patient—control, co-morbidity, and cost. Bazil CW: *Epilepsia* 2004;45(Suppl 6): 3-12.
8. Consistency of interictal and ictal onset localization using magnetoencephalography in patients with partial epilepsy. Tang L, Mantle M, Ferrari P, Schiffbauer H, Rowley HA, Barbaro NM, Berger MS, Roberts TPL: *J Neurosurg* 2003;98:837-845.
9. Detection of epileptiform activity by human interpreters: blinded comparison between electroencephalography and magnetoencephalography. Iwasaki M, Pestana E, Burgess RC, Luders HO, Shamoto H, Nakasato N: *Epilepsia* 2005;46 (1): 59-68.
10. Detection and significance of focal, interictal, slow-wave activity visualized by magnetoencephalography for localization of a primary epileptogenic region. Ishibashi H, Simos PO, Castillo EM, Maggio WW, Wheless JW, Kim HL, Venkataraman V, Sanders DK, Breier n, Zhang W, Davis RN, Papanicolaou AC: *J Neurosurg*. 2002;96(4): 724-30.
11. Determination of language dominance with synthetic aperture magnetometry: comparison with the Wada test. Hirata M, Kato A, Taniguchi M, Saitoh Y, Ninomiya H, Ihara A, Kishima H, Oshino S, Baba T, Yorifuji S, Yoshimine T: *NeuroImage* 2004;23: 46-53/04.
12. Does magnetoencephalography add to scalp video-EEG as a diagnostic tool in epilepsy surgery? Pataraia E, Simos PO, Castillo EM, Billingsley RL, Sarkari S, Wheless JW, Maggio V, Maggio W, Baumgartner JE, Swank PR, Breier JI, Papanicolaou AC: *Neurology* 2004;62:943-948.
13. Electroclinical and magnetoencephalographic studies in epilepsy patients with polymicrogyria. Bumeo JG, Bebin M, Kuzniecky RI, Knowlton RC: *Epilepsy Research* 2004;62: 125-133.
14. Epilepsy surgery, resection volume and MSI localization in lesional frontal lobe epilepsy. Genow A, Hummel C, Scheler G, Hopfengartner R, Kaltenhauser M, Buchfelder M, Romstock J, Stefan H: *NeuroImage* 2004;21:444- 449.
15. Functional Activity within Brain Tumors: A Magnetic Source Imaging Study. Schiffbauer H, Ferrari P, Rowley HA, Berger MS, Roberts TPL: *Neurosurgery* 2001;49:1313-1321.
16. Hayes Inc. Medical Technology Directory. Magnetoencephalography and Magnetic Source Imaging of the Brain. 2/28/05.
17. Integrating sensory and motor mapping in a comprehensive MEG protocol: clinical validity and replicability. Castillo EM, Simos PG, Wheless JW, Baumgartner JE, Breier JI, Billingsley RL, Sarkari S, Fitzgerald ME, Papanicolaou AC: *NeuroImage* 2004;21 (3):973-83.
18. Language laterality determined by MEG mapping with MR-FOCUSS. Bowyer SM, Moran JE, Weiland BJ, Mason KM, Greenwald ML, Smith BJ, Barkley GL, Tepley N: *Epilepsy & Behavior* 2005;6:235-241.
19. Magnetic brain source imaging of focal epileptic activity: a synopsis of 455 cases. Stefan H, Hummel C, Scheler G, Genow A, Druschky K, Tilz C, Kaltenhauser M, Hopfengartner R, Buchfelder M, Romstock J: *Brain* 2003;126:2396-2405.
20. Magnetoencephalography-directed surgery in patients with neocortical epilepsy. Mamelak AN; Lopez N; Akhtari M; Sutherling W: *J Neurosurg* ,2002;97:865-873.
21. Magnetoencephalographic representation of the sensorimotor hand area in cases of intracerebral tumour. Oishi M, Fukuda M, Kameyama S, Kawaguchi T, Masuda H, Tanaka R: *J Neurol Neurosurg Psychiatry* 74:1649-1654,2003.
22. Magnetoencephalographically directed review of high-spatial-resolution surface-coil MR images improves lesion detection in patients with extratemporal epilepsy. Moore KR, Funke ME, Constantino T, Katzman GL, Lewine JD: *Radiology* 2002;225(3): 880-887.
23. Magnetoencephalography in epilepsy. Knowlton RC, Shih J: *Epilepsia* 2004;45 (Suppl 4): 61-71.
24. Magnetoencephalography source localization and surgical outcome in temporal lobe epilepsy. Assaf BA, Karkar KM, Laxer KD, Garcia P A, Austin EJ, Barbaro NM, AminoffMJ: *Clinical Neurophysiology* 2004;115:2066-2076.
25. MEG predicts epileptic zone in lesional extrahippocampal epilepsy: 12 pediatric surgery cases. Otsubo H, Ochi A, Elliott I, Chuang SH, Rutka JT, Jay V, Aung M, Sobel DF, Snead OC: *Epilepsia* 2001;42(12): 1523-1530.
26. MEG and EEG in Epilepsy. Gregory L. Barkley and Christoph Baumgartner: *Journal of Clinical Neurophysiology* 2003;20 (3): 163-178.
27. Multimodality neuroimaging evaluation improves the detection of subtle cortical dysplasia in seizure patients. Zhang W; Simos PO; Ishibashi H; Wheless JW; Castillo EM; Kim HL; Baumgartner JE; Sarkari S; Papanicolaou AC: *Neurological Research*/03;2 5:53-57.

### Magnetic Encephalography (MEG)/Magnetic Source Imaging (MSI), continued

28. Practice Parameter: Temporal lobe and localized neocortical resections for epilepsy. Report of the Quality Standards Subcommittee of the American Academy of Neurology, in Association with the American Epilepsy Society and the American Association of Neurological Surgeons. *Neurology* ;60. February.
29. Preoperative magnetic source imaging for brain tumor surgery: a quantitative comparison with intraoperative sensory and motor mapping. Schiffbauer H, Berger MS, Ferrari P, Freudenstein D, Rowley HA, Roberts TPL. *J Neurosurg* 2002;97:1333-1342.
30. Stefan, H. and E. Trinka (2017). "Magnetoencephalography (MEG): Past, current and future perspectives for improved differentiation and treatment of epilepsies." *Seizure* 44: 121-124.
31. Surgical Implications of Neuromagnetic Spike Localization in Temporal Lobe Epilepsy. Iwasaki M, Nakasato N, Shamoto H, Nagamatsu K, Kanno A, Hatanaka K, Yoshimoto T. *Epilepsia* 43(4): 415-424/02.
32. The multicenter study of epilepsy surgery: recruitment and selection for surgery. Berg AT, Vickrey BG, Langfitt JT, Sperling MR, Walczak TS, Shinnar S, Bazil CW, Pacia SV, Spencer SS; Multicenter Study of Epilepsy Surgery. *Epilepsia* 2003;44 (11): 1425-33.
33. The use of antiepileptic drugs—principles and practice. Sander JW. *Epilepsia* 2004;45 (Suppl 6): 28-34.
34. Utilization of magnetoencephalography results to obtain favourable outcomes in epilepsy surgery. Fischer M, Scheler G and stefan H. *Brain* 2005;128: 153-157.

#### Disclaimer

This document is for informational purposes only and should not be relied on in the diagnosis and care of individual patients. Medical and Coding/Reimbursement policies do not constitute medical advice, plan preauthorization, certification, an explanation of benefits, or a contract. Members should consult with appropriate healthcare providers to obtain needed medical advice, care, and treatment. Benefits and eligibility are determined before medical guidelines and payment guidelines are applied. Benefits are determined by the member's individual benefit plan that is in effect at the time services are rendered.

The codes for treatments and procedures applicable to this policy are included for informational purposes. Inclusion or exclusion of a procedure, diagnosis or device code(s) does not constitute or imply member coverage or provider reimbursement policy. Please refer to the member's contract benefits in effect at the time of service to determine coverage or non-coverage of these services as it applies to an individual member.

Select Health® makes no representations and accepts no liability with respect to the content of any external information cited or relied upon in this policy. Select Health updates its Coverage Policies regularly, and reserves the right to amend these policies without notice to healthcare providers or Select Health members.

Members may contact Customer Service at the phone number listed on their member identification card to discuss their benefits more specifically. Providers with questions about this Coverage Policy may call Select Health Provider Relations at (801) 442-3692.

No part of this publication may be reproduced, stored in a retrieval system or transmitted, in any form or by any means, electronic, mechanical, photocopying, or otherwise, without permission from Select Health.

"Intermountain Healthcare" and its accompanying logo, the marks of "Select Health" and its accompanying marks are protected and registered trademarks of the provider of this Service and/or Intermountain Health Care, Inc., IHC Health Services, Inc., and Select Health, Inc. Also, the content of this Service is proprietary and is protected by copyright. You may access the copyrighted content of this Service only for purposes set forth in these Conditions of Use.

© CPT Only – American Medical Association



## MAGNETIC RESONANCE-GUIDED FOCUSED ULTRASOUND FOR ESSENTIAL TREMOR

Policy # 560

Implementation Date: 12/3/14

Review Dates: 12/10/15, 12/15/16, 12/21/17, 12/13/18, 12/18/19, 12/17/20, 11/28/21, 1/18/23, 12/21/23, 12/13/24

Revision Dates:

**Disclaimer:**

1. Policies are subject to change without notice.
2. Policies outline coverage determinations for Select Health Commercial, Select Health Medicare (CMS), and Select Health Community Care (Medicaid) plans. Refer to the "Policy" section for more information.

### Description

Essential tremor (ET) is the most common type of tremor. ET is one of the most common neurological diseases, with a prevalence of approximately 4% in people aged forty and older, and considerably higher among people in their sixties, seventies, eighties, and nineties.

Beta blockers are the most used medication for the treatment of ET. The efficacy of beta blockers has been demonstrated primarily for propranolol, and most of the studies evaluated short-term therapy. Anticonvulsants such as Gabapentin, Primidone, and Topiramate can also be used to reduce tremors. Alcohol, Benzodiazepines, and Botulinum Toxin are also sometimes used as well.

Surgical options are considered when conservative therapies fail. Common surgeries include thalamotomy, deep brain stimulation (DBS), radiofrequency, Gamma knife thalamotomy, or stereotactic radiosurgery.

Magnetic resonance-guided focused ultrasound (MRgFUS) is an alternative non-invasive procedure which uses focused ultrasound energy to ablate deep within the human body. It is typically performed under magnetic resonance image (MRI) guidance. The procedure begins with the acquisition of a planning image which captures the region of interest that will be treated. The clinician then manually identifies points on the reference image that indicate where ultrasound energy should be deposited to ablate the tissue. During the procedure, MR images are acquired in order to monitor target temperature changes as well as temperature of surrounding tissue.

In high-intensity focused ultrasound surgery, ultrasound waves are applied from different angles to the center of the region of interest. Induced temperature elevations up to 65–100°C result in coagulation necrosis with high spatial precision (approximately 1 mm). Changes in temperature are automatically registered by the MR system and are transmitted to the ultrasound transducer by a close-looped feedback controller. MRgFUS should preferably rely on high-field-strength MR scanners (three tesla or higher), as low-field scanners suffer from limited spatial resolution and impaired quantification of local tissue temperatures. With pulsed ultrasound and intermittent periods of cooling, the intervention times also depend on the volume of the area treated. Currently, MRgFUS treatment times, with the patient in the prone position within the scanner range, are between thirty and 150 minutes, possibly with a significant impairment of patient comfort.

During treatment, the patient lies in the MRI scanner with a novel helmet-like, multi-channel high power phased array transducer, used to destroy targeted tissue. The patient is awake the entire time and interacts with the treatment team.

The physician plans and conducts the procedure from a computer screen in the adjacent MRI control room. Immediately at the end of the treatment, the clinical effect of the MRgFUS lesioning can be evaluated. MRgFUS does not use ionizing radiation, so treatment may be repeated, may be staged as

### Magnetic Resonance-Guided Focused Ultrasound for Essential Tremor, continued

the disease progresses, and has no risks of toxicity and accumulated dose effects. Several clinical trials have been initiated. In functional neurosurgery, the goal is to ameliorate symptoms by targeting specific neural pathways in patients with movement disorders.

#### COMMERCIAL PLAN POLICY AND CHIP (CHILDREN'S HEALTH INSURANCE PROGRAM)

Select Health does NOT cover magnetic resonance-guided focused ultrasound in the management of essential tremor as it is considered experimental/investigational.

#### SELECT HEALTH MEDICARE (CMS)

Coverage is determined by the Centers for Medicare and Medicaid Services (CMS); if a coverage determination has not been adopted by CMS, and InterQual criteria are not available, the Select Health Commercial policy applies. For the most up-to-date Medicare policies and coverage, please visit their search website <http://www.cms.gov/medicare-coverage-database/overview-and-quick-search.aspx?from2=search1.asp&> or the manual website

#### SELECT HEALTH COMMUNITY CARE (MEDICAID)

Select Health Community Care policies typically align with State of Utah Medicaid policy, including use of InterQual. There may be situations where NCD/LCD criteria or Select Health commercial policies are used. For the most up-to-date Medicaid policies and coverage, please visit their website <http://health.utah.gov/medicaid/manuals/directory.php> or the [Utah Medicaid code Look-Up tool](#)

#### Summary of Medical Information

Only three primary literature articles met inclusion criteria for this report. A paper by Elias et al. demonstrated that total tremor improved in all patients who underwent MRgFUS treatment for essential tremor. However, the study was an uncontrolled study in only 15 patients. The paper by Sperling et al. showed a statistically significant improvement in stop reaction time after treatment with MRgFUS.

In summary, as only three papers were identified, additional information is needed in order to draw meaningful conclusions regarding safety, efficacy, comparative effectiveness to standard treatments, durability of effect, and appropriate patient selection.

#### Billing/Coding Information

##### CPT CODES

**0398T** Magnetic resonance image guided high intensity focused ultrasound (MRgFUS), stereotactic ablation lesion, intracranial for movement disorder including stereotactic navigation and frame placement when performed

##### HCPCS CODES

**C9734** Focused ultrasound ablation/therapeutic intervention, other than uterine leiomyomata, with magnetic resonance (MR) guidance

#### Key References

1. Aliaev lu, G., et al., [Treatment of prostatic cancer with high intensity focused ultrasound (HIFU) using Ablatherm device]. Urologia, 2007(6): p. 39-44.
2. Calzetti, S., et al., Clinical and computer-based assessment of long-term therapeutic efficacy of propranolol in essential tremor. Acta Neurol Scand, 1990. 81(5): p. 392-6.
3. Chang, W. S., et al., Unilateral magnetic resonance guided focused ultrasound thalamotomy for essential tremor: practices and clinicoradiological outcomes. J Neurol Neurosurg Psychiatry, 2014.
4. ClinicalTrials.gov. ExAblate Transcranial MR Guided Focused Ultrasound for the Treatment of Essential Tremors. 2014 March 2014 [cited 2014 March 12]; Available from: <http://www.clinicaltrials.gov/ct2/show/NCT01827904>.
5. Deuschl, G., et al., Treatment of patients with essential tremor. Lancet Neurol, 2011. 10(2): p. 148-61.9.
6. Elias, W.J., et al., A pilot study of focused ultrasound thalamotomy for essential tremor. N Engl J Med, 2013. 369(7): p. 640-8.
7. Gironell, A., et al., A randomized placebo-controlled comparative trial of gabapentin and propranolol in essential tremor. Arch

### Magnetic Resonance-Guided Focused Ultrasound for Essential Tremor, continued

- Neurol, 1999. 56(4): p. 475-80.
8. Growdon, J.H., B.T. Shahani, and R.R. Young. The effect of alcohol on essential tremor. *Neurology*, 1975. 25(3): p. 259-62.
  9. InSightec. Focused Ultrasound Essential Tremor Treatment with ExAblate Neuro. 2013 [cited 2013 October 11]; Available from: [http://www.insightec.com/Essential\\_Tremor.html](http://www.insightec.com/Essential_Tremor.html).
  10. Klebe, S., et al., Influence of alcohol on gait in patients with essential tremor. *Neurology*, 2005. 65(1): p. 96-101.
  11. Koller, W.C., Alcoholism in essential tremor. *Neurology*, 1983. 33(8): p. 1074-6.
  12. Koller, W.C. and N. Biary, Effect of alcohol on tremors: comparison with propranolol. *Neurology*, 1984. 34(2): p. 221-2.
  13. Metaxas, D., Medical Image Computing and Computer-Assisted Intervention - MICCAI 2008. Vol. 2. 2013: Springer.
  14. MedlinePlus. Essential Tremor. 2013 [cited 2013; Available from: <http://www.nlm.nih.gov/medlineplus/ency/article/000762.htm>.
  15. Neurology, A.A.o. Update: Treatment of Essential Tremor. 2014 [cited 2014 November 3]; Available from: <https://www.aan.com/Guidelines/home/GetGuidelineContent/493>.
  16. Neurology, A.A.o. Treatment of Essential Tremor. 2014 [cited 2014 November 3]; Available from: <https://www.aan.com/Guidelines/home/GetGuidelineContent/494>.
  17. Princeton University. Essential Tremor. 2013 [cited 2013 October 11]; Available from: [http://www.princeton.edu/~achaney/tmve/wiki100k/docs/Essential\\_tremor.html](http://www.princeton.edu/~achaney/tmve/wiki100k/docs/Essential_tremor.html)
  18. Reiser, M.F., Interventional Magnetic Resonance Imaging, ed. T. Kahn. 2013: Springer.
  19. Sasso, E., et al., Primidone in the long-term treatment of essential tremor: a prospective study with computerized quantitative analysis. *Clin Neuropharmacol*, 1990. 13(1): p. 67-76.
  20. Sperling, S., et al., Focused Ultrasound Thalamotomy Modulates Inhibitory Motor Control in Essential Tremor (P5.245). *Neurology*, 2014. 82(10 Supplement): p. P5.245.
  21. Tarsy, D. Pharmacologic treatment of essential tremor. 2013 June 18, 2013 [cited 2013 October 10]; Available from: [http://www.uptodate.com/contents/pharmacologic-treatment-of-essential-tremor?source=see\\_link](http://www.uptodate.com/contents/pharmacologic-treatment-of-essential-tremor?source=see_link).
  22. Zesiewicz, T.A., et al. Practice parameter: therapies for essential tremor: report of the Quality Standards Subcommittee of the American Academy of Neurology. *Neurology*, 2005. 64(12): p. 2008-20.
  23. Zesiewicz, T.A., et al. Evidence-based guideline update: treatment of essential tremor: report of the Quality Standards subcommittee of the American Academy of Neurology. *Neurology*, 2011. 77(19): p. 1752-5.

#### Disclaimer

This document is for informational purposes only and should not be relied on in the diagnosis and care of individual patients. Medical and Coding/Reimbursement policies do not constitute medical advice, plan preauthorization, certification, an explanation of benefits, or a contract. Members should consult with appropriate healthcare providers to obtain needed medical advice, care, and treatment. Benefits and eligibility are determined before medical guidelines and payment guidelines are applied. Benefits are determined by the member's individual benefit plan that is in effect at the time services are rendered.

The codes for treatments and procedures applicable to this policy are included for informational purposes. Inclusion or exclusion of a procedure, diagnosis or device code(s) does not constitute or imply member coverage or provider reimbursement policy. Please refer to the member's contract benefits in effect at the time of service to determine coverage or non-coverage of these services as it applies to an individual member.

Select Health® makes no representations and accepts no liability with respect to the content of any external information cited or relied upon in this policy. Select Health updates its Coverage Policies regularly, and reserves the right to amend these policies without notice to healthcare providers or Select Health members.

Members may contact Customer Service at the phone number listed on their member identification card to discuss their benefits more specifically. Providers with questions about this Coverage Policy may call Select Health Provider Relations at (801) 442-3692.

No part of this publication may be reproduced, stored in a retrieval system or transmitted, in any form or by any means, electronic, mechanical, photocopying, or otherwise, without permission from Select Health.

"Intermountain Healthcare" and its accompanying logo, the marks of "Select Health" and its accompanying marks are protected and registered trademarks of the provider of this Service and or Intermountain Health Care, Inc., IHC Health Services, Inc., and Select Health, Inc. Also, the content of this Service is proprietary and is protected by copyright. You may access the copyrighted content of this Service only for purposes set forth in these Conditions of Use.

© CPT Only – American Medical Association



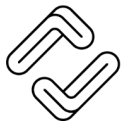

## MAGNETIC RESONANCE (MR) NEUROGRAPHY

Policy # 491

Implementation Date: 10/11/11

Review Dates: 8/15/13, 8/28/14, 8/20/15, 8/25/16, 8/17/17, 7/25/18, 6/10/19, 6/18/20, 6/17/21, 5/19/22, 6/1/23, 6/20/24

Revision Dates: 5/1/12

**Disclaimer:**

1. Policies are subject to change without notice.
2. Policies outline coverage determinations for Select Health Commercial, Select Health Advantage (Medicare/CMS), and Select Health Community Care (Medicaid/CHIP) plans. Refer to the "Policy" section for more information.

### Description

Traditionally, the diagnosis and management of disorders involving peripheral nerves has been undertaken without images of the nerves themselves, relying instead on information derived from the clinical history, physical examination, and electrodiagnostic studies. While radiological methods exist for generating tissue-specific images of bone, blood vessels, lymphatics, abdominal viscera, and the central nervous system, until recently, there has been no reliable method for producing a direct clinical image of a nerve. Ultrasonography and computed tomography, which allow soft tissues to be imaged directly, cannot distinguish structures as small as peripheral nerves from surrounding soft tissues and are useful mainly in detecting mass lesions or other large soft-tissue abnormalities in the region of peripheral nerves. Due to limitations in resolution and conspicuity, conventional MRI using standard body coils cannot be used reliably for directly visualizing most normal-sized peripheral nerves. Thus, the diagnosis and management of disorders involving peripheral nerves traditionally has relied upon information derived from the clinical history, neurological examination, and electrodiagnostic studies, including nerve conduction studies and electromyography (EMG), without images of the nerves themselves.

MR neurography is a new imaging modality, a modification of MRI using special software and hardware upgrades that has been proposed for the diagnosis of peripheral nerve disorders. The development of MR neurography has made possible direct, high-resolution longitudinal and cross-sectional images of peripheral nerves. Specially-designed, phased-array surface coils provide superior resolution of small structures so that normal-sized nerves can be distinguished from surrounding soft tissues, and the internal structure of the nerves can be visualized. Preliminary studies suggest a wide range of indications, including carpal tunnel syndrome, cubital tunnel syndrome or ulnar nerve entrapment at the elbow, cervical radiculopathy, brachial plexopathy or thoracic outlet syndrome, lumbosacral plexopathy, sciatica, traumatic peripheral nerve injuries, peripheral nerve tumors and cysts, or any other condition thought to be due to nerve compression or impingement.

### COMMERCIAL PLAN POLICY AND CHIP (CHILDREN'S HEALTH INSURANCE PROGRAM)

**Select Health does NOT cover magnetic resonance (MR) neurography.** Current evidence is limited and has not yet proven clinical validity for many conditions, nor has the clinical utility been defined. This meets the plan's definition of experimental/investigational.





### Magnetic Resonance (MR) Neurography, continued

#### SELECT HEALTH MEDICARE

Coverage is determined by the Centers for Medicare and Medicaid Services (CMS); if a coverage determination has not been adopted by CMS, and InterQual criteria are not available, the Select Health Commercial policy applies. For the most up-to-date Medicare policies and coverage, please visit their search website <http://www.cms.gov/medicare-coverage-database/overview-and-quick-search.aspx?from2=search1.asp&> or [the manual website](#)

#### SELECT HEALTH COMMUNITY CARE (MEDICAID)

Coverage is determined by the State of Utah Medicaid program; if Utah State Medicaid has no published coverage position and InterQual criteria are not available, the Select Health Commercial criteria will apply. For the most up-to-date Medicaid policies and coverage, please visit their website <http://health.utah.gov/medicaid/manuals/directory.php> or the [Utah Medicaid code Look-Up tool](#)

#### Summary of Medical Information

Filler et al. (2005) prospectively evaluated 239 consecutive patients with sciatica in whom standard diagnosis and treatment had failed to affect improvement. Patients without adequate lumbar spine imaging data obtained within the past 12 months underwent updated spinal radiography and MRI.

When a diagnosis could not be established by inspecting routine spine imaging, patients were referred for lumbar and pelvic soft-tissue MRI and MRN evaluation. Patients in whom physical examination findings and medical history were consistent with piriformis syndrome and in whom MRN did not rule out piriformis syndrome were considered to have probable piriformis syndrome and were referred for open MRI-guided piriformis muscle injection. The authors stated that when piriformis muscle asymmetry alone is used as a criterion to identify individuals with piriformis syndrome, MRN sensitivity was 64% and specificity was 93% in distinguishing patients with piriformis syndrome from those without, who had similar symptoms. With a new diagnosis identified, treatment (i.e., Marcaine injection into the piriformis muscle and piriformis surgery) was then pursued. Authors stated this study demonstrated an indication for MRN in patients with sciatica in whom an obvious spinal origin for this condition is absent. The authors noted that MRN and imaging-guided injection techniques can establish the correct diagnosis and guide management for both pelvic sciatic entrapment and nonstandard lumbar entrapment. The sensitivity of MRN (64%) compared with other MR imaging techniques or other diagnostic imaging modalities is not known, as MRN was not compared with other MR imaging techniques or other diagnostic imaging modalities.

Lewis et al. (2006) conducted a retrospective medical record review of 14 patients with unexplained sciatic distribution pain. In each patient, prior results of MRI of the lumbosacral spine were normal or demonstrated findings that were determined by the clinician to be incompatible with the patient's history and examination. Three other patients with sciatica and normal results on lumbar MRI who were diagnosed as having nonsciatic-related pelvic pathologic features on MRN were used as control subjects.

Results demonstrated focal signal abnormalities within the sciatic nerve in the buttock in almost all patients with unexplained sciatica. The authors stated that results of this study suggest MRN may have the ability to aid in the diagnosis of sciatic nerve entrapment by the piriformis muscle; however, the small sample size and case series from a retrospective medical record review design limits the ability to draw conclusions.

Raphael et al. (2005) performed MRN of the brachial plexus in ten volunteer subjects. Multiple software programs were explored for enhanced display and manipulation of the composite MRIs. Raphael and colleagues developed a frontal slab composite MRN approach. The authors concluded that image processed, three-dimensional, volume-rendered MRN scans, which allow visualization of the entire brachial plexus within a single composite image, have educational value in illustrating the complexity and individual variation of the plexus.

A prospective clinical trial of 30 carpal tunnel syndrome patients (plus eight controls) was conducted to evaluate the clinical, electrophysiological, and MRN findings before and three months after surgery (Cudlip, et al., 2002). The authors stated that MRN in patients with carpal tunnel syndrome demonstrated

### Magnetic Resonance (MR) Neurography, continued

proximal swelling and high signal change in the nerve, together with increased flattening ratios and loss of nerve signal in the distal carpal tunnel. Sagittal images were very effective in precisely demonstrating the site and severity of nerve compression. After surgery, division of the flexor retinaculum could be demonstrated in all cases. The authors concluded that MRN is an effective means of confirming both compression of the median nerve and its successful surgical decompression in patients with carpal tunnel syndrome. They noted that this modality may prove useful in the assessment of unconfirmed or complex cases of carpal tunnel syndrome, both before and after surgery.

Du et al. (2010) retrospectively compared MRN and NCS/EMG in 91 patients with spinal and/or peripheral nerve disorders. MRN was obtained, a median of twelve months after the onset of symptoms. The median interval from onset of symptoms to NCS/EMG was eight months. The most common diagnoses were radiculopathy (in 31% of patients), peripheral neuropathy (19%), and brachial plexopathy (in 12%). Radiculopathies were evaluated most frequently in the cervical and lumbar regions (58% and 38%, respectively). Peripheral mononeuropathies most commonly involved the sciatic nerve (in 61% of patients). Compared to NCS/EMG, MRN was found to give the same information in 29 patients (32%), additional diagnostic information in 41 (45%), less information in 15 (17%), and a different diagnosis in 6 (7%). The authors noted that cases in which MRN provides more diagnostic information than NCS/EMG are important in determining when MRNs can be expected to be helpful. For example, MRN was helpful when traditional MRI and NCS/EMG results were inconclusive, but not helpful, if the time from onset of symptoms was > 1 year.

A Medical Technology Assessment performed in April 2012 identified 1 systematic review and 19 published peer-reviewed studies, which were identified concerning MR neurography of peripheral nerves. Studies date from 2002–2011 and included 5,571 neuroimaging studies.

A Hayes Review from 2002, and last updated in 2007, noted proponents of MR neurography believe that the technology can safely add clinically useful diagnostic information where other testing measures fall short (i.e., nerve conduction studies, neurological examinations and conventional MRI). The group concluded though MR neurography is safe—with no complications have been reported up to the time of the publication of their review—current evidence was insufficient to provide proof that MRN was a useful clinical tool.

Similar to the Hayes review, the peer-reviewed studies identify multiple limitations including validation of statistical validity through multiple studies in similar anatomic regions, and lack of direct comparison to standard diagnostic modalities. Only 2 of the 19 studies evaluated the same disorder, ulnar neuropathy at the elbow. Only 1 paper addressed and championed MRNs use as a preoperative surgical planning tool. In this paper, Filler et al. noted that most of the 50,000 MRN studies they reviewed were ordered by neurosurgeons. This appears to represent its combined influence on diagnostics and surgical planning. The group gives no data comparing MRN to nerve conduction studies or EMG but concludes: "... with the elapsing of 15 years, tens of thousands of imaging studies and thousands of publications, these methods should no longer be considered experimental." Given the heterogeneity of the studies, evidence as to the clinical validity and clinical utility of MR neurography remains inconclusive.

An updated literature search of articles indexed in PubMed since 2015 shows more case series with MRN detecting abnormalities. Examples include conditions such as CMT (Chhabra, 2016), CIDP (Ishikawa, 2016), and diabetic polyneuropathy (Pharm, 2016). These all are cohort and observational studies on patients with known diagnoses. They do not compare MRN to other established diagnostic modalities (or even to routine physical exams and history) with regards to the ability of making a new diagnosis, and thus, do not demonstrate clinical utility of this modality in managing patients.

In summary, based upon available published evidence there appears to be inadequate data regarding the diagnostic performance of MR neurography, in terms of defining the normal range of morphologies able to be effectively studied with this technique, the sensitivity and specificity of identification of abnormalities in comparison to other diagnostic tests, and how the imaging data will affect the management of the individual.

### Magnetic Resonance (MR) Neurography, continued

#### Billing/Coding Information

**Not covered: Investigational/Experimental/Unproven for this indication**

#### CPT CODES

**76498** Unlisted magnetic resonance procedure (e.g., diagnostic, interventional)

#### HCPCS CODES

No specific codes identified

#### Key References

1. Baumer, P, Dombert, T, Staub, F, et al. (2011). Ulnar neuropathy at the elbow: MR neurography—nerve T2 signal increase and caliber. *Radiology* 260.1: 199-206.
2. Bendszus M, Stoll G. (2005). Technology insight: visualizing peripheral nerve injury using MRI. *Nat Clin Pract Neurol*. Nov;1(1):45-53. Review.
3. Bradley, WG. (2008) *Neurology in Clinical Practice*. Butterworth Heinemann Elsevier. Available: <http://www.mdconsult.com/books/page.do?eid=4-u1.0-B978-0-7506-7525-3.50068-6&isbn=978-0-7506-7525-3&sid=1267879582&uniqId=317372443-4#u1.0-B978-0-7506-7525-3.50068-6--cesec24H>. Date Accessed: February 14, 2012.
4. Bromberg, MB. (2012) *Brachial Plexus Syndromes*. September 23, 2011. Up to Date. Available: [Hhttp://www.uptodate.com/contents/brachial-plexus-syndromes?source=search\\_result&search=neurography&selectedTitle=2~2H](http://www.uptodate.com/contents/brachial-plexus-syndromes?source=search_result&search=neurography&selectedTitle=2~2H). Date Accessed: February 14, 2012.
5. Chhabra, A., J. A. Carrino, S. J. Farahani, G. K. Thawait, C. J. Sumner, V. Wadhwa, V. Chaudhary and T. E. Lloyd (2016). "Whole-body MR neurography: Prospective feasibility study in polyneuropathy and Charcot-Marie-Tooth disease." *J Magn Reson Imaging*.
6. Chalian, M, Faridian-Aragh, N, Soldatos, T, et al. (2011). High-resolution 3T MR neurography of suprascapular neuropathy. *Acad Radiol* 18.8: 1049-59.
7. Chhabra, A, Subhawong, TK, Williams, EH, et al. (2011). High-resolution MR neurography: evaluation before repeat tarsal tunnel surgery. *AJR Am J Roentgenol* 197.1: 175-83.
8. Du, R, Auguste, KI, Chin, CT, et al. (2010). Magnetic resonance neurography for the evaluation of peripheral nerve, brachial plexus, and nerve root disorders. *J Neurosurg* 112.2: 362-71.
9. Duman, I, Guvenc, I, Kalyon, TA. (2007). Neuralgic amyotrophy, diagnosed with magnetic resonance neurography in acute stage: a case report and review of the literature. *Neurologist* 13.4: 219-21.
10. Eguchi, Y, Ohtori, S, Yamashita, M, et al. (2010). Clinical applications of diffusion magnetic resonance imaging of the lumbar foraminal nerve root entrapment. *Eur Spine J* 19.11: 1874-82.
11. Eguchi, Y, Ohtori, S, Yamashita, M, et al. (2011). Diffusion-weighted magnetic resonance imaging of symptomatic nerve root of patients with lumbar disk herniation. *Neuroradiology* 53.9: 633-41.
12. Filler AG, Haynes J, Jordan SE, et al. (2005). Sciatica of nondisc origin and piriformis syndrome: diagnosis by magnetic resonance neurography and interventional magnetic resonance imaging with outcome study of resulting treatment. *J Neurosurg Spine*. Feb;2(2):99-115.
13. Filler AG, Kliot M, Howe FA, et al. (1996). Application of magnetic resonance neurography in the evaluation of patients with peripheral nerve pathology. *J Neurosurg*. Aug;85(2):299-309.
14. Filler AG, Maravilla KR, Tsuruda JS. (2004). MR neurography and muscle MR imaging for image diagnosis of disorders affecting the peripheral nerves and musculature. *Neurol Clin*. Aug;22(3):643-82, vi-vii.
15. Filler, A. (2009). Magnetic resonance neurography and diffusion tensor imaging: origins, history, and clinical impact of the first 50,000 cases with an assessment of efficacy and utility in a prospective 5000-patient study group. *Neurosurgery* 65.4 Suppl: A29-43.
16. Grant GA, Goodkin R, Maravilla KR, Kliot M. (2004). MR neurography: diagnostic utility in the surgical treatment of peripheral nerve disorders. *Neuroimaging Clin N Am*. Feb;14(1):115-33.
17. Hiltunen, J, Kirveskari, E, Numminen, J, et al. (2012). Pre- and post-operative diffusion tensor imaging of the median nerve in carpal tunnel syndrome. *Eur Radiol*.
18. Hiltunen, J, Suortti, T, Arvela, S, et al. (2005). Diffusion tensor imaging and tractography of distal peripheral nerves at 3 T. *Clin Neurophysiol* 116.10: 2315-23.
19. Horowitz, SH. (2012) Overview of nerve conduction studies. February 4, 2012. Up to Date. Available: [Hhttp://www.uptodate.com/contents/overview-of-nerve-conduction-studies?source=search\\_result&search=electromyography&selectedTitle=2~150H](http://www.uptodate.com/contents/overview-of-nerve-conduction-studies?source=search_result&search=electromyography&selectedTitle=2~150H). Date Accessed: February 15, 2012.
20. Ishikawa, T., K. Asakura, Y. Mizutani, A. Ueda, K. I. Murate, C. Hikichi, S. Shima, M. Kizawa, M. Komori, K. Murayama, H. Toyama, S. Ito and T. Mutoh (2016). "Magnetic resonance neurography for the evaluation of CIDP." *Muscle Nerve*.
21. Keen, NN, Chin, CT, Engstrom, JW, et al. (2011). Diagnosing ulnar neuropathy at the elbow using magnetic resonance neurography. *Skeletal Radiol*.
22. Mayo Clinic. (2012) *Peripheral Neuropathy*. November 2, 2011. Mayo Clinic. Available: [Hhttp://www.mayoclinic.com/health/peripheral-neuropathy/DS00131/DSECTION=symptomsH](http://www.mayoclinic.com/health/peripheral-neuropathy/DS00131/DSECTION=symptomsH). Date Accessed: March 12, 2012.
23. Medical Technology Directory. (2002). *Magnetic Resonance Neurography*. Winifred S. Hayes, Inc. July 10. Report Archived: January 1, 2008.
24. Merlini, L, Vargas, MI, Anooshiravani, M, et al. (2011). Look for the nerves! MR neurography adds essential diagnostic value to routine MRI in pediatric practice: a pictorial overview. *J Neuroradiol* 38.3: 141-7.
25. National Institute of Neurological Disorders and Stroke. (2012) *Peripheral Neuropathy Fact Sheet*. August 10, 2011. National Institutes of Health. Available: [Hhttp://www.ninds.nih.gov/disorders/peripheralneuropathy/detail\\_peripheralneuropathy.htmH](http://www.ninds.nih.gov/disorders/peripheralneuropathy/detail_peripheralneuropathy.htmH). Date Accessed: March 12, 2012.

### Magnetic Resonance (MR) Neurography, continued

26. Northwestern Memorial Hospital. (2012) Neuralgia. September 28, 2010. Northwestern Memorial Hospital. Available: [Hhttp://encyclopedia.nmh.org/content.aspx?productid=117&pid=1&gid=001407H](http://encyclopedia.nmh.org/content.aspx?productid=117&pid=1&gid=001407H). Date Accessed: February 15, 2012.
27. Pham, M, Sommer, C, Wessig, C, et al. (2010). Magnetic resonance neurography for the diagnosis of extrapelvic sciatic endometriosis. *Fertil Steril* 94.1: 351 e11-4.
28. Pham, M, Oikonomou, D, Baumer, P, et al. (2011). Proximal neuropathic lesions in distal symmetric diabetic polyneuropathy: findings of high-resolution magnetic resonance neurography. *Diabetes Care* 34.3: 721-3.
29. Pham, M, Wessig, C, Brinkhoff, J, et al. (2011). MR neurography of sciatic nerve injection injury. *J Neurol* 258.6: 1120-5.
30. Pham, M., D. Oikonomou, B. Homung, M. Weiler, S. Heiland, P. Baumer, J. Kollmer, P. P. Nawroth and M. Bendszus (2015). "Magnetic resonance neurography detects diabetic neuropathy early and with Proximal Predominance." *Ann Neurol* 78(6): 939-948.
31. RadiologyInfo.org. (2012) MRI of the Body. RadiologyInfo.org. Available: [Hhttp://www.radiologyinfo.org/en/info.cfm?pg=bodymrH](http://www.radiologyinfo.org/en/info.cfm?pg=bodymrH). Date Accessed: February 16, 2012.
32. Smith, AB, Gupta, N, Strober, J, et al. (2008). Magnetic resonance neurography in children with birth-related brachial plexus injury. *Pediatr Radiol* 38.2: 159-63.
33. Terumitsu, M, Seo, K, Matsuzawa, H, et al. (2011). Morphologic evaluation of the inferior alveolar nerve in patients with sensory disorders by high-resolution 3D volume rendering magnetic resonance neurography on a 3.0-T system. *Oral Surg Oral Med Oral Pathol Oral Radiol Endod* 111.1: 95-102.
34. Tsuchiya, K, Honya, K, Yoshida, M, et al. (2008). Demonstration of spinal cord and nerve root abnormalities by diffusion neurography. *J Comput Assist Tomogr* 32.2: 286-90.
35. WebMD. (2012) Electromyogram (EMG) and Nerve Conduction Studies. March 1, 2011. WebMD. Available: [Hhttp://www.webmd.com/brain/electromyogram-emg-and-nerve-conduction-studiesH](http://www.webmd.com/brain/electromyogram-emg-and-nerve-conduction-studiesH). Date Accessed: February 14, 2012.
36. Yu, DK, Cho, YJ, Heo, DH, et al. (2010). Neuroradiologic and neurophysiologic findings of neuralgic amyotrophy. *J Korean Neurosurg Soc* 48.5: 423-8.
37. Zhang, Z, Song, L, Meng, Q, et al. (2009). Morphological analysis in patients with sciatica: a magnetic resonance imaging study using three-dimensional high-resolution diffusion-weighted magnetic resonance neurography techniques. *Spine (Phila Pa 1976)* 34.7: E245-50.
38. Zhou, L, Yousem, DM, Chaudhry, V. (2004). Role of magnetic resonance neurography in brachial plexus lesions. *Muscle Nerve* 30.3: 305-9.

#### Disclaimer

This document is for informational purposes only and should not be relied on in the diagnosis and care of individual patients. Medical and Coding/Reimbursement policies do not constitute medical advice, plan preauthorization, certification, an explanation of benefits, or a contract. Members should consult with appropriate healthcare providers to obtain needed medical advice, care, and treatment. Benefits and eligibility are determined before medical guidelines and payment guidelines are applied. Benefits are determined by the member's individual benefit plan that is in effect at the time services are rendered.

The codes for treatments and procedures applicable to this policy are included for informational purposes. Inclusion or exclusion of a procedure, diagnosis or device code(s) does not constitute or imply member coverage or provider reimbursement policy. Please refer to the member's contract benefits in effect at the time of service to determine coverage or non-coverage of these services as it applies to an individual member.

Select Health® makes no representations and accepts no liability with respect to the content of any external information cited or relied upon in this policy. Select Health updates its Coverage Policies regularly, and reserves the right to amend these policies without notice to healthcare providers or Select Health members.

Members may contact Customer Service at the phone number listed on their member identification card to discuss their benefits more specifically. Providers with questions about this Coverage Policy may call Select Health Provider Relations at (801) 442-3692.

No part of this publication may be reproduced, stored in a retrieval system or transmitted, in any form or by any means, electronic, mechanical, photocopying, or otherwise, without permission from Select Health.

"Intermountain Healthcare" and its accompanying logo, the marks of "Select Health" and its accompanying marks are protected and registered trademarks of the provider of this Service and or Intermountain Health Care, Inc., IHC Health Services, Inc., and Select Health, Inc. Also, the content of this Service is proprietary and is protected by copyright. You may access the copyrighted content of this Service only for purposes set forth in these Conditions of Use.

© CPT Only – American Medical Association



## MEDICAL POLICY

### MRI OF THE BREAST FOR SCREENING AND DIAGNOSTIC PURPOSES

Policy # 267

Implementation Date: 1/13/05

Review Dates: 2/16/06, 12/18/08, 12/17/09, 12/16/10, 12/15/11, 7/18/13, 6/19/14, 6/11/15, 6/16/16, 6/15/17, 7/20/18, 6/10/19, 6/18/20, 6/17/21, 5/19/22, 6/1/23, 6/20/24

Revision Dates: 3/17/07, 6/17/07, 10/29/07

**Disclaimer:**

1. Policies are subject to change without notice.
2. Policies outline coverage determinations for Select Health Commercial, Select Health Advantage (Medicare/CMS), and Select Health Community Care (Medicaid/CHIP) plans. Refer to the "Policy" section for more information.

#### Description

Magnetic resonance imaging (MRI) of the breast can be performed using MR scanners and intravenous MR contrast agents; specialized breast coils are required. MRI computer-aided detection (CAD) systems are also available.

#### COMMERCIAL PLAN POLICY AND CHIP (CHILDREN'S HEALTH INSURANCE PROGRAM)

Application of coverage criteria is dependent upon an individual's benefit coverage at the time of the request.

**A. Select Health covers diagnostic magnetic resonance imaging (MRI) of the breast for members who have had a previous conventional mammogram and/or breast sonogram, in any of the following circumstances where MRI of the breast is expected to affect the patient's clinical management:**

1. To confirm, when necessary, rupture of breast implants in asymptomatic members whose screening ultrasonography shows rupture and whose implants are the result of a covered mastectomy; or
2. To detect implant rupture in symptomatic members whose ultrasonography shows no rupture and whose implants are the result of a covered mastectomy; or
3. To detect local tumor recurrence in breast cancer patients who have undergone mastectomy and breast reconstruction with an implant; or
4. To detect local tumor recurrence in individuals with breast cancer who have radiographically dense breasts or old scar tissue from previous breast surgery that compromises the ability of combined mammography and ultrasonography; or
5. To assess tumor location, size, and extent before and/or after neoadjuvant chemotherapy in persons with locally advanced breast cancer, for determination of eligibility for breast conservation therapy; or
6. To detect the extent of residual cancer in the recently postoperative breast with positive pathological margins after incomplete lumpectomy when the member still desires breast conservation, and local re-excision is planned; or

### MRI of the Breast for Screening and Diagnostic Purposes, continued

7. To localize the site of primary occult breast cancer in individuals with adeno-carcinoma suggestive of breast cancer discovered as axillary node metastasis or distant metastasis without focal findings on physical examination or on mammography/ultrasonography; or
8. To guide localization of breast lesions to perform needle biopsy when suspicious lesions exclusively detected by contrast-enhanced MRI cannot be visualized with mammography or ultrasonography.

#### **B. Select Health covers MRI of the breast as a screening technique for breast cancer in patients who meet one of the following criteria:**

1. Known BRCA1 or BRCA2 mutation in patient or relatives;
2. Pattern of breast cancer history in at least 2 first-degree relatives consistent with a high probability of harboring BRCA mutations, or another hereditary breast cancer;
3. In women 30 years of age and younger, with prior history of radiation therapy in childhood or adolescence to fields encompassing the supraclavicular, mediastinal, axillary, or pulmonary hilar lymph nodes.

#### **C. Select Health does NOT cover MRI of the breast in the following circumstances as these are considered investigational:**

1. To confirm implant rupture in symptomatic individuals whose ultrasonography shows rupture, especially with implants more than 10 years old (ultrasound is sufficient to proceed with removal); or
2. To screen for breast cancer in members with average risk of breast cancer; or
3. To evaluate breasts before biopsy, in an effort to reduce the number of surgical biopsies for benign lesions; or
4. To differentiate benign from malignant breast disease, especially clustered microcalcifications; or
5. To differentiate cysts from solid lesions (ultrasound indicated); or
6. To provide an early prediction of response to breast cancer chemotherapy in guiding choice of chemotherapy regimen; or
7. In women with "dense" breasts, but otherwise are at low/average risk for breast cancer.

#### **SELECT HEALTH MEDICARE**

Coverage is determined by the Centers for Medicare and Medicaid Services (CMS); if a coverage determination has not been adopted by CMS, and InterQual criteria are not available, the Select Health Commercial policy applies. For the most up-to-date Medicare policies and coverage, please visit their search website <http://www.cms.gov/medicare-coverage-database/overview-and-quick-search.aspx?from2=search1.asp&> or [the manual website](#)

#### **SELECT HEALTH COMMUNITY CARE (MEDICAID)**

Coverage is determined by the State of Utah Medicaid program; if Utah State Medicaid has no published coverage position and InterQual criteria are not available, the Select Health Commercial criteria will apply. For the most up-to-date Medicaid policies and coverage, please visit



### MRI of the Breast for Screening and Diagnostic Purposes, continued

their website <http://health.utah.gov/medicaid/manuals/directory.php> or the [Utah Medicaid code Look-Up tool](#)

#### Summary of Medical Information

##### Screening Uses

The policy regarding MRI as a screening tool in high-risk women is based on a 2003 TEC Assessment that offered the following observations and conclusions:

- When applied to high genetic-risk women, the evidence appears to show at least equivalent performance for MRI in terms of sensitivity in detecting breast cancer compared to mammography. In 2 published studies, however, there were only 15 cases of cancer. In both studies, MRI detected 100% of cancer cases, while mammography detected 33%. Recent abstracts show findings consistent with superior sensitivity of MRI and either equivalent or slightly inferior specificity.
- Although direct benefit of MRI screening among this population has not been proven, such a benefit might be inferred by knowledge of the sensitivity and specificity of this test, along with knowledge of the benefits of mammography developed through several lines of evidence including randomized clinical trials.

Kriege and colleagues, in a study published in July 2004, conducted surveillance of 1,952 women, ages 25–70 with a high genetic risk for breast cancer with clinical breast exam every 6 months, annual mammography, and annual dynamic MRI. Results of the imaging studies were blinded. When either mammography or MRI results were suspicious, further investigation with ultrasound, with or without biopsy, was performed. During the 2.9 years follow-up period, the overall detection rate for breast cancer was 9.5 per 1,000 women years at risk. Overall, 32 cancers were found on MRI (22 of these were not visible on mammography) whereas 13 were missed on MRI (8 of the 13 were visible on mammography). In this group of 45 breast cancers, mammography detected 18 tumors (10 were visible on MRI) and missed 27 tumors (including the 22 that were visible on MRI). Overall sensitivity for clinical breast exam, mammography, and MRI was 17.8%, 40%, and 71.1%, respectively. Specificity was 98.1% for clinical breast exam, 95% for mammography, and 89.9% for MRI.

A 2004 TEC Assessment assessed the evidence for MRI of the breast as a screening test for the detection of breast cancer in patients who have breast characteristics limiting the sensitivity of mammography (i.e., dense breasts, implants, scarring after treatment for breast cancer). The assessment offered the following observations and conclusions:

- In patients with or without a prior history of breast cancer, evidence is insufficient to draw conclusions on the effect of adjunctive breast MRI on health outcomes.
- In the average risk population, the incremental effects of adjunctive MRI screening are uncertain.
- When the sensitivity of mammography is limited in patients after breast conservation therapy, there may be improvements in sensitivity with MRI; however, additional prospective studies are needed to confirm this, and to identify the most useful subsets for MRI evaluation given the relatively low incidence of recurrence.

However, compared to mammography, the sensitivity and specificity of breast MRI are not affected by implants, dense breast tissue, or scars from prior breast surgery. MRI can be valuable in these settings if traditional mammography is limited or inadequate. In addition, large population-based studies have documented a subset of young women who are at risk for breast cancer at an early age due to prior lymph node irradiation for lymphoma in childhood or adolescence. It is recommended that these young women begin routine breast cancer screening at a younger age than the average risk population. In young women, generally under the age of 30 years, breast tissue may be dense. It is well documented that the sensitivity of mammography is diminished when imaging dense breast tissue. Therefore, in a population at risk with dense breast tissue breast MRI is the preferred imaging modality.

The policy regarding breast MRI as a technique for detection of a suspected occult breast primary tumor with axillary nodal adenocarcinoma when there is a negative mammography and physical exam is based on a 2004 TEC Assessment that offered the following observations and conclusions:

### MRI of the Breast for Screening and Diagnostic Purposes, continued

- In this small subgroup of patients, the adjunctive use of breast MRI allows patients to avoid the morbidity of mastectomy in a substantial portion of patients (approximately 25%–61%), while the risk of unnecessary biopsy is estimated to be 8%.
- The use of positive MRI findings to guide BCT instead of presumptive mastectomy appears to offer the substantive benefit of breast conservation in true-positive MRI cases.

The policy on MRI to detect breast cancer in the contralateral breast of patients with breast cancer is based on the following evidence:

- There are 5 studies (total n = 564) with a primary focus on screening the contralateral breast in women with breast cancer (8–12). Four of these 5 studies reported a 4%–9% prevalence of cancer in the contralateral breast on MRI, though 1 small study of 17 patients found a much higher prevalence at 24%. Positive predictive value (PPV) was quite variable, ranging from 20%–80%, and specificity ranged from 76%–97%.
- These studies conducted MRI exams at various times before, during and after treatment for breast cancer. Most studies reported that contralateral cancers detected on MRI were not detected by conventional testing; whereas in some cases, MRI was done to evaluate suspicious findings in the contralateral breast.
- Liberman et al. reported the largest study, including 212 subjects who had negative mammograms of the asymptomatic contralateral breast, and found 12 cancers (prevalence=5%) on MRI including 6 DCIS and 6 infiltrating carcinomas. However, the PPV of these findings was only 20%, with a specificity of 76%.
- These studies provide interesting preliminary findings that MRI may be able to detect cancers in the contralateral breast in women who have already been diagnosed with breast cancer; however, the degree of specificity and PPV for MRI in this context are not well established, and additional, prospective, confirmatory studies are necessary to support the use of MRI for screening the contralateral breast.
- An ongoing ACRIN-A6667 trial “MRI Evaluation of the Contralateral Breast in Women with a Recent Diagnosis of Breast Cancer” has enrolled 948 of 1,000 planned subjects as of May 25, 2004, and results are anticipated for release in early 2005.

#### Diagnostic Uses

The policy regarding MRI of the breast as a technique to further characterize otherwise indeterminate or suspicious breast lesions is based in part on TEC Assessments in February 2002 and 2004 that offered the following observations and conclusions:

- The available studies addressed a group of patients who have a lesion of sufficient suspicion to warrant recommendation to undergo biopsy diagnosis. Therefore, the MRI results would be assumed to have an impact on the decision whether to undergo definitive biopsy—considered the gold standard.
- The available evidence did not show that the use of MRI of the breast would improve health outcomes. Considering the relative ease of breast biopsy, the sensitivity of breast MRI would have to be virtually 100% to confidently avoid biopsy. While MRI performs well, it is clear that the sensitivity is not 100%. False negative results tend to occur, particularly in certain subcategories, such as ductal carcinoma in-situ, but invasive carcinomas fail to enhance on MRI, leading to false negative findings as well. The potential harm to health outcomes of failing to diagnose breast cancer or at least delaying the diagnosis is of significant concern. The TEC Assessment concluded that the potential benefit of sparing a fraction of patients from undergoing biopsy does not outweigh the potential harms, considering the current level of diagnostic performance of breast MRI.

The policy regarding MRI of the breast as a preoperative mapping technique to evaluate multicentric disease in patients with clinically localized breast cancer is based on a 2000 TEC Assessment and an update in 2004 that offered the following observations and conclusions:

- Breast MRI is primarily used to identify multicentric breast tumors that have not been detected by conventional testing using mammography, clinical exam, or ultrasound.

### MRI of the Breast for Screening and Diagnostic Purposes, continued

- Multiple studies confirm that MRI of the breast has a better sensitivity and specificity for identifying multicentric and multifocal breast tumors compared to mammography and/or ultrasound. Approximately 2%-15% of patients otherwise eligible for BCT may have multicentric disease seen on MRI.
- In studies that examined the effect of MRI on patient management, MRI led to mastectomy in 13/184 cases (7%), although 2 of these 13 mastectomy cases (15%) were MRI false-positives and did not have multicentric cancer. Preoperative imaging guided surgery (MRI or other) was not universally performed.
- The effect on health outcomes of multicentric disease detected only on MRI has not been firmly established. If MRI information is used to guide mastectomy, then the potential benefit of breast conservation will be decreased. The effects of multicentric disease on locoregional recurrence and survival have not been established after either BCT with whole-breast radiation or modified radical mastectomy.

#### BCT with radiation vs. mastectomy

- Multiple randomized controlled trials using mammography but not MRI for preoperative evaluation comparing outcomes after BCT with radiation or mastectomy have shown no significant difference in survival with follow-up to 20 years.
- Loco-regional recurrence rates during the first 10 years are not significantly different after BCT with radiation or mastectomy. Long-term follow-up reports from 3 trials have noted significantly increased locoregional recurrences after ten to twenty years among women treated with BCT radiation therapy compared with mastectomy. However, it is not known whether these late recurrences relate to failure at the surgical site, failure due to unresected multicentric disease, or development of a new primary tumor.
- BCT with radiation versus BCT without radiation.
- A recently published meta-analysis shows that women who receive BCT without radiation are at greater risk for locoregional recurrence and have a slightly lower survival compared with those who receive radiation after breast-conserving surgery. This provides some evidence linking recurrence and reduced survival and supports the use of radiation after breast-conserving surgery. However, this does not provide evidence that treatment of the breast by surgical resection is any better than treatment with radiation therapy.

#### **Summary**

There is insufficient evidence that modified radical mastectomy would add any benefit compared to breast-conserving therapy plus whole breast radiation with respect to risk of local or distant recurrence or survival of these patients. Information from MRI might change the decision from BCT in favor of mastectomy; however, it is not clear whether by doing so the patient receives a better trade-off of risk and benefit.

The policy on breast MRI for preoperative tumor mapping in patients with locally advanced breast cancer before and after completion of neoadjuvant chemotherapy is based on a 2004 TEC Assessment that offered the following observations and conclusions:

- Compared with conventional methods of evaluating tumor size and extent (i.e., mammography, clinical exam, or ultrasound), MRI of the breast provides an estimation of tumor size and extent that is at least as good as or better than that based on alternatives. Drew and colleagues found MRI to be 100% sensitive and specific for defining residual tumor after chemotherapy. Conversely, mammography achieved 90% sensitivity and 57% specificity (mammography resulted considered equivocal), and clinical exam was only 50% sensitive and 86% specific. Similarly, Partridge and colleagues reported correlation of residual tumor on MRI of 0.89 and clinical exam of 0.60.
- MRI results were well-correlated with results of histopathological assessment (reference standard) with correlation coefficients of 0.72–0.98; however, MRI is not intended as a replacement for histopathological assessment.

### MRI of the Breast for Screening and Diagnostic Purposes, continued

- Using breast MRI instead of conventional methods to guide surgical decision-making regarding the use of BCT versus mastectomy would be at least as beneficial and more frequently lead to the appropriate surgical procedure.

The policy on breast MRI to evaluate response during neoadjuvant chemotherapy in patients with locally advanced breast cancer is based on a 2004 TEC Assessment that offered the following observations and conclusions:

- The most important use of MRI would be to reliably identify patients whose tumors are not responding to neoadjuvant chemotherapy to avoid the added morbidity of continued ineffective chemotherapy. Such chemotherapy may be discontinued or changed to an alternative and potentially effective regimen. MRI would be harmful when it falsely suggests a lack of response and leads to premature discontinuation of effective chemotherapy.
- High negative-predictive value (NPV) (i.e., ability to predict a non-responsive tumor) would be most important in association with high sensitivity for detecting tumor response and high specificity for nonresponsive tumors.
- A total of 6 studies, including a total of 206 patients, performed breast MRI during the course of chemotherapy. MRI outcomes for response to chemotherapy were based either on reduction in tumor size or contrast enhancement.
- Three studies report NPV results of 38%, 83%, and 100%; however, the 2 lower estimates were from prospective studies, while the highest estimate was from a retrospective study.
- The available body of evidence is limited to a few small studies with inconsistencies in outcome measures, reporting, and use of statistical comparisons. Results are not consistent, and there is insufficient evidence to determine whether breast MRI can reliably predict lack of response to neoadjuvant chemotherapy.

The policy on breast MRI to diagnose suspected chest wall involvement in posteriorly located tumors is based on the following evidence:

- Morris and colleagues prospectively studied 19 subjects with posteriorly located breast tumors suspected to involve the pectoralis major muscle based on either mammography or clinical exam. Thirteen of these tumors were thought to be fixed to the chest wall on clinical exam and 12 appeared to have pectoral muscle involvement on mammography. Results of MRI were compared with surgical and pathological findings. The presence of abnormal enhancement within the pectoralis major muscle on MRI was 100% sensitive and 100% specific for identifying the 5 tumors that actually involved the pectoralis major muscle.
- Two other retrospective studies reported 4 cases where MRI was able to determine involvement of the chest wall with 100% accuracy. Given the high level of diagnostic accuracy for MRI as compared with reference standard and conventional alternative techniques, the evidence is considered sufficient to permit conclusions that breast MRI improves net health outcomes.

The policy on breast MRI to evaluate residual tumor after lumpectomy with positive surgical margins is based on the following evidence:

- Seven studies evaluated the diagnostic performance of MRI to determine the presence of residual disease after prior biopsy or lumpectomy. Histopathology on re-excision was used as the reference standard. Most of these studies, including the single prospective study, report poor sensitivity and specificity of MRI for detection of residual disease, and the 2 studies that report more favorable results have methodologic concerns that limit the influence of reported results. Three of these studies were conducted at the same institution and accrued patients during similar time periods so overlap of reported patients exist. The available evidence is not sufficient to permit conclusions whether MRI improves net health outcomes when used to identify the presence and/or extent of residual disease after lumpectomy and prior to re-excision.
- Lee et al. prospectively studied 80 patients eligible for BCT who had close or positive margins on lumpectomy and were scheduled for re-excision lumpectomy. In this study, MRI was 81% sensitive and 70% specific for detection of residual tumor. The finding of extensive tumor on MRI led to mastectomy in 6 patients (7.5%), but it is difficult to determine from the publication what proportion of these cases had false-positive MRI results. Bedrosian et al. retrospectively studied 70 subjects prior to re-excision and found MRI had 57% sensitivity and 60% specificity. MRI

### MRI of the Breast for Screening and Diagnostic Purposes, continued

- prompted wider than initially planned excision in 11 cases, but 10 of these turned out to be false-positive MRI results. Kawashima et al. studied 50 subjects and reported 66% sensitivity and 81% specificity. Orel et al. included 47 patients with questionable or positive margins after biopsy and found that MRI had 54% sensitivity and 62% specificity for residual tumor at the biopsy site. Similarly, sensitivity and specificity were low for identification of residual tumor anywhere in the breast (64% and 58%, respectively). Weinstein et al. reviewed 14 cases of invasive lobular carcinoma that had prior excisional biopsy and found that MRI had 57% sensitivity and 0% specificity for identifying residual disease.
- Frei et al. retrospectively studied 68 patients with positive margins and examined the relationship between when MRI was performed after initial surgery and diagnostic performance of MRI for residual disease. However, this study excluded 3 patients with technically inadequate MRI studies, and has discrepancies in reported results in the publication. Sensitivity of MRI ranged from 89%–95% with slight improvements noted with longer time intervals after initial surgery. Specificity was initially 52% for MRI performed at least 7 days after lumpectomy; whereas, when analysis was restricted to MRI conducted at least 28 days after lumpectomy, the specificity of MRI increased to 75%. Soderstrom and colleagues retrospectively examined 19 patients with various indications for MRI, including 11 patients with close or positive margins after surgery, and found MRI was 100% sensitive and 71% specific for identification of residual tumor. The authors note that MRI overestimated the extent of tumor in 1 patient that was counted as a true-positive in the results.

#### Billing/Coding Information

##### CPT CODES

- 77046** Magnetic resonance imaging, breast, without contrast material; unilateral
- 77047** Magnetic resonance imaging, breast, without contrast material; bilateral
- 77048** Magnetic resonance imaging, breast, without and with contrast material(s), including computer-aided detection (CAD real-time lesion detection, characterization and pharmacokinetic analysis), when performed; unilateral
- 77049** Magnetic resonance imaging, breast, without and with contrast material(s), including computer-aided detection (CAD real-time lesion detection, characterization and pharmacokinetic analysis), when performed; bilateral

##### HCPCS CODES

- C8903** Magnetic resonance imaging with contrast, breast; unilateral
- C8905** Magnetic resonance imaging without contrast followed by with contrast, breast; unilateral
- C8906** Magnetic resonance imaging with contrast, breast; bilateral
- C8908** Magnetic resonance imaging without contrast followed by with contrast, breast; bilateral

#### Key References

1. Akazawa K, Tamaki Y, Taguchi T, et al. "Preoperative evaluation of residual tumor extent by three-dimensional magnetic resonance imaging in breast cancer patients treated with neoadjuvant chemotherapy." *Breast J* 12.2 (2006): 130-7.
2. American Cancer Society. American Cancer Society Guidelines for the Early Detection of Cancer. 2007. Available: <http://www.cancer.org/docroot/ped/content/ped23xacsccancerdetectionguidelines36asp>. Date Accessed: May 16, 2007.
3. Beatty JD, Porter BA. "Contrast-enhanced breast magnetic resonance imaging: the surgical perspective." *Am J Surg* 193.5 (2007): 600-5; discussion 605.
4. Belli P, Costantini M, Malaspina C, Magistrelli A, Latorre G, Bonomo L. "MRI accuracy in residual disease evaluation in breast cancer patients treated with neoadjuvant chemotherapy." *Clin Radiol* 61.11 (2006): 946-53.
5. Blue Cross Blue Shield TEC Assessment. Breast MRI for Detection or Diagnosis of Primary or Recurrent Breast Cancer. 2004. Available: <http://www.bcbs.com/betterknowledge/tec/vols/19/1901.html>. Date Accessed: May 2, 2007.
6. Blue Cross Blue Shield TEC Assessment. Breast MRI for Management of Patients with Locally Advanced Breast Cancer Who Are Being Referred for Neoadjuvant Chemotherapy. 2004.
7. Blue Cross Blue Shield TEC Assessment. Magnetic Resonance Imaging of the Breast for Preoperative Evaluation in Patients with Localized Breast Cancer. 2004. Available: [http://www.bcbs.com/betterknowledge/tec/vols/19/19\\_08.html](http://www.bcbs.com/betterknowledge/tec/vols/19/19_08.html). Date Accessed: May 2, 2007.



### MRI of the Breast for Screening and Diagnostic Purposes, continued

8. Chung A, Saouaf R, Scharre K, Phillips E. "The impact of MRI on the treatment of DCIS." *Am Surg* 71.9 (2005): 705-10.
9. Denis F, Desbiez-Bourcier AV, Chapiron C, Arbion F, Body G, Brunereau L. "Contrast enhanced magnetic resonance imaging underestimates residual disease following neoadjuvant docetaxel based chemotherapy for breast cancer." *Eur J Surg Oncol* 30.10 (2004): 1069-76.
10. Deurloo EE, Klein Zeggelink WF, Teertstra HJ, et al. "Contrast-enhanced MRI in breast cancer patients eligible for breast-conserving therapy: complementary value for subgroups of patients." *Eur Radiol* 16.3 (2006): 692-701.
11. Echevarria JJ, Martin M, Saiz A, et al. "Overall breast density in MR mammography: diagnostic and therapeutic implications in breast cancer." *J Comput Assist Tomogr* 30.1 (2006): 140-7.
12. Elmore JG, Armstrong K, Lehman CD, Fletcher SW. "Screening for breast cancer." *JAMA* 293.10 (2005): 1245-56.
13. Essink-Bot ML, Rijnsburger AJ, van Dooren S, de Koning HJ, Seynaeve C. "Women's acceptance of MRI in breast cancer surveillance because of a familial or genetic predisposition." *Breast* 15.5 (2006): 673-6.
14. Fletcher SW. "Screening for breast cancer." *Up To Date Online* <http://www.utdol.com/application/topic.asp?file=screenpm/3044&type=A&selectedTitle=1~1> (2005).
15. Galinsky D, Kisselgoff D, Sella T, Peretz T, Libson E, Sklair-Levy M. "Effect of breast magnetic resonance imaging on the clinical management of breast cancer." *Isr Med Assoc J* 7.11 (2005): 700-3.
16. Garimella V, Qutob O, Fox JN, et al. "Recurrence rates after DCE-MRI image guided planning for breast-conserving surgery following neoadjuvant chemotherapy for locally advanced breast cancer patients." *Eur J Surg Oncol* 33.2 (2007): 157-61.
17. Griebsch I, Brown J, Boggis C, et al. "Cost-effectiveness of screening with contrast enhanced magnetic resonance imaging vs. X-ray mammography of women at a high familial risk of breast cancer." *Br J Cancer* 95.7 (2006): 801-10.
18. Hayes Directory. Magnetic Resonance Imaging for Breast Cancer Screening in Women at High Risk. 2005. Winifred S. Hayes, Inc. Available: <https://www.hayesinc.com/subscribers/subscriberArticlePDF.pdf?articleId=2230>. Date Accessed: May 1, 2007.
19. Hayes Directory. Magnetic Resonance Imaging for Presurgical Planning for Breast Cancer. 2005. Winifred S. Hayes, Inc. Available: <https://www.hayesinc.com/subscribers/subscriberArticlePDF.pdf?articleId=3664>. Date Accessed: May 1, 2007.
20. Hayes Directory. Magnetic Resonance Imaging for Evaluation of Response to Neoadjuvant Chemotherapy in Breast Cancer. 2005. Winifred S. Hayes, Inc. Available: <https://www.hayesinc.com/subscribers/subscriberArticlePDF.pdf?articleId=3539>. Date Accessed: May 1, 2007.
21. Hollingsworth AB, Stough RG. "Preoperative breast MRI for locoregional staging." *J Okla State Med Assoc* 99.10 (2006): 505-15.
22. [http://seer.cancer.gov/csr/1975\\_2002/results\\_single/sect\\_01\\_table.01.pdf](http://seer.cancer.gov/csr/1975_2002/results_single/sect_01_table.01.pdf).
23. [http://seer.cancer.gov/cgi-bin/csr/1975\\_2002/results.pl?csrpages=24,107](http://seer.cancer.gov/cgi-bin/csr/1975_2002/results.pl?csrpages=24,107)
24. Jinguiji M, Kajiya Y, Kamimura K, et al. "Rim enhancement of breast cancers on contrast-enhanced MR imaging: relationship with prognostic factors." *Breast Cancer* 13.1 (2006): 64-73.
25. Kriege M, Brekelmans CT, Obdeijn IM, et al. "Factors affecting sensitivity and specificity of screening mammography and MRI in women with an inherited risk for breast cancer." *Breast Cancer Res Treat* 100.1 (2006): 109-19.
26. Kriege M, Brekelmans CT, Peterse H, et al. "Tumor characteristics and detection method in the MRISC screening program for the early detection of hereditary breast cancer." *Breast Cancer Res Treat* 102.3 (2007): 357-63.
27. Kubota K, Ogawa Y, Nishioka A, et al. "Diagnostic accuracy of mammography, ultrasonography and magnetic resonance imaging in the detection of intraductal spread of breast cancer following neoadjuvant chemotherapy." *Oncol Rep* 17.4 (2007): 915-8.
28. Kuhl CK, Schrading S, Leutner CC, et al. "Mammography, breast ultrasound, and magnetic resonance imaging for surveillance of women at high familial risk for breast cancer." *J Clin Oncol* 23.33 (2005): 8469-76.
29. Kwong MS, Chung GG, Horvath LJ, et al. "Postchemotherapy MRI overestimates residual disease compared with histopathology in responders to neoadjuvant therapy for locally advanced breast cancer." *Cancer J* 12.3 (2006): 212-21.
30. Leach MO, Boggis CR, Dixon AK, et al. "Screening with magnetic resonance imaging and mammography of a UK population at high familial risk of breast cancer: a prospective multicentre cohort study (MARIBS)." *Lancet* 365.9473 (2005): 1769-78.
31. Lehman CD, Gatsonis C, Kuhl CK, et al. "MRI evaluation of the contralateral breast in women with recently diagnosed breast cancer." *N Engl J Med* 356.13 (2007): 1295-303.
32. Lehman CD, Blume JD, Weatherall P, et al. "Screening women at high risk for breast cancer with mammography and magnetic resonance imaging." *Cancer* 103.9 (2005): 1898.
33. Lehman CD, Blume JD, Thickman D, et al. "Added cancer yield of MRI in screening the contralateral breast of women recently diagnosed with breast cancer: results from the International Breast Magnetic Resonance Consortium (IBMC) trial." *J Surg Oncol* 92.1 (2005): 9-15; discussion 15-6.
34. Manton DJ, Chaturvedi A, Hubbard A, et al. "Neoadjuvant chemotherapy in breast cancer: early response prediction with quantitative MR imaging and spectroscopy." *Br J Cancer* 94.3 (2006): 427-35.
35. Marklund M, Moller JM, Burchard AJ, et al. "Is 0.6T magnetic resonance mammography adequate in the detection of breast cancer?" *Acta Radiol* 47.5 (2006): 446-53.
36. McMahon K, Medoro L, Kennedy D. "Breast magnetic resonance imaging: an essential role in malignant axillary lymphadenopathy of unknown origin." *Australas Radiol* 49.5 (2005): 382-9.
37. Nagashima T, Sakakibara M, Nakamura R, et al. "Dynamic enhanced MRI predicts chemosensitivity in breast cancer patients." *Eur J Radiol* 60.2 (2006): 270-4.
38. National Cancer Institute. "Breast cancer (PDQ®): screening." <http://www.cancer.gov/cancertopics/pdq/screening/breast/HealthProfessional> (2005).
39. Nystrom L, Andersson I, Bjurstam N, Frisell J, Nordenskjold B, Rutqvist LE. "Long-term effects of mammography screening: updated overview of the Swedish randomised trials." *Lancet* 359.9310 (2002): 909-19.
40. Padhani AR, Hayes C, Assersohn L, et al. "Prediction of clinicopathologic response of breast cancer to primary chemotherapy at contrast-enhanced MR imaging: initial clinical results." *Radiology* 239.2 (2006): 361-74.
41. Pickles MD, Lowry M, Manton DJ, Gibbs P, Turnbull LW. "Role of dynamic contrast enhanced MRI in monitoring early response of locally advanced breast cancer to neoadjuvant chemotherapy." *Breast Cancer Res Treat* 91.1 (2005): 1-10.
42. Plevritis SK, Kurian AW, Sigal BM, et al. "Cost-effectiveness of screening BRCA1/2 mutation carriers with breast magnetic resonance imaging." *JAMA* 295.20 (2006): 2374-84.
43. Port ER, Park A, Borgen PI, Morris E, Montgomery LL. "Results of MRI Screening for Breast Cancer in High-Risk Patients with LCIS and Atypical Hyperplasia." *Ann Surg Oncol* 14.3 (2007): 1051-7.



### MRI of the Breast for Screening and Diagnostic Purposes, continued

44. Rubinstein WS, Latimer JJ, Sumkin JH, Huerbin M, Grant SG, Vogel VG. "Prospective screening study of 0.5 Tesla dedicated magnetic resonance imaging for the detection of breast cancer in young, high-risk women." *BMC Womens Health* 6 (2006): 10.
45. Sardanelli F, Podo F, D'Agnolo G, et al. "Multicenter comparative multimodality surveillance of women at genetic-familial high risk for breast cancer (HIBCRIT study): interim results." *Radiology* 242.3 (2007): 698-715.
46. Schmutzler RK, Rhiem K, Breuer P, et al. "Outcome of a structured surveillance programme in women with a familial predisposition for breast cancer." *Eur J Cancer Prev* 15.6 (2006): 483-9.
47. Schott AF, Roubidoux MA, Helvie MA, et al. "Clinical and radiologic assessments to predict breast cancer pathologic complete response to neoadjuvant chemotherapy." *Breast Cancer Res Treat* 92.3 (2005): 231-8.
48. Sim LS, Hendriks JH, Bult P, Fook-Chong SM. "US correlation for MRI-detected breast lesions in women with familial risk of breast cancer." *Clin Radiol* 60.7 (2005): 801-6.
49. Trecate G, Vergnaghi D, Manoukian S, et al. "MRI in the early detection of breast cancer in women with high genetic risk." *Tumori* 92.6 (2006): 517-23.
50. Tuncbilek N, Karakas HM, Okten OO. "Dynamic magnetic resonance imaging in determining histopathological prognostic factors of invasive breast cancers." *Eur J Radiol* 53.2 (2005): 199-205.
51. Upponi SS, Warren RM. "The diagnostic impact of contrast-enhanced MRI in management of breast disease." *Breast* 15.6 (2006): 736-43.
52. Wright H, Listinsky J, Rim A, et al. "Magnetic resonance imaging as a diagnostic tool for breast cancer in premenopausal women." *Am J Surg* 190.4 (2005): 572-5.
53. Yeh E, Slanetz P, Kopans DB, et al. "Prospective comparison of mammography, sonography, and MRI in patients undergoing neoadjuvant chemotherapy for palpable breast cancer." *AJR Am J Roentgenol* 184.3 (2005): 868-77.

#### Disclaimer

This document is for informational purposes only and should not be relied on in the diagnosis and care of individual patients. Medical and Coding/Reimbursement policies do not constitute medical advice, plan preauthorization, certification, an explanation of benefits, or a contract. Members should consult with appropriate healthcare providers to obtain needed medical advice, care, and treatment. Benefits and eligibility are determined before medical guidelines and payment guidelines are applied. Benefits are determined by the member's individual benefit plan that is in effect at the time services are rendered.

The codes for treatments and procedures applicable to this policy are included for informational purposes. Inclusion or exclusion of a procedure, diagnosis or device code(s) does not constitute or imply member coverage or provider reimbursement policy. Please refer to the member's contract benefits in effect at the time of service to determine coverage or non-coverage of these services as it applies to an individual member.

Select Health® makes no representations and accepts no liability with respect to the content of any external information cited or relied upon in this policy. Select Health updates its Coverage Policies regularly, and reserves the right to amend these policies without notice to healthcare providers or Select Health members.

Members may contact Customer Service at the phone number listed on their member identification card to discuss their benefits more specifically. Providers with questions about this Coverage Policy may call Select Health Provider Relations at (801) 442-3692.

No part of this publication may be reproduced, stored in a retrieval system or transmitted, in any form or by any means, electronic, mechanical, photocopying, or otherwise, without permission from Select Health.

"Intermountain Healthcare" and its accompanying logo, the marks of "Select Health" and its accompanying marks are protected and registered trademarks of the provider of this Service and or Intermountain Health Care, Inc., IHC Health Services, Inc., and Select Health, Inc. Also, the content of this Service is proprietary and is protected by copyright. You may access the copyrighted content of this Service only for purposes set forth in these Conditions of Use.

© CPT Only – American Medical Association



## MR GUIDED FOCUSED ULTRASOUND (MRgFUS) ABLATION OF UTERINE FIBROIDS

Policy # 280

Implementation Date: 8/15/05

Review Dates: 8/1/06, 8/23/07, 6/11/09, 6/17/10, 8/16/11, 8/16/12, 6/19/14, 6/11/15, 6/16/16, 6/15/17, 9/19/18, 8/8/19, 8/20/20, 8/19/21, 7/14/22, 8/18/23, 8/29/24

Revision Dates: 7/14/08

**Disclaimer:**

1. Policies are subject to change without notice.
2. Policies outline coverage determinations for Select Health Commercial, Select Health Advantage (Medicare/CMS), and Select Health Community Care (Medicaid/CHIP) plans. Refer to the "Policy" section for more information.

### Description

Uterine leiomyomas (i.e., fibroids or myomas) are benign tumors arising from the smooth muscle cells of the uterus. Most women with symptomatic fibroids are in their 30s or 40s. Fibroids are clinically apparent in approximately 25% of reproductive age women and noted on pathological examination in approximately 80% of surgically excised uteri. Relief of symptoms related to fibroids usually occurs at the time of menopause, when menstrual cyclicity and steroid hormone levels wane.

Multiple therapies currently exist to treat symptomatic uterine fibroids. Hysterectomy is the standard, permanent treatment for women who have symptomatic uterine fibroids and who do not want to retain their uterus. Myomectomy, another surgical treatment for fibroids, involves the removal of individual fibroids, while leaving the uterus in place. Several less invasive treatments are available to treat the symptoms of pressure or heavy bleeding, including uterine fibroid embolization (UFE), endometrial ablation, laparoscopic guided radiofrequency ablation, and drug therapy.

One method approved for the treatment of symptomatic uterine fibroids involves focused ultrasound energy to shrink/destroy the fibroids. The ExAblate 2000 uses magnetic resonance guidance to focus the ultrasound (MRgFUS) waves/energy in a manner similar to how a magnifying glass focuses light. The ultrasound waves are directed from a transducer (a device that converts electrical energy into ultrasound energy) into a small focal volume. During treatment, the beam of focused ultrasound energy penetrates through soft tissue and produces well defined regions of protein denaturation, irreversible cell damage, and coagulative necrosis, at specific target locations. A single exposure of focused ultrasound energy is called a "sonication." Multiple sonications are necessary to ablate the targeted tissue. Tight focusing is designed to limit the ablation to the targeted location.

Prior to the treatment, anatomical MR images, capable of showing the tumor and surrounding organs, are used to position the patient and plan the treatment. As the treatment is performed, the MR thermal mapping system displays the relative tissue temperature as a color map superimposed on an anatomical MR image. This allows the physician to observe temperature changes inside the body in real time during treatment. Based on these observed temperature changes, the physician can adjust treatment parameters accordingly to ensure safe and effective thermal ablation. Following the treatment, anatomical MR images are used to evaluate treatment outcome. T1 weighted images with Gadolinium contrast agent is often used to determine which regions have become ablated.

Each exposure of focused ultrasound, or "sonication," ablates a volume in the tumor of about 6x6x20 mm. Therefore, multiple sonications are usually required to ablate an entire fibroid, and the time required for a treatment depends on the tumor size. Treatments usually do not last longer than three hours, and multiple treatments may be required for large tumors.



### MR Guided Focused Ultrasound (MRgFUS) Ablation of Uterine Fibroids, continued

#### COMMERCIAL PLAN POLICY AND CHIP (CHILDREN'S HEALTH INSURANCE PROGRAM)

**Select Health does NOT cover MRI guided ultrasound ablation of uterine fibroids.** The published literature is limited and fails to answer questions regarding long-term efficacy and safety of this therapy. This meets the plan's definition of experimental/investigational.

#### SELECT HEALTH MEDICARE

**Coverage is determined by the Centers for Medicare and Medicaid Services (CMS); if a coverage determination has not been adopted by CMS, and InterQual criteria are not available, the Select Health Commercial policy applies.** For the most up-to-date Medicare policies and coverage, please visit their search website <http://www.cms.gov/medicare-coverage-database/overview-and-quick-search.aspx?from2=search1.asp&> or [the manual website](#)

#### SELECT HEALTH COMMUNITY CARE (MEDICAID)

**Coverage is determined by the State of Utah Medicaid program; if Utah State Medicaid has no published coverage position and InterQual criteria are not available, the Select Health Commercial criteria will apply.** For the most up-to-date Medicaid policies and coverage, please visit their website <http://health.utah.gov/medicaid/manuals/directory.php> or the [Utah Medicaid code Look-Up tool](#)

#### Summary of Medical Information

Seventeen studies met criteria and multiple systematic reviews have been published. These studies are characterized by primarily prospective or retrospective cohort evaluations of women who underwent MRI guided ultrasound for symptomatic uterine fibroids. These studies mainly conclude that the procedure is effective in reducing fibroid volume and the severity of fibroid symptoms. For example, in 108 procedures evaluated by Hindley, et al. 79% of women reported improvement in fibroid symptoms at 6 months despite a mean reduction in fibroid volume of only 13.5%. Of 166 women followed by Fennessy, et al. who were treated with 2 different MRgFUS protocols, 79.2% of evaluable patients had a 10-point or greater symptom improvement at 3 months after treatment, which was sustained in 79.2% of patients at 6 months and in 78% of patients at 12 months. NPV was  $59.4 \text{ cm}^3 \pm 65.1$  in the original protocol group and  $131.6 \text{ cm}^3 \pm 138.1$  in the modified protocol group. When the NPV was calculated as a percentage of the total fibroid volume load, it was  $16.65\% \pm 16.1$  ( $n = 88$ ) in the original protocol group and significantly increased to  $25.79\% \pm 21.8$  ( $n = 44$ ) in the modified protocol group ( $p < .001$ , two-tailed t test). No serious adverse events were reported.

Stewart, et al.'s, 2007 evaluation of 359 women was the largest trial located for this review. This prospective study followed patients for 24 months, finding a statistical improvement in fibroid symptom severity compared with baseline. The authors also reported a statistical reduction in the number of women seeking further treatment for fibroids in women in the high non-perfused volume group. Mean shrinkage and non-perfused volume are significantly above 0 at 6 months in the high non-perfused group. For women with minimal treatment, however, risk for repeat treatments is high.

Zowall, et al., analyzed the cost-effectiveness of MRgFUS compared with current practice comprising UAE, myomectomy, and hysterectomy. The Markov model was based on a U.K. population, and National Health Service cost parameters. In the base case, the model started at age 39 and followed women until age 56. The model assumed no clinical or cost differences between treatments after menopause and a distribution across the three standard treatments: 25% to UAE, 25% to myomectomy, and 50% to hysterectomy. All outcomes, except quality of life, were tracked in cycles; for the initial procedures over 6 and 12 months, and yearly thereafter. Quality- of-life estimates were calculated monthly within the first year following the procedure and annually thereafter.

Of the many systematic reviews on the topic, the most recent technology review was a Blue Cross Blue Shield TEC completed in 2007. This review evaluated health outcomes from MRI guided ultrasound for uterine fibroids. The review concluded that the available evidence was insufficient to permit conclusions regarding the effect of the procedure on health outcomes. The report noted that the relatively few studies

### MR Guided Focused Ultrasound (MRgFUS) Ablation of Uterine Fibroids, continued

on the technique considering the prevalence of uterine fibroids in the population raised concerns about the validity and reliability of published findings. The report further noted insufficient follow-up periods to permit measurement of regrowth rates for treated fibroids. The data are also insufficient to permit comparisons with established treatment alternatives such as hysterectomy.

In summary, available evidence suggests that MRgFUS may help to relieve pain and improve quality of life in women with uterine fibroids. However, small sample sizes, a lack of randomized and/or comparative trials with standard alternatives, and brief follow-up periods limit conclusions about the relative effectiveness of the procedure and its long-term safety and durability. Comparative studies assessing outcomes compared to hysterectomy and myomectomy are also lacking as are comparative long-term cost-effectiveness studies. Further research is needed to address this missing evidence in the literature.

A literature review performed in June 2010 did not identify randomized controlled studies in the literature where MRgFUS is compared to other accepted treatment for uterine fibroids, namely hysterectomy, myomectomy, or uterine artery embolization. However, there are some ongoing randomized controlled trials in progress. Until results of these and other studies become available and until more data is available regarding the safety and efficacy of MRgFUS, this technology remains investigational/experimental.

A literature review completed in 2014 found no new studies on this modality for the treatment of uterine fibroids. There remain no long-term prospective, controlled studies comparing any of the focused ultrasound ablation techniques with hysterectomy, myomectomy, or uterine artery embolization. And, to date, ACOG has still not given an official opinion on the treatment of uterine fibroids with MRgFUS.

A literature review completed in 2017 identified a recent evidence-based analysis by Pron, et al. (2015), which concluded: "The lack of comparative evidence between MRgHIFU and other, more established uterine-preserving treatments limits informed decision making among treatment options." Another small study in 2016 (Jacoby, et al.) could not find a significant difference between the procedure and placebo as it related to the patient rated quality-of-life outcome.

#### Billing/Coding Information

##### CPT CODES

***Not covered: Investigational/Experimental/Unproven for this indication***

- |              |  |
|--------------|--|
| <b>0071T</b> | Focused ultrasound ablation of uterine leiomyomata, including MR guidance; total leiomyomata volume less than 200 cc of tissue           |
| <b>0072T</b> | Focused ultrasound ablation of uterine leiomyomata, including MR guidance; total leiomyomata volume greater or equal to 200 cc of tissue |

##### HCPCS CODES

No specific codes identified

#### Key References

1. Agency for Healthcare Research and Quality (AHRQ). Management of Uterine Fibroids: An Update of the Evidence. 2007. Available: <http://www.ahrq.gov/clinic/tp/uteruptp.htm>. Date Accessed: May 13, 2008.
2. Alert - Technology Assessment Brief. Exablate® 2000 System for Ablation of Uterine Fibroids. 2005. Winifred S. Hayes. Date Accessed: May 13, 2008.
3. Arleo EK, Khilnani NM, Ng A, Min RJ. "Features influencing patient selection for fibroid treatment with magnetic resonance-guided focused ultrasound." J Vasc Interv Radiol 18.5 (2007): 681-5.
4. Chen S. MRI-guided focused ultrasound for the treatment of uterine fibroids [Issues in emerging health technologies issue 70]. Ottawa: Canadian Coordinating Office for Health Technology Assessment; 2005.
5. Chudnoff, S. G., et al. (2013). "Outpatient procedure for the treatment and relief of symptomatic uterine myomas." Obstet Gynecol 121(5): 1075-1082.
6. Fennessy FM, Tempany CM, McDannold NJ, et al. "Uterine leiomyomas: MR imaging-guided focused ultrasound surgery—results of different treatment protocols." Radiology 243.3 (2007): 885-93.
7. Food and Drug Administration. New Device Approval-ExAblate® 2000 System - P040003. 2004. Available: <http://www.fda.gov/cdrh/mda/docs/p040003.html>. Date Accessed: May 13, 2008.
8. Food and Drug Administration. Summary of Safety and Effectiveness Data-ExAblate. 2004. Available: <http://www.fda.gov/cdrh/PDF4/p040003b.pdf>. Date Accessed: May 13, 2008.

### MR Guided Focused Ultrasound (MRgFUS) Ablation of Uterine Fibroids, continued

9. Funaki K, Fukunishi H, Funaki T, Kawakami C. "Mid-term outcome of magnetic resonance-guided focused ultrasound surgery for uterine myomas: from six to twelve months after volume reduction." *J Minim Invasive Gynecol* 14.5 (2007): 616-21.
10. Funaki K, Fukunishi H, Funaki T, Sawada K, Kaji Y, Maruo T. "Magnetic resonance-guided focused ultrasound surgery for uterine fibroids: relationship between the therapeutic effects and signal intensity of preexisting T2-weighted magnetic resonance images." *Am J Obstet Gynecol* 196.2 (2007): 184 e1-6.
11. Funaki K, Sawada K, Maeda F, Nagai S. "Subjective effect of magnetic resonance-guided focused ultrasound surgery for uterine fibroids." *J Obstet Gynaecol Res* 33.6 (2007): 834-9.
12. Hindley J, Gedroyc WM, Regan L, et al. "MRI guidance of focused ultrasound therapy of uterine fibroids: early results." *AJR Am J Roentgenol* 183.6 (2004): 1713-9.
13. Hindley, Jonathan, et al. MRI Guidance of Focused Ultrasound Therapy of Uterine Fibroids: Early Results *AJR* 2004; 183:1713-1719.
14. Inbar Y, Rabinovici J, Itzhak Y. MR-Guided High-Focused Ultrasound Treatment of Uterine Fibroids-Reduction in Fibroid Size and Clinical Improvement. Poster presentation at ISMRM 2002
15. Jacobs MA, Herskovits EH, Kim HS. Uterine Fibroids: Diffusion-weighted MR Imaging for Monitoring Therapy with Focused Ultrasound Surgery—Preliminary Study. *Radiology*. 2005 Jul;236(1):196-203.
16. Jacoby, V. L., M. P. Kohi, L. Poder, A. Jacoby, J. Lager, M. Schembri, V. Rieke, D. Grady, E. Vittinghoff and F. V. Coakley (2016). "PROMiSe trial: a pilot, randomized, placebo-controlled trial of magnetic resonance guided focused ultrasound for uterine fibroids." *Fertil Steril* 105(3): 773-780.
17. Kim H. Non-Invasive MRI-guided Focused Ultrasound Surgery in the Treatment of Uterine Fibroids: Johns Hopkins Experience Poster Presentation at RSNA 2003
18. Laughlin SK and Stewart EA. (2011). Uterine leiomyomas: individualizing the approach to a heterogeneous condition. *Obstet Gynecol*. Feb; 117(2 Pt 1): 396-403.
19. McDannold N, Tempany CM, Fennessy FM, et al. "Uterine leiomyomas: MR imaging-based thermometry and thermal dosimetry during focused ultrasound thermal ablation." *Radiology* 240.1 (2006): 263-72.
20. Morita Y, Ito N, Hikida H, Takeuchi S, Nakamura K, Ohashi H. "Non-invasive magnetic resonance imaging-guided focused ultrasound treatment for uterine fibroids - early experience." *Eur J Obstet Gynecol Reprod Biol* (2007).
21. National Institute for Clinical Excellence (NICE). Magnetic resonance image-guided percutaneous laser ablation for uterine fibroids, guidance. 2005. Available: <http://www.nice.org.uk/guidance/index.jsp?action=download&o=35875>. Date Accessed: May 13, 2008.
22. Peuhkurinen, K. (1989). "[Myocardial reperfusion—a double-edged sword?]." *Duodecim* 105(9): 822-830.
23. Pron, G. (2015). "Magnetic Resonance-Guided High-Intensity Focused Ultrasound (MRgHIFU) Treatment of Symptomatic Uterine Fibroids: An Evidence-Based Analysis." *Ont Health Technol Assess Ser* 15(4): 1-86.
24. Rabinovici J, Inbar Y, Revel A, et al. "Clinical improvement and shrinkage of uterine fibroids after thermal ablation by magnetic resonance-guided focused ultrasound surgery." *Ultrasound Obstet Gynecol* 30.5 (2007): 771-7.
25. Smart O, Hindley J, Regan L, Gedroyc W. MR Guided Focused Ultrasound in the Treatment of Uterine Fibroids UK Radiological Congress, Manchester, 6th 6/2004
26. Smart OC, Hindley JT, Regan L, Gedroyc WM. "Magnetic resonance guided focused ultrasound surgery of uterine fibroids—the tissue effects of GnRH agonist pre-treatment." *Eur J Radiol* 59.2 (2006): 163-7.
27. So MJ, Fennessy FM, Zou KH, et al. "Does the phase of menstrual cycle affect MR-guided focused ultrasound surgery of uterine leiomyomas?" *Eur J Radiol* 59.2 (2006): 203-7.
28. Stewart EA, Gedroyc WM, Tempany CM, et al. "Focused ultrasound treatment of uterine fibroid tumors: safety and feasibility of a noninvasive thermoablative technique." *Am J Obstet Gynecol* 189.1 (2003): 48-54.
29. Stewart EA, Gedroyc WM, Tempany CM, Quade BJ, Inbar Y, Ehrenstein T, Shushan A, Hindley JT, Goldin RD, David M, Sklar M, Rabinovici J. Focused ultrasound treatment of uterine fibroid tumors: safety and feasibility of a noninvasive thermoablative technique. *Am J Obstet Gynecol*. 2003 Jul;189(1):48-54.
30. Stewart EA, Gostout B, Rabinovici J, Kim HS, Regan L, Tempany CM. "Sustained relief of leiomyoma symptoms by using focused ultrasound surgery." *Obstet Gynecol* 110.2 Pt 1 (2007): 279-87.
31. Stewart EA, Rabinovici J, Tempany CM, et al. "Clinical outcomes of focused ultrasound surgery for the treatment of uterine fibroids." *Fertil Steril* 85.1 (2006): 22-9.
32. Stewart EA. Overview of treatment of uterine leiomyomas. 2008. UpToDate. Available: [http://www.utdol.com/online/content/topic.do?topicKey=gen\\_gyne/5711&selectedTitle=2~117&source=search\\_result](http://www.utdol.com/online/content/topic.do?topicKey=gen_gyne/5711&selectedTitle=2~117&source=search_result). Date Accessed: May 13, 2008.
33. Technology Evaluation Center. Magnetic Resonance-Guided Focused Ultrasound Therapy for Symptomatic Uterine Fibroids. 2005. BlueCross BlueShield Association. Available: [http://www.bcbs.com/blueresources/tec/vols/20/20\\_10.html](http://www.bcbs.com/blueresources/tec/vols/20/20_10.html). Date Accessed: May 13, 2008.
34. Tempany CM, Stewart EA, McDannold N, Quade BJ, Jolesz FA, Hynynen K. "MR imaging-guided focused ultrasound surgery of uterine leiomyomas: a feasibility study." *Radiology* 226.3 (2003): 897-905.
35. Zowall H, Cairns JA, Brewer C, Lamping DL, Gedroyc WM, Regan L. "Cost-effectiveness of magnetic resonance-guided focused ultrasound surgery for treatment of uterine fibroids." *BJOG* 115.5 (2008): 653-62.

#### Disclaimer

This document is for informational purposes only and should not be relied on in the diagnosis and care of individual patients. Medical and Coding/Reimbursement policies do not constitute medical advice, plan preauthorization, certification, an explanation of benefits, or a contract. Members should consult with appropriate healthcare providers to obtain needed medical advice, care, and treatment. Benefits and eligibility are determined before medical guidelines and payment guidelines are applied. Benefits are determined by the member's individual benefit plan that is in effect at the time services are rendered.

The codes for treatments and procedures applicable to this policy are included for informational purposes. Inclusion or exclusion of a procedure, diagnosis or device code(s) does not constitute or imply member coverage or provider reimbursement policy. Please refer to the member's contract benefits in effect at the time of service to determine coverage or non-coverage of these services as it applies to an individual member.

### MR Guided Focused Ultrasound (MRgFUS) Ablation of Uterine Fibroids, continued

Select Health® makes no representations and accepts no liability with respect to the content of any external information cited or relied upon in this policy. Select Health updates its Coverage Policies regularly, and reserves the right to amend these policies without notice to healthcare providers or Select Health members.

Members may contact Customer Service at the phone number listed on their member identification card to discuss their benefits more specifically. Providers with questions about this Coverage Policy may call Select Health Provider Relations at (801) 442-3692.

No part of this publication may be reproduced, stored in a retrieval system or transmitted, in any form or by any means, electronic, mechanical, photocopying, or otherwise, without permission from Select Health.

"Intermountain Healthcare" and its accompanying logo, the marks of "Select Health" and its accompanying marks are protected and registered trademarks of the provider of this Service and or Intermountain Health Care, Inc., IHC Health Services, Inc., and Select Health, Inc. Also, the content of this Service is proprietary and is protected by copyright. You may access the copyrighted content of this Service only for purposes set forth in these Conditions of Use.

© CPT Only – American Medical Association





## PET SCANS IN THE EVALUATION OF ALZHEIMER'S DISEASE AND OTHER DEMENTIAS

Policy # 264

Implementation Date: 2/17/05

Review Dates: 1/23/06, 10/18/07, 10/23/08, 10/22/09, 5/19/11, 6/21/12, 6/20/13, 4/17/14, 4/14/16, 4/27/17, 6/21/18, 4/14/19, 4/15/20, 4/15/21, 3/18/22, 4/20/23, 4/19/24, 4/7/25

Revision Dates: 10/31/06, 5/10/16, 5/29/25

**Disclaimer:**

1. Policies are subject to change without notice.
2. Policies outline coverage determinations for Select Health Commercial, Select Health Medicare (CMS), and Select Health Community Care (Medicaid) plans. Refer to the "Policy" section for more information.

### Description

Dementia is a disorder that is characterized by impairment of memory and at least one other cognitive domain (aphasia, apraxia, agnosia, executive function). The term dementia does not imply a specific cause or pathologic process. Clinically, multiple types of dementia are described. These include Alzheimer's disease (AD), vascular dementia, dementia with Lewy Bodies, and frontotemporal lobe dementia. Each dementia type has distinctive characteristics which suggest a clinical diagnosis of the condition. However, in many patients with dementia, the clinical manifestations can be obscure, causing a lack of clarity in the diagnosis as to the clinical type of dementia. Determining the dementia type assists in optimizing the therapeutic approach, avoiding certain medications of little or no effectiveness in some dementia types, and also, helping to allow accurate prognostication of the clinical course so that the patient and family can adequately prepare for future events.

Positron emission tomography (PET) is a minimally invasive diagnostic imaging procedure used to evaluate glucose metabolism in dementia. This procedure begins with injection into the patient of 2- [F-18] fluoro-D-glucose (FDG), which is a radioactive tracer substance (radionuclide) that emits sub-atomic particles, known as positrons, as it decays. The operator then utilizes a positron camera (tomography) that measures the decay of the FDG radioisotopes in the patient. The rate of FDG decay provides biochemical information on glucose metabolism of the tissue being studied. The utility of FDG-PET in imaging relates to the ability to differentiate abnormalities based on metabolic function. The test involves the qualitative visual interpretation of the scan images where metabolically active areas of the body "light up" on an FDG-PET scan, more so than less active areas.

Functional neuroimaging, such as FDG-PET, has been proposed for the evaluation of elderly patients who may have early dementia and for whom the differential diagnosis includes one or more kinds of neurodegenerative diseases. FDG-PET may be able to diagnose AD by identifying anatomical patterns of brain hypometabolism, which typically occur bilaterally in the temporal and parietal lobes. FDG-PET scans typical of AD may be differentiated by visual inspection from scans suggestive of vascular dementia (asymmetric and focal abnormalities) and scans indicative of FTD (marked hypometabolism of frontal or temporal lobes with sparing of parietal lobes). An accurate distinction, for instance between AD and FTD, may prove helpful inpatient management given the variation during these 2 diseases.

Amyvid is FDA approved for PET imaging of the brain to estimate beta-amyloid neuritic plaque density in adult patients with cognitive impairment who are being evaluated for AD and other causes of cognitive decline. A negative Amyvid scan indicates sparse-to-no neuritic plaques and is inconsistent with a neuropathological diagnosis of AD at the time of image acquisition; a negative scan result reduces the likelihood that a patient's cognitive impairment is due to AD. A positive Amyvid scan indicates moderate-to-frequent amyloid neuritic plaques. Neuropathological examinations have shown this amount of amyloid neuritic plaque is present in patients with AD, but may also be present in patients with other types of



### PET Scans in the Evaluation of Alzheimer's Disease and Other Dementias, continued

neurologic conditions, as well as older people with normal cognition; however, Amyvid remains as an adjunct to other diagnostic evaluations.

#### COMMERCIAL PLAN POLICY AND CHIP (CHILDREN'S HEALTH INSURANCE PROGRAM)

Application of coverage criteria is dependent upon an individual's benefit coverage at the time of the request.

**Select Health does NOT cover amyloid (Amyvid) PET scans for the routine diagnosis of dementia and Alzheimer's disease** as this testing has failed to demonstrate clinical utility and is considered not medically necessary; this meets the plan's definition of experimental/investigational.

**Select Health covers FDG-PET scans in the evaluation of dementia only when frontal temporal lobe dementia is suspected, and other routine testing has failed to determine a definitive diagnosis** as current evidence suggests clinical utility of this procedure in this circumstance.

To qualify for coverage of PET scanning, all the following conditions must be met:

1. The patient has seen a recognized expert in dementia (neurologist or neurology subspecialist).
2. The test is ordered by the neurologist or neurology subspecialist.
3. The patient has had a comprehensive clinical evaluation as defined by the American Academy of Neurology (AAN) encompassing a medical history from the patient and a well-acquainted informant (including assessment of activities of daily living), physical and mental status examination aided by cognitive scales or neuropsychological testing, laboratory tests, and structural imaging such as magnetic resonance imaging (MRI) or computed tomography (CT).

**Select Health does not cover other types of PET scans, including FBP-PET or PiB-PET, for this indication, based on very limited body of evidence pertaining to the comparative accuracy these tests relative to standard imaging procedures for AD (i.e., MRI, computed tomography) and the very limited evidence regarding the clinical utility for these indications.**

#### SELECT HEALTH MEDICARE (CMS)

Coverage is determined by the Centers for Medicare and Medicaid Services (CMS); if a coverage determination has not been adopted by CMS, and InterQual criteria are not available, the Select Health Commercial policy applies. For the most up-to-date Medicare policies and coverage, please visit their search website <http://www.cms.gov/medicare-coverage-database/overview-and-quick-search.aspx?from2=search1.asp&> or [the manual website](#)

#### SELECT HEALTH COMMUNITY CARE (MEDICAID)

Select Health Community Care policies typically align with State of Utah Medicaid policy, including use of InterQual. There may be situations where NCD/LCD criteria or Select Health commercial policies are used. For the most up-to-date Medicaid policies and coverage, please visit their website <http://health.utah.gov/medicaid/manuals/directory.php> or the [Utah Medicaid code Look-Up tool](#)

#### Summary of Medical Information

A 2004 M-Tech review noted that the current evidence on PET was limited by numerous design limitations, failure to assess direct patient outcomes (e.g., mental state, quality of life, and functional status), inconsistent study results as a function of heterogeneity in study designs, patient selection, outcome measures, PET protocols, and other confounding variables. The report further observed a lack of consensus about the utility of PET scans in the published literature, specialty society guidelines, as well as by major coverage policies from third-party payers. The report concluded that it was not yet

### PET Scans in the Evaluation of Alzheimer's Disease and Other Dementias, continued

possible to determine whether coverage of PET would increase the likelihood of outcomes important to patients, their families, and providers.

It is noteworthy that none of the major North American or European technology assessment groups (e.g., AHRQ, Hayes, NHS) have published new or updated reviews of PET for dementia, nor have any new or updated clinical guidelines or position statements been released by academic or advocacy groups. The lack of new summary reports from any of these sources suggests that the level of empirical evidence, while it continues to improve, does not yet warrant a change to earlier conclusions about the utility of PET. From this standpoint, the evidence for PET scans' informing diagnostic decisions and altering patient outcomes remains scant.

Two review articles were published recently that summarized the extant research on PET for various indications, both concluding that PET improves diagnostic accuracy for AD. Silverman and Alvi's 2005 review reported sensitivity ranging from 88%–96% and specificity ranging from 63%–97% for detecting AD. These findings suggest that PET scanning can accurately identify dementing from non-dementing brains but that it is less accurate in differentiating between different forms of dementia. CMS concluded that PET is more effective in differentiating AD from frontotemporal dementia than over other dementias. However, this conclusion was based primarily on expert consensus as their review did not identify any new studies that had examined PET and FTD.

Since this last internal review in December 2004, most of the literature in this area has focused on using PET to distinguish mild cognitive impairment from Alzheimer's disease or other forms of dementia and to predict cognitive decline. In Kawachi et al., for example, 30 patients with very mild AD, 32 patients with mild AD, and 60 age- and sex-matched normal volunteers underwent voxel-based morphometry (VBM) on magnetic resonance imaging (MRI) and FDG-PET. ROC analysis revealed an area under the curve for VBM-MRI of 0.91 and 0.953 for FDG-PET. Combined, the 2 tests yielded a diagnostic accuracy of 93.5% and an area under the curve of 0.985.

Jagust et al. tracked 60 cognitively normal subjects over an average follow-up period of 3.8 years. Six developed dementia or cognitive impairment. Hippocampal and entorhinal cortical volumes as measured by PET at baseline predicted decline in delayed recall over time. Devan et al. followed 23 outpatients with mild cognitive impairment over an average of 48.8 months.

Drzezga et al. prospectively tracked 30 patients with mild cognitive impairment over 15 months. At baseline, patients underwent neuropsychological evaluation, routine blood screening, APOE genotyping, MRI, and FDG-PET. At follow-up, 40% of participants met criteria for AD. The authors compared the predictive value of each method of PET and APOE: Sensitivity 92% vs. 75%; Specificity 89% vs. 56%; Positive predictive value 85% vs. 53%; Negative predictive value 94% vs. 77%. Area under the ROC curve for PET was 0.90, 0.65 for APOE genotype, and 0.83 for the 2 approaches combined. The authors concluded that FDG-PET is superior to APOE genotype alone at predicting conversion from mild cognitive impairment to AD.

In a 2006 literature review, Modrego et al. concluded that PET in conjunction with memory scores or APOE4 genotype have the highest diagnostic accuracy for predicting conversion from mild cognitive impairment to MCI. Nevertheless, because of small sample sizes and the small number of studies conducted to that point, the authors could not recommend any single technique over another.

In 2013, Johnson et al. Published a consensus statement that gives instances where using amyloid PET in clinical practice may be useful. Helping the practitioner select appropriate test and treatments to avoid unnecessary ones, improving diagnostic accuracy, and advising families on clinical course and prognosis "the value of knowing". However, at several times the consensus statement also recognizes limitations with regards to proven clinical benefits of amyloid PET technology and that there is no proven economic benefit for using the technology, especially considering that disease modifying therapies are lacking. The paper notes that: "...most published studies to date have been designed to validate this technology and understand disease mechanisms rather than evaluate applications in clinical practice." Although the paper supports using amyloid imaging in patients with persistent or progressive unexplained mild cognitive impairment (the recent Cochrane review recommends against routine use of amyloid imaging in MCI patients), it acknowledges a limitation in this use in that amyloid positivity in such patients does not correlate with a future time point at which cognitive deterioration can be predicted, somewhat limiting the usefulness of this information to a particular patient. Differentiate it from other amyloid plaque disorders such as dementia with Lewy

### PET Scans in the Evaluation of Alzheimer's Disease and Other Dementias, continued

bodies or cerebral amyloid angiopathy. Limitations outlined in this consensus paper regarding use of amyloid in clinical practice, and limitations in what a positive test does or does not mean, suggest against widespread and routine use at this time.

In a 2016 review, results of the best available studies of PET for AD suggested that FDG PET often has moderate-to-high accuracy for discrimination of AD versus no impairment. However, this does not seem to be a common clinical application of this technique since PET is much more likely to be used during the early stages of disease when patients have MCI and symptoms that are suggestive of AD (but not conclusive), and when specific treatments for AD may be more effective. The best available studies of FDG PET for detection of MCI versus AD, MCI versus no impairment, and for prediction of progression from MCI to AD, found that accuracy was widely scattered but primarily fell in the range of moderately accurate. Furthermore, almost all the reviewed studies that compared FDG PET with MRI for detection or prognosis of AD, found that the accuracy of these 2 techniques was similar.

Two systematic reviews and nine primary literature articles met inclusion criteria for this report. Hayes noted what other authors have (see Johnson et al. or BCBS TEC, for example), that the clinical utility of ruling out beta amyloid remains to be proven. Earlier this year, BCBS TEC performed a review on florbetapir F18 PET tracing for Alzheimer's disease and concluded that there is insufficient evidence linking the test results to an improvement in patient outcomes. Hayes has only completed a Prognosis Report, which also supports the lack of defined clinical utility for Amyvid PET testing.

The nine primary articles demonstrated some degree of clinical validity in that they showed that the test can detect amyloid, which has been linked to Alzheimer's disease. However, none of the papers were able to demonstrate clinical utility and an improvement in outcomes. The most thorough analysis was published by Johnson et al., which illustrated a task forces' recommendation for when amyloid imaging is most appropriate. The task force did not demonstrate that after use of amyvid imaging the ability of a clinician to change treatment outcomes was improved. In summary, little evidence exists pertaining to the clinical utility of Amyvid PET imaging in the diagnosis of Alzheimer's disease (GRADE 2C).

#### Billing/Coding Information

**Covered:** *For the conditions outlined above when criteria are met*

#### CPT CODES

<b>78608</b>	Brain imaging, positron emission tomography (PET); metabolic evaluation
<b>78609</b>	; perfusion evaluation
<b>78811</b>	Positron emission tomography (PET) imaging; limited area (e.g., chest, head/neck)
<b>78814</b>	Positron emission tomography (PET) with concurrently acquired computed tomography (CT) for attenuation correction and anatomical localization imaging; limited area (e.g., chest, head/neck)

#### HCPCS CODES

<b>A9552</b>	Fluorodeoxyglucose F-18 FDG, diagnostic, per study dose, up to 45 millicuries
<b>Q9982</b>	Flutemetamol F18, diagnostic, per study dose, up to 5 millicuries
<b>Q9983</b>	Florbetaben F18, diagnostic, per study dose, up to 8.1 millicuries

**Not covered for the indications listed above**

#### HCPCS CODES

<b>A9586</b>	Florbetapir F18, diagnostic, per study dose, up to 10 millicuries
--------------	---

#### Key References

1. Adams E, Flynn K. Positron Emission Tomography. Boston, MA: VA Technology Assessment Program, 1999.
2. Alagiakrishnan K, Masaki K. Vascular dementia. 2005. Emedicine Website. Available: <http://www.emedicine.com/med/topic3150.htm>. Date Accessed: August 18, 2006.

### PET Scans in the Evaluation of Alzheimer's Disease and Other Dementias, continued

3. Albert M, DeCarli C, DeKosky S, et al. The Use of MRI and PET for Clinical Diagnosis of Dementia and Investigation of Cognitive Impairment: A Consensus Report: Neuroimaging Work Group of the Alzheimer's Association, 2005.
4. Albert MS, DeKosky ST, Dickson D, et al. The diagnosis of mild cognitive impairment due to Alzheimer's disease: recommendations from the National Institute on Aging-Alzheimer's Association workgroups on diagnostic guidelines for Alzheimer's disease. *Alzheimers Dement*. 2011;7(3):270-279.
5. American Geriatrics Society. Guidelines Abstracted from the American Academy of Neurology's Dementia Guidelines for Early Detection, Diagnosis and Management of Dementia. 2003. Available: [http://www.americangeriatrics.org/products/positionpapers/aan\\_dementia.shtml](http://www.americangeriatrics.org/products/positionpapers/aan_dementia.shtml). Date Accessed: September 12, 2006.
6. Anchisi D, Borroni B, Franceschi M, et al. "Heterogeneity of brain glucose metabolism in mild cognitive impairment and clinical progression to Alzheimer disease." *Arch Neurol* 62.11 (2005): 1728-33.
7. Bittner D, Gron G, Schirmeister H, Reske SN, Riepe MW. "[18F] FDG-PET in patients with Alzheimer's disease: marker of disease spread." *Dement Geriatr Cogn Disord* 19.1 (2005): 24-30.
8. Buchert R, Wilke F, Chakrabarti B, et al. "Adjusted scaling of FDG positron emission tomography images for statistical evaluation in patients with suspected Alzheimer's disease." *J Neuroimaging* 15.4 (2005): 348-55.
9. Camero-Pardo C. [Systematic review of the value of positron emission tomography in the diagnosis of Alzheimer's disease]. *Rev Neurol*. 2003 Nov 1-15;37(9):860-70. Review. Spanish. PMID: 14606055
10. Centers for Medicare and Medicaid Services. Decision Memo for Positron Emission Tomography (FDG) for Alzheimer's Disease/Dementia (CAG-00088N). Washington, DC, 2004.
11. Chetelat G, Eustache F, Viader F, et al. "FDG-PET measurement is more accurate than neuropsychological assessments to predict global cognitive deterioration in patients with mild cognitive impairment." *Neurocase* 11.1 (2005): 14-25.
12. Coimbra A, Williams DS, Hostetler ED. "The role of MRI and PET/SPECT in Alzheimer's disease." *Curr Top Med Chem* 6.6 (2006): 629-47.
13. Crystal HA. Dementia with Lewy Bodies. 2005. Available: <http://www.emedicine.com/neuro/topic91.htm>. Date Accessed: August 21, 2006.
14. Devanand DP, Habeck CG, Tabert MH, et al. "PET network abnormalities and cognitive decline in patients with mild cognitive impairment." *Neuropsychopharmacology* 31.6 (2006): 1327-34.
15. Drzezga A, Grimmer T, Riemenschneider M, et al. "Prediction of individual clinical outcome in MCI by means of genetic assessment and (18)F-FDG PET." *J Nucl Med* 46.10 (2005): 1625-32.
16. Duke Center for Clinical Health Policy Research and Evidence Practice Center. Positron Emission Tomography, Single Photon Emission Computed Tomography, Computed Tomography, Functional Magnetic Resonance Imaging, And Magnetic Resonance Spectroscopy And For The Diagnosis And Management Of Alzheimer's Dementia. Rockville, MD: Agency for Healthcare Research and Quality, 2004.
17. Gill SS, Rochon PA, Guttman M, Laupacis A. The value of positron emission tomography in the clinical evaluation of dementia. *J Am Geriatr Soc*. 2003 Feb;51(2):258-64. PMID: 12558725
18. Gilman S, Koeppe RA, Little R, et al. "Differentiation of Alzheimer's disease from dementia with Lewy bodies utilizing positron emission tomography with [18F] fluorodeoxyglucose and neuropsychological testing." *Exp Neurol* 191 Suppl 1 (2005): S95-S103.
19. Hake AM, Farlow MR. Epidemiology, pathology, and pathogenesis of dementia with Lewy bodies. 2006. Available: <http://www.utdol.com/utd/content/topic.do?topicKey=nuroegen/7696>. Date Accessed: August 21, 2006.
20. Hake AM, Farlow MR. Clinical features and diagnosis of dementia with Lewy bodies. 2006. Available: <http://www.utdol.com/utd/content/topic.do?topicKey=nuroegen/8110>. Date Accessed: August 21, 2006.
21. Hake AM, Farlow MR. Prognosis and treatment of dementia with Lewy bodies. 2006. Available: <http://www.utdol.com/utd/content/topic.do?topicKey=nuroegen/9823>. Date Accessed: August 21, 2006.
22. Hayes Directory. Positron Emission Tomography (PET) for Alzheimer's Disease (AD). Lansdale PA: Winifred S. Hayes, Inc., 2002.
23. Internet Stroke Center at Washington University. NINDS - AIREN criteria for the diagnosis of vascular dementia. Available: <http://www.strokecenter.org/trials/scales/ninds-airen.html>. Date Accessed: August 18, 2006.
24. Jagust W, Gitcho A, Sun F, Kuczynski B, Mungas D, Haan M. "Brain imaging evidence of preclinical Alzheimer's disease in normal aging." *Ann Neurol* 59.4 (2006): 673-81.
25. Johnson, K. A., S. Minoshima, N. I. Bohnen, K. J. Donohoe, N. L. Foster, P. Herscovitch, J. H. Karlawish, C. C. Rowe, M. C. Carrillo, D. M. Hartley, S. Hedrick, V. Pappas, W. H. Thies, A. Alzheimer's, M. Society of Nuclear, I. Molecular and T. Amyloid Imaging (2013). "Appropriate use criteria for amyloid PET: a report of the Amyloid Imaging Task Force, the Society of Nuclear Medicine and Molecular Imaging, and the Alzheimer's Association." *Alzheimers Dement*, 9(1): e-1-16.
26. Kawachi T, Ishii K, Sakamoto S, et al. "Comparison of the diagnostic performance of FDG-PET and VBM-MRI in very mild Alzheimer's disease." *Eur J Nucl Med Mol Imaging* 33.7 (2006): 801-9.
27. Kirshner H. Frontal and temporal lobe dementia. 2005. E-Medicine Website. Available: <http://www.emedicine.com/neuro/topic140.htm>. Date Accessed: August 18, 2006.
28. Knopman DS, DeKosky ST, Cummings JL, et al. "Practice parameter: diagnosis of dementia (an evidence-based review). Report of the Quality Standards Subcommittee of the American Academy of Neurology." *Neurology* 56.9 (2001): 1143-53.
29. Kuljis RO. Alzheimer Disease. 2005. E-Medicine Website. Available: <http://www.emedicine.com/neuro/topic13.htm>. Date Accessed: August 18, 2006.
30. Lancot KL, Hermann N, Yau KK, Khan LR, Liu BA, LouLou MM, Einarson TR. Efficacy and safety of cholinesterase inhibitors in Alzheimer's disease: a meta-analysis. *CMAJ*. 2003 Sep 16;169(6):557-64. Review. PMID: 12975222
31. McMahon PM, Araki SS, Sandberg EA, Neumann PJ, Gazelle GS. Cost-effectiveness of PET in the diagnosis of Alzheimer disease. *Radiology*. 2003 Aug;228(2):515-22. PMID: 12802006
32. Patwardhan MB, McCrory DC, Matchar DB, Samsa GP, Rutschmann OT. Alzheimer disease: operating characteristics of PET— a meta-analysis. *Radiology*. 2004 Apr;231(1):73-80. Review. PMID: 15068942
33. Silverman DH, Gambhir SS, Huang HW, Schwimmer J, Kim S, Small GW, Chodosh J, Czernin J, Phelps ME. Evaluating early dementia with and without assessment of regional cerebral metabolism by PET: a comparison of predicted costs and benefits. *J Nucl Med*. 2002 Feb;43(2):253-66. PMID: 11850493

### PET Scans in the Evaluation of Alzheimer's Disease and Other Dementias, continued

34. Martinez, G., Vernooij, R. W.M., Padilla, P. F., Zamora, J, Flicker, L, & Cosp, X. B. (2017). 18F PET with florbetaben for the early diagnosis of Alzheimer's disease dementia and other dementias in people with mild cognitive impairment (MCI). *The Cochrane Library*. doi: 10.1002/14651858.CD012883
35. Martinez, G., Vernooij, R. W.M., Padilla, P. F., Zamora, J, Flicker, L, & Cosp, X. B. (2017). 18F PET with florbetapir for the early diagnosis of Alzheimer's disease dementia and other dementias in people with mild cognitive impairment (MCI). *The Cochrane Library*. doi: 10.1002/14651858.CD012216.pub2
36. Martinez, G., Vernooij, R. W.M., Padilla, P. F., Zamora, J, Flicker, L, & Cosp, X. B. (2017). 18F PET with flutemetamol for the early diagnosis of Alzheimer's disease dementia and other dementias in people with mild cognitive impairment (MCI). *The Cochrane Library*. doi: 10.1002/14651858.CD012884
37. McMahon PM, Araki SS, Neumann PJ, Harris GJ, Gazelle GS. Cost-effectiveness of functional imaging tests in the diagnosis of Alzheimer disease. *Radiology*. 2000 Oct;217(1):58-68. PMID: 11012424
38. Modrego PJ. "Predictors of conversion to dementia of probable Alzheimer type in patients with mild cognitive impairment." *Curr Alzheimer Res* 3.2 (2006): 161-70.
39. Mosconi L, De Santi S, Li Y, et al. "Visual rating of medial temporal lobe metabolism in mild cognitive impairment and Alzheimer's disease using FDG-PET." *Eur J Nucl Med Mol Imaging* 33.2 (2006): 210-21.
40. Moulin-Romsee G, Maes A, Silverman D, Mortelmans L, Van Laere K. "Cost-effectiveness of 18F-fluorodeoxyglucose positron emission tomography in the assessment of early dementia from a Belgian and European perspective." *Eur J Neurol* 12.4 (2005): 254-63.
41. Petersen RC, Stevens JC, Ganguli M, Tangalos EG, Cummings JL, DeKosky ST. "Practice parameter: early detection of dementia: mild cognitive impairment (an evidence-based review). Report of the Quality Standards Subcommittee of the American Academy of Neurology." *Neurology* 56.9 (2001): 1133-42.
42. Press D, Alexander M. Treatment of Dementia. 2006. UpToDate Online. Available: <http://www.utdol.com/utd/content/topic.do?topicKey=nuroegen/2315&type=A&selectedTitle=4~38>. Date Accessed: August 18, 2006.
43. Rabinovici, G.D., et al. (2019). Association of Amyloid Positron Emission Topography with Subsequent Change in Clinical Management Among Medicare Beneficiaries with Mild Cognitive Impairment or Dementia. *JAMA*, 321(13):1286-1294. doi:10.1001/jama.2019.2000
44. Sánchez-Juan P, Ghosh PM, Hagen J, et al. Practical utility of amyloid and FDG-PET in an academic dementia center. *Neurology*. 2014;82(3):230-238.
45. Shadlen M-F, Larson EB. Dementia syndromes. 2006. Date Accessed: August 11, 2006.
46. Silverman DH, Alavi A. "PET imaging in the assessment of normal and impaired cognitive function." *Radiol Clin North Am* 43.1 (2005): 67-77, x.
47. Smailagic N, Vacante M, Hyde C, Martin S, Ukoumunne O, Sachpekidis C. 18F-FDG PET for the early diagnosis of Alzheimer's disease dementia and other dementias in people with mild cognitive impairment (MCI). *Cochrane Database Syst Rev*. 2015;1:CD010632
48. Wright CB. Treatment and prevention of vascular dementia. 2006. UpToDate Online. Available: <http://www.utdol.com/utd/content/topic.do?topicKey=nuroegen/7230>. Date Accessed: August 17, 2006.
49. Zakzanis KK, Graham SJ, Campbell Z. A meta-analysis of structural and functional brain imaging in dementia of the Alzheimer's type: a neuroimaging profile. *Neuropsychol Rev*. 2003 Mar;13(1):1-18. Review. PMID: 12691498
50. Zhang S, Smailagic N, Hyde C, et al. (11)C-PIB-PET for the early diagnosis of Alzheimer's disease dementia and other dementias in people with mild cognitive impairment (MCI). *Cochrane Database Syst Rev*. 2014;7:CD010386.

#### Revision History

Revision Date	Summary of Changes
5/29/25	For Commercial Plan Policy, clarified type of PET scan excluded in opening paragraph of criteria: "Select Health does NOT cover amyloid (Amyvid) PET scans for the routine diagnosis of dementia and Alzheimer's disease ..."

#### Disclaimer

This document is for informational purposes only and should not be relied on in the diagnosis and care of individual patients. Medical and Coding/Reimbursement policies do not constitute medical advice, plan preauthorization, certification, an explanation of benefits, or a contract. Members should consult with appropriate healthcare providers to obtain needed medical advice, care, and treatment. Benefits and eligibility are determined before medical guidelines and payment guidelines are applied. Benefits are determined by the member's individual benefit plan that is in effect at the time services are rendered.

The codes for treatments and procedures applicable to this policy are included for informational purposes. Inclusion or exclusion of a procedure, diagnosis or device code(s) does not constitute or imply member coverage or provider reimbursement policy. Please refer to the member's contract benefits in effect at the time of service to determine coverage or non-coverage of these services as it applies to an individual member.

Select Health® makes no representations and accepts no liability with respect to the content of any external information cited or relied upon in this policy. Select Health updates its Coverage Policies regularly, and reserves the right to amend these policies without notice to healthcare providers or Select Health members.

Members may contact Customer Service at the phone number listed on their member identification card to discuss their benefits more specifically. Providers with questions about this Coverage Policy may call Select Health Provider Relations at (801) 442-3692.

No part of this publication may be reproduced, stored in a retrieval system or transmitted, in any form or by any means, electronic, mechanical, photocopying, or otherwise, without permission from Select Health.

### PET Scans in the Evaluation of Alzheimer's Disease and Other Dementias, continued

"Intermountain Healthcare" and its accompanying logo, the marks of "Select Health" and its accompanying marks are protected and registered trademarks of the provider of this Service and or Intermountain Health Care, Inc., IHC Health Services, Inc., and Select Health, Inc. Also, the content of this Service is proprietary and is protected by copyright. You may access the copyrighted content of this Service only for purposes set forth in these Conditions of Use.

© CPT Only – American Medical Association





### TOTAL BODY MRI FOR LI-FRAUMENI SYNDROME

Policy # 563

Implementation Date: 4/21/15

Review Dates: 10/20/16, 10/19/17, 10/2/18, 10/15/19, 10/15/20, 11/18/21, 9/15/22, 10/24/23, 10/17/24

Revision Dates:

#### Disclaimer:

1. Policies are subject to change without notice.
2. Policies outline coverage determinations for Select Health Commercial, Select Health Advantage (Medicare/CMS), and Select Health Community Care (Medicaid/CHIP) plans. Refer to the "Policy" section for more information.

#### Description

Li-Fraumeni syndrome is an inherited autosomal dominant disorder that is manifested by a wide range of malignancies that appear at an unusually early age. Li-Fraumeni syndrome is also known as the Sarcoma, Breast, Leukemia and Adrenal Gland (SBLA) cancer syndrome. This cancer predisposition syndrome is inherited as an autosomal dominant disorder and is associated with abnormalities in the tumor protein p53 gene (TP53). The only gene that has been definitively associated with Li-Fraumeni syndrome is TP53. TP53 is a tumor suppressor gene that has a major role in determining the fate of cells that contain damaged DNA. The gene product, tumor protein p53, can delay cell cycle progression, permitting an opportunity for DNA repair or initiation of programmed cell death (apoptosis). In the absence of the normal activated p53 protein, cells containing damaged DNA can survive and proliferate, which contributes to malignant transformation.

A heightened level of surveillance for cancer is required for individuals who are considered at-risk, based upon a history of a Li-Fraumeni syndrome malignancy. This may be due to the presence of a known TP53 mutation, or the presence of increased risk in a family with Li-Fraumeni syndrome, even without an identifiable mutation or having not undergone mutation testing.

Whole body MRI is performed on scanners that have radiofrequency coils embedded in the patient table, which makes it possible to complete the entire scan without moving the patient. Images are acquired at multiple stations (sections) to scan the entire body, except for patients with lymphomas because this condition is less commonly associated with bone metastases and scanning the lower extremity station is not generally necessary. Because of their smaller size, pediatric patients can often be imaged in fewer stations, which shorten the total scan time; total imaging time is about 45 minutes. Pediatric patients under the age of 6 are not usually able to remain still during this time and will require sedation. Total imaging time for the 5 imaging stations necessary for adult imaging is only 15 minutes, if a short tau inversion recovery (STIR) pulse sequence is used.

#### COMMERCIAL PLAN POLICY AND CHIP (CHILDREN'S HEALTH INSURANCE PROGRAM)

Select Health covers total body MRI for cancer surveillance in patients with Li-Fraumeni syndrome as clinically proven when billed using the unlisted CPT code 76498.

#### SELECT HEALTH MEDICARE

Coverage is determined by the Centers for Medicare and Medicaid Services (CMS); if a coverage determination has not been adopted by CMS, and InterQual criteria are not available, the Select Health Commercial policy applies. For the most up-to-date Medicare policies and coverage,



### Total Body MRI for Li-Fraumeni Syndrome, continued

please visit their search website <http://www.cms.gov/medicare-coverage-database/overview-and-quick-search.aspx?from2=search1.asp&> or [the manual website](#)

#### SELECT HEALTH COMMUNITY CARE (MEDICAID)

Coverage is determined by the State of Utah Medicaid program; if Utah State Medicaid has no published coverage position and InterQual criteria are not available, the Select Health Commercial criteria will apply. For the most up-to-date Medicaid policies and coverage, please visit their website <http://health.utah.gov/medicaid/manuals/directory.php> or the [Utah Medicaid code Look-Up tool](#)

#### Summary of Medical Information

One paper was identified which met inclusion criteria for this report. The study was well-conducted and prospective in construct. The study showed that active surveillance, which included, but was not exclusively limited to, whole-body MRI, increased survivability at 24 months by 80% and at 36 months by 79%, vis-à-vis patients who were not actively monitored. The authors were able to demonstrate a statistically significant decrease in mortality in the surveillance and treatment arm.

#### Billing/Coding Information

##### CPT CODES

**76498** Unlisted magnetic resonance procedure (e.g., diagnostic, interventional)

##### HCPCS CODES

No specific codes identified

#### Key References

1. Daly, M.B., et al., Genetic/familial high-risk assessment: breast and ovarian. J Natl Compr Canc Netw, 2010. 8(5): p. 562-94.
2. Evans, D.G. Li-Fraumeni Syndrome. 2015 May 20, 2013 [cited 2015 March 18]; Available from: [http://www.uptodate.com/contents/li-fraumeni-syndrome?source=search\\_result&search=li+fraumeni&selectedTitle=1~37](http://www.uptodate.com/contents/li-fraumeni-syndrome?source=search_result&search=li+fraumeni&selectedTitle=1~37).
2. Gonzalez, K.D., et al., Beyond Li Fraumeni Syndrome: clinical characteristics of families with p53 germline mutations. J Clin Oncol, 2009. 27(8): p. 1250-6.
3. Miller, J.C. Whole-Body MRI. 2010 May 2010 [cited 2015 March 18]; Available from: [http://www.mghradrounds.org/index.php?src=gendocs&ref=2010\\_may](http://www.mghradrounds.org/index.php?src=gendocs&ref=2010_may).
4. Oncology, A.S.o.C. Li-Fraumeni Syndrome. 2014 November 2014 [cited 2015 April 20]; Available from: <http://www.cancer.net/cancer-types/li-fraumeni-syndrome>
5. Villani, A., et al., Biochemical and imaging surveillance in germline TP53 mutation carriers with Li-Fraumeni syndrome: a prospective observational study. Lancet Oncol, 2011. 12(6): p. 559-67.

#### Disclaimer

This document is for informational purposes only and should not be relied on in the diagnosis and care of individual patients. Medical and Coding/Reimbursement policies do not constitute medical advice, plan preauthorization, certification, an explanation of benefits, or a contract. Members should consult with appropriate healthcare providers to obtain needed medical advice, care, and treatment. Benefits and eligibility are determined before medical guidelines and payment guidelines are applied. Benefits are determined by the member's individual benefit plan that is in effect at the time services are rendered.

The codes for treatments and procedures applicable to this policy are included for informational purposes. Inclusion or exclusion of a procedure, diagnosis or device code(s) does not constitute or imply member coverage or provider reimbursement policy. Please refer to the member's contract benefits in effect at the time of service to determine coverage or non-coverage of these services as it applies to an individual member.

Select Health® makes no representations and accepts no liability with respect to the content of any external information cited or relied upon in this policy. Select Health updates its Coverage Policies regularly, and reserves the right to amend these policies without notice to healthcare providers or Select Health members.

Members may contact Customer Service at the phone number listed on their member identification card to discuss their benefits more specifically. Providers with questions about this Coverage Policy may call Select Health Provider Relations at (801) 442-3692.

No part of this publication may be reproduced, stored in a retrieval system or transmitted, in any form or by any means, electronic, mechanical, photocopying, or otherwise, without permission from Select Health.

"Intermountain Healthcare" and its accompanying logo, the marks of "Select Health" and its accompanying marks are protected and registered trademarks of the provider of this Service and or Intermountain Health Care, Inc., IHC Health Services, Inc., and Select





MEDICAL POLICY

**TOTAL BODY MRI  
FOR THE STAGING AND DIAGNOSIS OF MULTIPLE MYELOMA**

Policy # 427

Implementation Date: 11/9/09

Review Dates: 8/16/10, 4/21/11, 6/21/12, 6/20/13, 4/17/14, 4/14/16, 4/27/17, 7/20/18, 4/15/19, 4/15/20, 4/15/21, 3/18/22, 4/28/23, 4/3/24

Revision Dates:

**Disclaimer:**

1. Policies are subject to change without notice.
2. Policies outline coverage determinations for Select Health Commercial, Select Health Advantage (Medicare/CMS), and Select Health Community Care (Medicaid/CHIP) plans. Refer to the "Policy" section for more information.

**Description**

Multiple myeloma (MM) is the most common primary neoplasm of the skeletal system. The disease is a cancer of plasma cells producing a monoclonal immunoglobulin. This clone of plasma cells proliferates in the bone marrow and often results in extensive skeletal destruction with osteolytic lesions, osteopenia, and/or pathologic fractures.

Monoclonal gammopathy of undetermined significance (MGUS) is an asymptomatic premalignant clonal plasma cell proliferative disorder. It occurs in over 3% of the general population over the age of 50. It is typically detected as an incidental finding when patients undergo a protein electrophoresis as part of a work-up for a wide variety of clinical symptoms and disorders (e.g., peripheral neuropathy, vasculitis, hemolytic anemia, skin rashes, hypercalcemia, and elevated sedimentation rate). The major reason for concern in the patient with MGUS is the risk of progression to multiple myeloma or other lymphoproliferative conditions.

In an effort to stage or diagnosis MM or MGUS, various technologies are employed. These include evaluation of the skeleton to assess for skin or soft tissue metastases. Focal skeletal survey has been determined to be the standard of care to assess for skeletal lesions. MRI has been proposed as a potentially useful tool for imaging multiple myeloma because of this modality's superior soft-tissue resolution. Among the first MR techniques for imaging, a larger field-of-view in a short time were a rolling platform with an extended field of view, which allowed whole body examinations without repositioning, and a 'moving-bed infusion-tracking MR angiography,' both of which are dependent on a rolling table platform. Today, commercially available scanners offer a table range of 200cm and up to several dozen simultaneous receiver channels. In addition, the patient can be covered with coils from 'head to toe' so the repositioning of a patient or coils is not required. The high number of simultaneous receiver channels additionally allows for 'parallel imaging,' which can, for example, be used for increased spatial resolution while keeping acquisition times constant.

**COMMERCIAL PLAN POLICY AND CHIP (CHILDREN'S HEALTH INSURANCE PROGRAM)**

**Select Health covers total body MRI in the assessment of multiple myeloma (MM) and monoclonal gammopathy of undetermined significance (MGUS) as a proven technology.** Current evidence supports improved clinical validity for total body MRI over standard skeletal survey x-rays.

### Total Body MRI for the Staging and Diagnosis of Multiple Myeloma, continued

#### SELECT HEALTH MEDICARE

Coverage is determined by the Centers for Medicare and Medicaid Services (CMS); if a coverage determination has not been adopted by CMS, and InterQual criteria are not available, the Select Health Commercial policy applies. For the most up-to-date Medicare policies and coverage, please visit their search website <http://www.cms.gov/medicare-coverage-database/overview-and-quick-search.aspx?from2=search1.asp&> or [the manual website](#)

#### SELECT HEALTH COMMUNITY CARE (MEDICAID)

Coverage is determined by the State of Utah Medicaid program; if Utah State Medicaid has no published coverage position and InterQual criteria are not available, the Select Health Commercial criteria will apply. For the most up-to-date Medicaid policies and coverage, please visit their website <http://health.utah.gov/medicaid/manuals/directory.php> or the [Utah Medicaid code Look-Up tool](#)

#### Summary of Medical Information

Eleven studies met criteria for the policy. Generally, these studies suggest that total body MRI (tb-MRI) is a reliable and accurate method for detecting myelomatous lesions. More importantly, the procedure appears to be more accurate than a skeletal survey. In Bauerle et al., for example, 100 patients with MGUS or MM underwent tb-MRI and MRI of the axial skeleton. The addition of tb-MRI revealed 37 patients with extra-axial lesions that were not detected through the standard procedure. Nine of these patients had no axial lesions at all and 13 patients had extra-axial lesions extending to cortical bone, thereby increasing fracture risk.

Goo et al. reported similar findings in 36 children with oncological diagnoses who underwent tb-MRI and bone scintigraphy to detect metastases. Tb-MRI was more sensitive (99%) and had a higher positive predictive value (94%) than bone scintigraphy (26 and 76%, respectively), and was more sensitive (100%) in detecting bone metastases than 123I-MIBG scintigraphy (25%) and CT (10%). In contrast, tb-MRI showed lower PPV in detecting skeletal and extraskelatal metastases (8 and 57%, respectively) than 123I-MIBG scintigraphy (100%), and lower sensitivity (60%) in detecting extraskelatal metastases than CT (100%). In 2 patients, TB-MRI findings led to a tumor being upgraded from stage 3 to 4 and TB-MRI revealed early treatment responses of skeletal metastases in 3 patients. In Shortt et al.'s study of 24 patients with multiple myeloma, all patients underwent FDG PET and tb-MRI with results verified by bone marrow biopsy. Relative to tb-MRI, PET had lower sensitivity (59% vs. 68%), specificity (75% and 83%), positive predictive value (81% and 88%), and negative predictive value (50% and 59%). In 62% of cases, PET and whole-body MRI findings were concordant.

In short, whole-body MRI appears to be an accurate and reliable method for detecting metastases in MM and MUGA. Compared with conventional procedures, tb-MRI is more sensitive and specific and has higher positive and negative predictive values.

#### Billing/Coding Information

*Covered for the conditions outlined above*

#### CPT CODES

**76498** Unlisted magnetic resonance procedure (e.g., diagnostic, interventional)

#### HCPCS CODES

No specific codes identified

#### Key References

1. Bauerle T, Hillengass J, Fechtner K, et al. "Multiple myeloma and monoclonal gammopathy of undetermined significance: importance of whole-body versus spinal MR imaging." *Radiology* 252.2 (2009): 477-85.
2. Baur-Melnyk A, Buhmann S, Becker C, et al. "Whole-body MRI versus whole-body MDCT for staging of multiple myeloma." *AJR Am J Roentgenol* 190.4 (2008): 1097-104.
3. Cascini G, Falcone C, Greco C, Bertucci B, Cipullo S, Tamburrini O. "Whole-body magnetic resonance imaging for detecting bone metastases: comparison with bone scintigraphy." *Radiol Med* 113.8 (2008): 1157-70.

### Total Body MRI for the Staging and Diagnosis of Multiple Myeloma, continued

4. Dinter DJ, Neff WK, Klaus J, et al. "Comparison of whole-body MR imaging and conventional X-ray examination in patients with multiple myeloma and implications for therapy." *Ann Hematol* 88.5 (2009): 457-64.
5. Ghanem N, Lohrmann C, Engelhardt M, et al. "Whole-body MRI in the detection of bone marrow infiltration in patients with plasma cell neoplasms in comparison to the radiological skeletal survey." *Eur Radiol* 16.5 (2006): 1005-14.
6. Gleeson TG, Moriarty J, Shortt CP, et al. "Accuracy of whole-body low-dose multidetector CT (WBLDCT) versus skeletal survey in the detection of myelomatous lesions, and correlation of disease distribution with whole-body MRI (WBMRI)." *Skeletal Radiol* 38.3 (2009): 225-36.
7. Goo HW, Choi SH, Ghim T, Moon HN, Seo JJ. "Whole-body MRI of paediatric malignant tumours: comparison with conventional oncological imaging methods." *Pediatr Radiol* 35.8 (2005): 766-73.
8. Ormond Filho, A. G., et al. Whole-Body Imaging of Multiple Myeloma: Diagnostic Criteria. *RadioGraphics*. Jul. 8, 2019; Vol. 39, No. 4. <https://doi.org/10.1148/rg.2019180096>.
9. Rajkumar SV. Clinical features, laboratory manifestations, and diagnosis of multiple myeloma. 2009. UpToDate. Date Accessed: September 22, 2009.
10. Rajkumar SV. Monoclonal gammopathy of undetermined significance. 2009. UpToDate Online. Date Accessed: October 1, 2009.
11. Schmidt GP, Schoenberg SO, Schmid R, et al. "Screening for bone metastases: whole-body MRI using a 32-channel system versus dual-modality PET-CT." *Eur Radiol* 17.4 (2007): 939-49.
12. Shortt CP, Gleeson TG, Breen KA, et al. "Whole-Body MRI versus PET in assessment of multiple myeloma disease activity." *AJR Am J Roentgenol* 192.4 (2009): 980-6.
13. Sorenson SM, Gentili A, Masih S, Andrews CL. Multiple Myeloma. 2009. EMedicine. Available: <http://emedicine.medscape.com/article/391742-overview>. Date Accessed: September 22, 2009.
14. Weininger M, Lauterbach B, Knop S, et al. "Whole-body MRI of multiple myeloma: comparison of different MRI sequences in assessment of different growth patterns." *Eur J Radiol* 69.2 (2009): 339-45.
15. Whole-body MRI program]. GE Healthcare; 2007.
16. Whole-body MRI Takes Less Than 20 Min To Scan A Patient's Entire Body For Cancer Spread To Bone. 2005. Science Daily. Date Accessed: September 22, 2009.
17. Zamagni E, Nanni C, Patriarca F, et al. "A prospective comparison of 18F-fluorodeoxyglucose positron emission tomography-computed tomography, magnetic resonance imaging and whole-body planar radiographs in the assessment of bone disease in newly diagnosed multiple myeloma." *Haematologica* 92.1 (2007): 50-5.

#### Disclaimer

This document is for informational purposes only and should not be relied on in the diagnosis and care of individual patients. Medical and Coding/Reimbursement policies do not constitute medical advice, plan preauthorization, certification, an explanation of benefits, or a contract. Members should consult with appropriate healthcare providers to obtain needed medical advice, care, and treatment. Benefits and eligibility are determined before medical guidelines and payment guidelines are applied. Benefits are determined by the member's individual benefit plan that is in effect at the time services are rendered.

The codes for treatments and procedures applicable to this policy are included for informational purposes. Inclusion or exclusion of a procedure, diagnosis or device code(s) does not constitute or imply member coverage or provider reimbursement policy. Please refer to the member's contract benefits in effect at the time of service to determine coverage or non-coverage of these services as it applies to an individual member.

Select Health® makes no representations and accepts no liability with respect to the content of any external information cited or relied upon in this policy. Select Health updates its Coverage Policies regularly, and reserves the right to amend these policies without notice to healthcare providers or Select Health members.

Members may contact Customer Service at the phone number listed on their member identification card to discuss their benefits more specifically. Providers with questions about this Coverage Policy may call Select Health Provider Relations at (801) 442-3692.

No part of this publication may be reproduced, stored in a retrieval system or transmitted, in any form or by any means, electronic, mechanical, photocopying, or otherwise, without permission from Select Health.

"Intermountain Healthcare" and its accompanying logo, the marks of "Select Health" and its accompanying marks are protected and registered trademarks of the provider of this Service and/or Intermountain Health Care, Inc., IHC Health Services, Inc., and Select Health, Inc. Also, the content of this Service is proprietary and is protected by copyright. You may access the copyrighted content of this Service only for purposes set forth in these Conditions of Use.

© CPT Only – American Medical Association



## TRANSCRANIAL DOPPLER ULTRASOUND

Policy # 181

Implementation Date: 12/9/02

Review Dates: 12/11/03, 11/16/04, 11/19/05, 12/21/06, 12/20/07, 12/18/08, 12/17/09, 12/16/10, 9/15/11, 8/15/13, 6/19/14, 6/11/15, 6/16/16, 6/15/17, 7/20/18, 6/20/19, 6/18/20, 6/10/21, 5/19/22, 6/15/23, 6/6/24

Revision Dates: 11/25/05, 10/21/10, 1/31/12, 7/8/12, 6/17/21

**Disclaimer:**

1. Policies are subject to change without notice.
2. Policies outline coverage determinations for Select Health Commercial, Select Health Advantage (Medicare/CMS), and Select Health Community Care (Medicaid/CHIP) plans. Refer to the "Policy" section for more information.

**Description**

Transcranial Doppler ultrasound (TCD) is an ultrasound technology that measures physiological parameters of blood flow in the major intracranial arteries. Transcranial Doppler ultrasound uses a pulsed Doppler system with low frequencies that enables recording of blood velocities from intracranial arteries through selected cranial foramina and thin regions of the skull; it is a non-invasive test. Transcranial Doppler ultrasound is operator-dependent and requires training and experience to perform and interpret results. Transcranial Doppler ultrasound is performed by technologists, sonographers, and physicians, and is interpreted by neurologists and other specialists.

### COMMERCIAL PLAN POLICY AND CHIP (CHILDREN'S HEALTH INSURANCE PROGRAM)

Application of coverage criteria is dependent upon an individual's benefit coverage at the time of the request.

**Select Health covers transcranial Doppler (TCD) ultrasound in *limited circumstances*.**

Specific clinical conditions for which TCD ultrasound is covered based upon the American Academy of Neurology (AAN) Type A or B level evidence include the following:

1. In the screening of children aged 2–16 years with sickle cell disease for stroke risk
2. For the detection and monitoring of angiographic vasospasm after spontaneous subarachnoid hemorrhage
3. For detection of intracranial steno-occlusive disease
4. Acute cerebral infarction
5. Extracranial internal carotid artery (ICA) stenosis
6. Vasomotor reactivity (VMR) testing
7. Detection of cerebral microembolic signals
8. Carotid endarterectomy (CEA)
9. For detection of cerebral circulatory arrest/brain death
10. Monitoring carotid endarterectomy
11. Monitoring cerebral thrombolysis
12. Monitoring coronary artery bypass graft (CABG) operations
13. Monitoring prosthetic heart valve operations
14. Monitoring cerebral thrombolysis operations
15. For the evaluation of right-to-left cardiac/extra cardiac shunts



### Transcranial Doppler Ultrasound, continued

16. For traumatic brain injury

**Select Health does NOT cover transcranial Doppler (TCD) ultrasound after atrial septal defect (ASD) or patent foramen ovale (PFO) closures to assess the sufficiency of closure.** This does not meet the standard of care, and therefore, meets the plan's definition of not medically necessary.

**Select Health does NOT cover transcranial Doppler (TCD) ultrasound for any other indication including migraine or other headaches.** These other indications meet the plan's definition of experimental/investigational.

#### SELECT HEALTH MEDICARE

Coverage is determined by the Centers for Medicare and Medicaid Services (CMS); if a coverage determination has not been adopted by CMS, and InterQual criteria are not available, the Select Health Commercial policy applies. For the most up-to-date Medicare policies and coverage, please visit their search website <http://www.cms.gov/medicare-coverage-database/overview-and-quick-search.aspx?from2=search1.asp&> or [the manual website](#)

#### SELECT HEALTH COMMUNITY CARE (MEDICAID)

Coverage is determined by the State of Utah Medicaid program; if Utah State Medicaid has no published coverage position and InterQual criteria are not available, the Select Health Commercial criteria will apply. For the most up-to-date Medicaid policies and coverage, please visit their website <http://health.utah.gov/medicaid/manuals/directory.php> or the [Utah Medicaid code Look-Up tool](#)

#### Summary of Medical Information

Transcranial Doppler ultrasound has been an available technology for many years. There are numerous case reports and non-randomized studies demonstrating the clinical utility of this testing in varying situations. Since 2000, the advent of power mode TCD (pmTCD) has expanded the clinical utility of this testing as demonstrated in by Spencer and Moehring in their articles. However, it must be noted that Dr. Spencer is one of the developers of pmTCD and may have biases in his conclusions related to his position as principal owner of Spencer Technologies, which markets and sells the pmTCD devices.

However, the technology assessment completed for the American Academy of Neurology by Sloan et al., published in Neurology in October 2004 supports the efficacy of the use of this technology in multiple clinical circumstances. Additionally, multiple articles by individuals such as Markus and MacKinnon, and Droste et al., provide good evidence for the comparative clinical utility in settings demonstrating only type B evidence in the AAN technology assessment.

#### Billing/Coding Information

**Covered: ONLY for the conditions above**

#### CPT CODES

93886	Transcranial Doppler study of the intracranial arteries; complete study
93888	; limited study
93890	; vasoreactivity study
93892	; emboli detection without intravenous microbubble injection
93893	; emboli detection with intravenous microbubble injection



### Transcranial Doppler Ultrasound, continued

#### **HCPCS CODES**

No specific codes identified

#### **Key References**

1. Adams RJ. Lessons from the Stroke Prevention Trial in Sickle Cell Anemia (STOP) study. *J Child Neurol*. 2000;15(5):344-349.
2. American Heart Association (AHA) [website]. Heart disease and stroke statistics – 2005 update. 2005. Available at: <http://www.americanheart.org/downloadable/heart/1105390918119HDSStats2005Update.pdf>. Accessed 2/3/05.
3. Arenillas JF, Molina CA, Montaner J, Abilleira S, Gonzalez-Sanchez MA, Alvarez-Sabin J. Progression and clinical recurrence of symptomatic middle cerebral artery stenosis: a long-term follow-up transcranial Doppler ultrasound study. *Stroke*. 2001 Dec 1;32(12):2898-904.
4. Bonow, R. H., Young, C. H., Bass, D. I., Moore, A., & Levitt, M. R. Transcranial Doppler ultrasonography in neurological surgery and neurocritical care. *Neurosurgical Focus*. 47(6): E2, 2019.
5. Droste DW, Reisener M, Kemeny V, Dittrich R, Schulte-Altedorneburg G, Stypmann J, Wichter T, Ringelstein EB. Contrast transcranial Doppler ultrasound in the detection of right-to-left shunts. Reproducibility, comparison of 2 agents, and distribution of microemboli. *Stroke*. 1999 May;30(5):1014-8.
6. Droste DW, Schmidt-Rimpler C, Wichter T, Dittrich R, Ritter M, Stypmann J, Ringelstein EB. Right-to-left-shunts detected by transesophageal echocardiography and transcranial Doppler sonography *Cerebrovasc Dis*. 2004;17(2-3):191-6. Epub 2003 Dec 29.
7. Gao S, Wong KS, Hansberg T, Lam WW, Droste DW, Ringelstein EB. Microembolic signal predicts recurrent cerebral ischemic events in acute stroke patients with middle cerebral artery stenosis. *Stroke*. 2004 Dec;35(12):2832-6. Epub 2004 Oct 28.
8. Gordon MF, Gulianick M, Costa F, et al. Physical activity and exercise recommendations for stroke survivors. AHA Scientific Statement. *Circulation*. 2004;109(16):2031-2041.
9. Heart and Stroke Foundation of Canada [website]. Statistics and Background Information. 2002. Available at: <http://www1.heartandstroke.ca/Page.asp?PageID=1613&ContentID=9466&ContentTypeID=1>. Accessed 12/14/04
10. Hirsch W, Hiebsch W, Teichler H, Schluter A. Transcranial Doppler sonography in children: Review of a seven-year experience. *Clin Radiol*. 2002;57(6):492-497.
11. Hsia AW, Tong DC. New magnetic resonance imaging and computed tomography techniques for imaging of acute stroke. *Curr Atheroscler Rep*. 2003;5(4):252-259.
12. Internet Stroke Center at Washington University in St. Louis [website]. Strokes in perspective: types of strokes. 2003. Available at: [http://www.strokecenter.org/education/ais\\_stroke\\_types/stroke\\_types.htm](http://www.strokecenter.org/education/ais_stroke_types/stroke_types.htm). Accessed 12/15/04.
13. Knauth M, von Kummer R, Jansen O, et al. Potential of CT angiography in acute ischemic stroke. *AJNR Am J Neuroradiol*. 1997;18(6):1001-1010.
14. Kwiatkowski TG, Libman RB, Frankel M, et al. Effects of tissue plasminogen activator for acute ischemic stroke at one year. National Institute of Neurological Disorders and Stroke Recombinant Tissue Plasminogen Activator Stroke Study Group. *N Engl J Med*. 1999;340(23):1781-1787.
15. Labiche LA, Malkoff M, Alexandrov AV. Residual flow signals predict complete recanalization in stroke patients treated with TPA. *J Neuroimaging*. 2003 Jan;13(1):28-33.
16. Markus HS, MacKinnon A. Asymptomatic embolization detected by Doppler ultrasound predicts stroke risk in symptomatic carotid artery stenosis. *Stroke*. 2005 May;36(5):971-5. Epub 2005 Apr.
17. Miller ST, Wright E, Abboud M, et al. Impact of chronic transfusion on incidence of pain and acute chest syndrome during the Stroke Prevention Trial (STOP) in sickle-cell anemia. *J Pediatr*. 2001;139(6):785-789.
18. Moehring MA and Spencer, MP. Power M-Mode Doppler (PMD) for Observing cerebral Blood Flow and Tracking Emboli. *Ultrasound in Med & Biol*. 2002; Vol. 28;49-57.
19. National Institute of Neurological Disorders and Stroke (NINDS) [website]. Hemorrhagic Stroke. Updated 2/9/05. Available at: [http://www.ninds.nih.gov/disorders/stroke/detail\\_stroke.htm](http://www.ninds.nih.gov/disorders/stroke/detail_stroke.htm) - Hemorrhagic%20Stroke. Accessed 2/9/05.
20. National Institute of Neurological Disorders and Stroke (NINDS) rt-PA Stroke Study Group. Tissue plasminogen activator for acute ischemic stroke. *N Engl J Med*. 1995;333(24):1581-1587.
21. Pegelow CH, Wang W, Granger S, et al. Silent infarcts in children with sickle cell anemia and abnormal cerebral artery velocity. *Arch Neurol*. 2001;58(12):2017-2021.
22. Shrier DA, Tanaka H, Numaguchi Y, et al. CT angiography in the evaluation of acute stroke. *AJNR Am J Neuroradiol*. 1997;18(6):1011-1020.
23. Sloan MA, Alexandrov AV, Tegeler CH, et al. Assessment: Transcranial Doppler ultrasonography. Report of the Therapeutics and Technology Assessment Subcommittee of the American Academy of Neurology. *Neurology*. 2004;62(9):1468-1481.
24. Spencer MP, Moehring MA, Jesurum J, Gray WA, Olsen JV, Reisman M. Power m-mode transcranial Doppler for diagnosis of patent foramen ovale and assessing transcatheter closure. *J Neuroimaging*. 2004 Oct;14(4):342-9.
25. Suwanwela NC, Phanthumchinda K, Suwanwela N. Transcranial doppler sonography and CT angiography in patients with atherothrombotic middle cerebral artery stroke. *AJNR Am J Neuroradiol*. 2002;23(8):1352-1355.
26. Wildermuth S, Knauth M, Brandt T, et al. Role of CT angiography in patient selection for thrombolytic therapy in acute hemispheric stroke. *Stroke*. 1998;29(5):935-938.
27. Wong KS, Li H, Lam WW, Chan YL, Kay R. Progression of middle cerebral artery occlusive disease and its relationship with further vascular events after stroke. *Stroke*. 2002 Feb;33(2):532-6.



### Transcranial Doppler Ultrasound, continued

**Disclaimer**

This document is for informational purposes only and should not be relied on in the diagnosis and care of individual patients. Medical and Coding/Reimbursement policies do not constitute medical advice, plan preauthorization, certification, an explanation of benefits, or a contract. Members should consult with appropriate healthcare providers to obtain needed medical advice, care, and treatment. Benefits and eligibility are determined before medical guidelines and payment guidelines are applied. Benefits are determined by the member's individual benefit plan that is in effect at the time services are rendered.

The codes for treatments and procedures applicable to this policy are included for informational purposes. Inclusion or exclusion of a procedure, diagnosis or device code(s) does not constitute or imply member coverage or provider reimbursement policy. Please refer to the member's contract benefits in effect at the time of service to determine coverage or non-coverage of these services as it applies to an individual member.

Select Health<sup>®</sup> makes no representations and accepts no liability with respect to the content of any external information cited or relied upon in this policy. Select Health updates its Coverage Policies regularly, and reserves the right to amend these policies without notice to healthcare providers or Select Health members.

Members may contact Customer Service at the phone number listed on their member identification card to discuss their benefits more specifically. Providers with questions about this Coverage Policy may call Select Health Provider Relations at (801) 442-3692.

No part of this publication may be reproduced, stored in a retrieval system or transmitted, in any form or by any means, electronic, mechanical, photocopying, or otherwise, without permission from Select Health.

"Intermountain Healthcare" and its accompanying logo, the marks of "Select Health" and its accompanying marks are protected and registered trademarks of the provider of this Service and/or Intermountain Health Care, Inc., IHC Health Services, Inc., and Select Health, Inc. Also, the content of this Service is proprietary and is protected by copyright. You may access the copyrighted content of this Service only for purposes set forth in these Conditions of Use.

© CPT Only – American Medical Association



## UPRIGHT/WEIGHT-BEARING, DYNAMIC KINETIC MRI

Policy # 312

Implementation Date: 6/30/06

Review Dates: 7/12/07, 6/19/08, 6/11/09, 6/17/10, 4/21/11, 6/21/12, 4/17/14, 4/14/16, 4/27/17, 7/20/18, 4/15/19, 4/15/20, 4/15/21, 3/18/22, 4/28/23, 4/3/24

Revision Dates: 1/17/14

**Disclaimer:**

1. Policies are subject to change without notice.
2. Policies outline coverage determinations for Select Health Commercial, Select Health Advantage (Medicare/CMS), and Select Health Community Care (Medicaid/CHIP) plans. Refer to the "Policy" section for more information.

### Description

Chronic back pain in the United States costs between \$20 and \$50 billion annually to treat. The patient complaining of back or neck pain may undergo any number of procedures to determine the cause, including MRI and computed tomography (CT)-myelography.

Conventional imaging techniques images are typically acquired with the patient lying down. Patients often experience signs and symptoms of back and neck pain during dynamic physiologic movement of the body; however, these are conditions that are not possible to assess if the patient is only imaged in a recumbent position. The FONAR Corporation (Melville, NY) has developed an MRI device that enables partial or full weight-bearing and simultaneous kinetic maneuvers of the patient's whole body, or any individual body part.

### COMMERCIAL PLAN POLICY AND CHIP (CHILDREN'S HEALTH INSURANCE PROGRAM)

**Select Health does NOT cover upright/weight-bearing, dynamic kinetic magnetic resonance imaging.** The medical literature has failed to prove clinical utility of this testing in the evaluation of chronic back and neck pain; this meets the plan's definition of experimental/investigational.

### SELECT HEALTH MEDICARE

**Coverage is determined by the Centers for Medicare and Medicaid Services (CMS); if a coverage determination has not been adopted by CMS, and InterQual criteria are not available, the Select Health Commercial policy applies.** For the most up-to-date Medicare policies and coverage, please visit their search website <http://www.cms.gov/medicare-coverage-database/overview-and-quick-search.aspx?from2=search1.asp&> or [the manual website](#)

### SELECT HEALTH COMMUNITY CARE (MEDICAID)

**Coverage is determined by the State of Utah Medicaid program; if Utah State Medicaid has no published coverage position and InterQual criteria are not available, the Select Health Commercial criteria will apply.** For the most up-to-date Medicaid policies and coverage, please visit their website <http://health.utah.gov/medicaid/manuals/directory.php> or the [Utah Medicaid code Look-Up tool](#)



### Upright/Weight-Bearing, Dynamic Kinetic MRI, continued

#### Summary of Medical Information

Conclusions about the clinical utility of upright, dynamic MRI are limited by several weaknesses in the medical literature. First, 6 of the 14 studies identified for this report are descriptive case series examining the feasibility of this modality of MRI. Results in many cases were presented only as qualitative observations about the utility of upright MRI. In the four studies by Jinkins et al., it is even difficult to determine whether the data and conclusions are all from the same set of observations. All these authors concluded that upright MRI adds diagnostic information to that provided by conventional supine MRI in patients with spinal pain. However, without comparative data, the relative value of upright MRI images cannot be ascertained from these studies.

Seven studies compared upright with supine MRI images. None of these studies utilized evaluators who were blinded to patients' diagnoses or image source. Five of these obtained MRI scans of patients in standing, sitting, and sitting flexion and extension positions, and compared these images to supine images from the same open scanner. Because the magnetic field generated by open units, particularly the one most commonly used in these studies, is much weaker than that used by conventional MRI, one may expect differences between the two systems in the quality of the images they produce. Thus, while each of these studies concluded that non-supine MRI scans revealed spinal abnormalities that were not detected by supine scans, whether the lower resolution images result in missed abnormalities, cannot be determined from these studies.

Two studies compared upright MRI images with supine images derived from conventional MRI scanners. In Zamani et al., 30 patients were imaged in sitting positions while performing flexion and extension. The authors reported changes in disk bulge, central canal size, and foraminal size in the upright MRI that were not observed on the conventional images. Whether these observed differences would result in different therapeutic or diagnostic decisions cannot be determined, as these outcomes were not reported. The authors noted that, while diagnostically adequate, the resolution of the upright MRI images was inferior to those obtained from conventional MRI. Muhle et al. scanned 81 patients with degenerative disease of the cervical spine using a 1.5 Tesla strength scanner, which is not available commercially in the U.S. They compared these scans to images derived from conventional MRI, myelography, CT-myelography, and flexion/extension radiography. In 28% of patients, therapeutic management changed due to the additional information obtained by upright MRI. Therapeutic changes varied according to the severity of the cervical disease, however. Therapy changed in 87% of stage IV patients (13 of 15), 64% of stage III patients (7 of 11), 2% of stage II patients (1 of 42), and in no patients with stage I disease. However, the scanner used in this study was nearly three times stronger than the only commercially available upright scanner in the US made by FONAR, which scans at 0.6 Tesla. Whether this device would produce similar results in spinal patients is unknown.

None of the studies identified for this review calculated any statistics to evaluate the diagnostic accuracy of the upright MRI. Most studies simply provided percentages and raw numbers. A few studies made only qualitative statements about the benefits of upright MRI but provided no numbers to support those observations. Without these quantitative data, it is difficult to make strong conclusions about the relative accuracy of upright MRI or whether differences between upright and conventional MRI in terms of abnormality visualization are a result of random variability. In short, while one study (Muhle et al.) suggests that upright MRI may improve detection of spinal abnormalities, this evidence is insufficient to conclude that the images from upright MRI are more accurate than those from conventional MRI or that they would impact diagnostic and therapy decisions. Additional studies are needed to replicate Muhle et al.'s findings using scanners that would be used clinically in the U.S. and that compare images to conventional MRI scans.

#### Billing/Coding Information

##### CPT CODES

**76498** Unlisted magnetic resonance procedure (eg. diagnostic, interventional)

##### HCPCS CODES

No specific codes identified

### Upright/Weight-Bearing, Dynamic Kinetic MRI, continued

#### Key References

1. Engstrom JW. "Back and Neck Pain." *Harrison's Principles of Internal Medicine*. Eds. Kasper DL, Braunwald E, Fauci AS, et al. 16 ed: The McGraw-Hill Companies, 2006.
2. FONAR. Upright MRI. 2006. FONAR. Available: <http://fonar.com/standup.htm>. Date Accessed: May 2, 2006.
3. Food and Drug Administration. 510K Summary: Indomitable Magnetic Resonance Imaging Scanner, 2000.
4. Jinkins JR, Dworkin JS, Green CA, et al. "Upright, weight-bearing, dynamic-kinetic MRI of the spine pMRI/kMRI." *Rivista di Neuroradiologia*, 15 (2002): 333-356.
5. Jinkins JR, Dworkin JS, Green CA, et al. "Upright, weight-bearing, dynamic-kinetic magnetic resonance imaging of the spine - review of the first clinical results." *J HK Coll Radiol*, 6.9 (2003): 55-74.
6. Jinkins JR, Dworkin J. "Proceedings of the State-of-the-Art Symposium on Diagnostic and Interventional Radiology of the Spine, Antwerp, September 7, 2002 (Part two). Upright, weight-bearing, dynamic-kinetic MRI of the spine: pMRI/kMRI." *Jbr-Btr* 86.5 (2003): 286-93.
7. Jinkins JR, Dworkin JS, Damadian RV. "Upright, weight-bearing, dynamic-kinetic MRI of the spine: initial results." *Eur Radiol*, 15.9 (2005): 1815-25.
8. Medline Plus. MRI. 11/3/2004 2004. Available: <http://www.nlm.nih.gov/medlineplus/ency/article/003335.htm>. Date Accessed: May 2, 2006.
9. Muhle C, Metzner J, Weinert D, et al. "Kinematic MR imaging in surgical management of cervical disc disease, spondylosis and spondylotic myelopathy." *Acta Radiol*, 40.2 (1999): 146-53.
10. Muthukumar T, Smith FW, Wardlaw D, Pope M. The potential value of MR imaging in the seated position: a study of 116 patients suffering from low back pain and sciatica. Presentation at the European Society of Skeletal Radiology Annual Meeting. Augsburg, Germany; 2004.
11. RadiologyInfo. Magnetic Resonance Imaging (MRI) - Spine. 2005. Radiological Society of North America, Inc. Date Accessed: May 1, 2006.
12. Smith FW, Hirasawa Y, Bashir W, Pope M. Postural variation in dural sac cross sectional area measured in normal individuals supine, standing, and sitting, using pMRI. Presentation at the Radiological Society of North America Annual Meeting. Chicago, IL; 2003.
13. Smith FW. Positional, upright MRI imaging of the lumbar spine for the investigation of post operative pain following spinal surgery demonstrates abnormalities not fully appreciated on conventional supine MRI. Presentation at the European Society of Skeletal Radiology Annual Meeting. Oxford, England; 2005.
14. Smith FW, Siddiqui M. Positional, upright MRI imaging of the lumbar spine modifies the management of low back pain and sciatica. Presentation at the European Society of Skeletal Radiology Annual Meeting. Oxford, England; 2005.
15. Smith FW. Seated MRI increases insight into degenerative disc disease: a study of 320 patients. Presentation at the American Society of Spine Radiology Annual Symposium. San Juan, Puerto Rico; 2005.
16. Vitaz TW, Shields CB, Raque GH, et al. "Dynamic weight-bearing cervical magnetic resonance imaging: technical review and preliminary results." *South Med J*, 97.5 (2004): 456-61.
17. Weishaupt D, Schmid MR, Zanetti M, et al. "Positional MR imaging of the lumbar spine: does it demonstrate nerve root compromise not visible at conventional MR imaging?" *Radiology*, 215.1 (2000): 247-53.
18. Zamani AA, Moriarty T, Hsu L, et al. "Functional MRI of the lumbar spine in erect position in a superconducting open-configuration MR system: preliminary results." *J Magn Reson Imaging*, 8.6 (1998): 1329-33.

#### Disclaimer

This document is for informational purposes only and should not be relied on in the diagnosis and care of individual patients. Medical and Coding/Reimbursement policies do not constitute medical advice, plan preauthorization, certification, an explanation of benefits, or a contract. Members should consult with appropriate healthcare providers to obtain needed medical advice, care, and treatment. Benefits and eligibility are determined before medical guidelines and payment guidelines are applied. Benefits are determined by the member's individual benefit plan that is in effect at the time services are rendered.

The codes for treatments and procedures applicable to this policy are included for informational purposes. Inclusion or exclusion of a procedure, diagnosis or device code(s) does not constitute or imply member coverage or provider reimbursement policy. Please refer to the member's contract benefits in effect at the time of service to determine coverage or non-coverage of these services as it applies to an individual member.

Select Health® makes no representations and accepts no liability with respect to the content of any external information cited or relied upon in this policy. Select Health updates its Coverage Policies regularly, and reserves the right to amend these policies without notice to healthcare providers or Select Health members.

Members may contact Customer Service at the phone number listed on their member identification card to discuss their benefits more specifically. Providers with questions about this Coverage Policy may call Select Health Provider Relations at (801) 442-3692.

No part of this publication may be reproduced, stored in a retrieval system or transmitted, in any form or by any means, electronic, mechanical, photocopying, or otherwise, without permission from Select Health.

"Intermountain Healthcare" and its accompanying logo, the marks of "Select Health" and its accompanying marks are protected and registered trademarks of the provider of this Service and/or Intermountain Health Care, Inc., IHC Health Services, Inc., and Select Health, Inc. Also, the content of this Service is proprietary and is protected by copyright. You may access the copyrighted content of this Service only for purposes set forth in these Conditions of Use.

© CPT Only – American Medical Association